



โรงพยาบาลพุทธชินราช
989/17, แขวงนวลจันทร์ เขตบึงกุ่ม
กรุงเทพมหานคร 10230

HN : 00-TEST

Patient Name : นายศูนย์ ส่องกล้อง

Location :

Operation Date : 25-06-2568

Treatment Coverage : อื่น ๆ

AN :

Gender : Male

Age : 52 ปี

หน่วยส่องกล้องทางเดินอาหาร

Digestive Endoscopy Department

Digestive Endoscopy Report (Colonoscopy)

ENDOSCOPIST

CONSULTANT

ENDOSCOPY NURSE

ASSISTANTS

อ.ณรงค์ศักดิ์ รุ่งสกุลกิจ

PATIENT IN: 09:55:46

OPERATION TIME : 09:55:46 - 10:45:00 (49 Minutes)

WITHDRAWAL TIME : 10:15:00 - 10:45:00 (30 Minutes)

PLACE : Scope 2

ENDOSCOPE USED : CF-HQ1100DL-GI30 SN 2000558 [CF-HQ1100DL]

BRIEF HISTORY :

INDICATION : Abdominal pain
Fit Positive

ANESTHESIA : IV sedation

MEDICATION : N/A

BOWEL PREPARATION : Good

TECHNIQUE : None

FINDINGS:

Terminal ileum:	Normal
Cecum:	Normal
Appendiceal Orifice:	Normal
Ascending Colon:	Normal
Hepatic flexure:	Normal
Transverse Colon:	Normal
Splenic flexure:	Normal
Descending Colon:	Normal
Sigmoid Colon:	Normal
Rectum:	Normal
Anal canal:	Normal

POST-DIAGNOSTIC

K573 Diverticulitis/Diverticulosis/Diverticulum

K635 Colonic polyp

PROCEDURE

COMPLICATION : None Complication

ESTIMATED BLOOD LOSS : N/A

BLOOD TRANSFUSION : N/A

PLAN : N/A



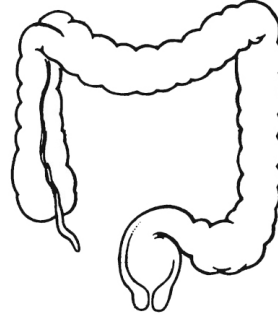

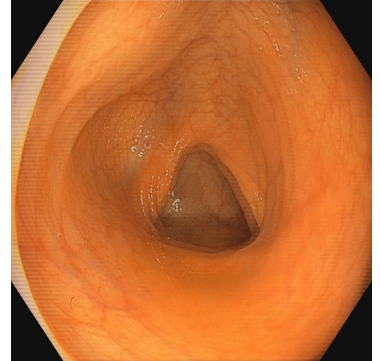

[1]



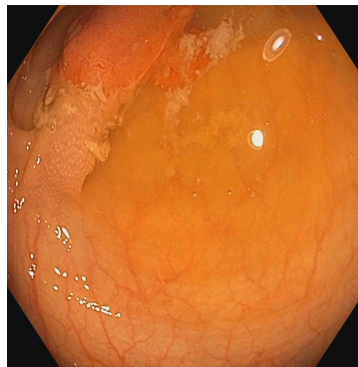

[2]



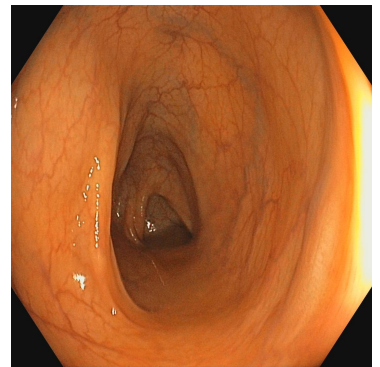

[3]Transverse Colon



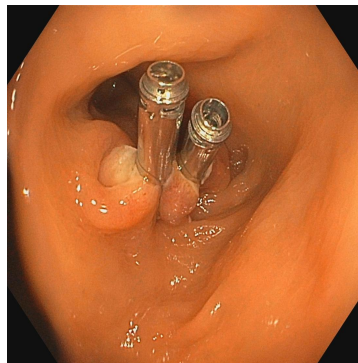

[4]



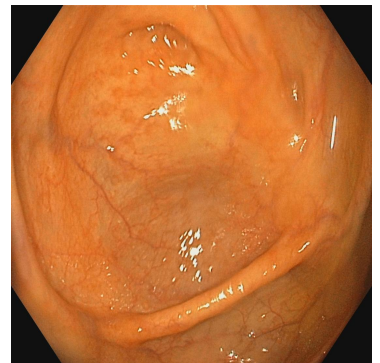

[5]



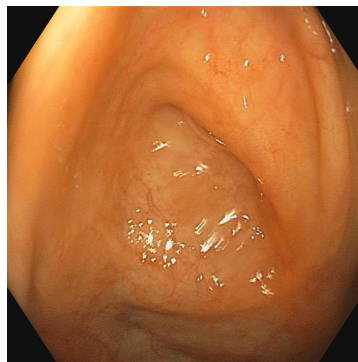

[6]Cecum



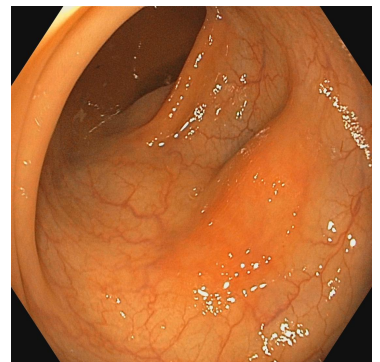

[7]Sigmoid Colon

Signature _____ อ.ณรงค์ศักดิ์ รุ่งสกุลกิจ

Reported by EndoINDEX



โรงพยาบาลพุทธชินราช
989/17, แขวงนวลจันทร์ เขตบึงกุ่ม
กรุงเทพมหานคร 10230

HN : 00-TEST

Patient Name : นายศุภณัฐ ส่องกล้อง

Location :

Operation Date : 25-06-2568

Treatment Coverage : อื่น ๆ

AN :

Gender : Male

Age : 52 ปี

หน่วยส่องกล้องทางเดินอาหาร
Digestive Endoscopy Department
Digestive Endoscopy Report (Colonoscopy)



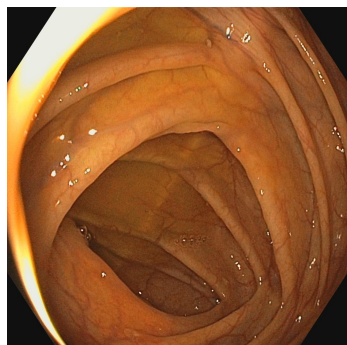

[8] Descending Colon



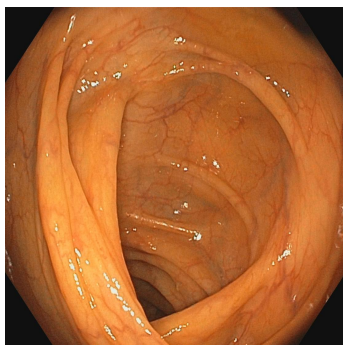

[9] Descending Colon



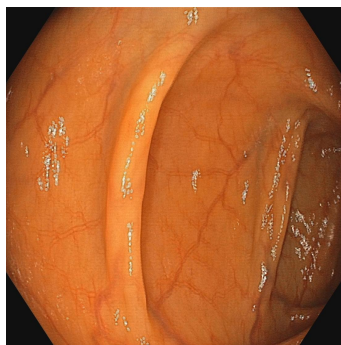

[10] Ascending Colon



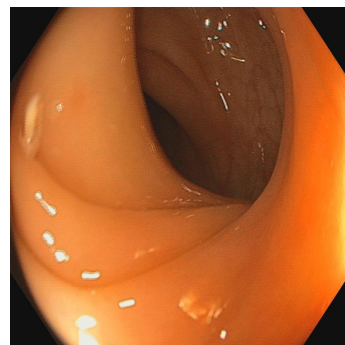

[11]



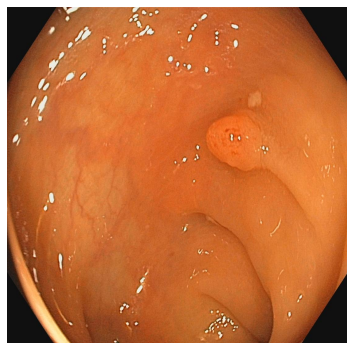

[12] polyp



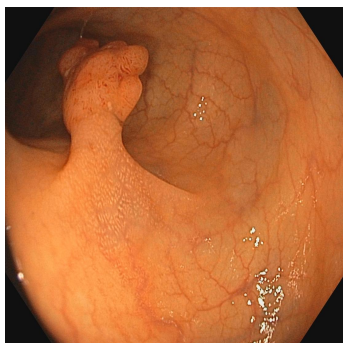

[13] polyp



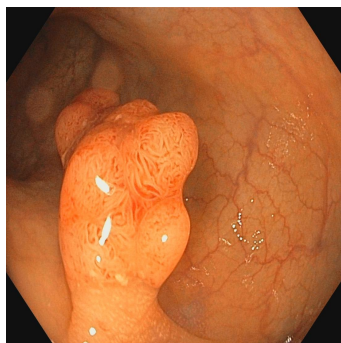

[14]



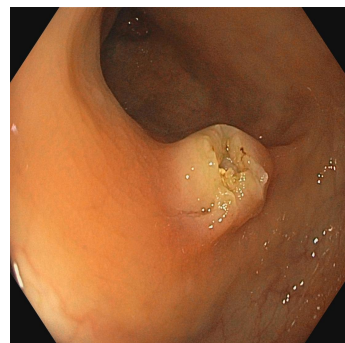

[15]



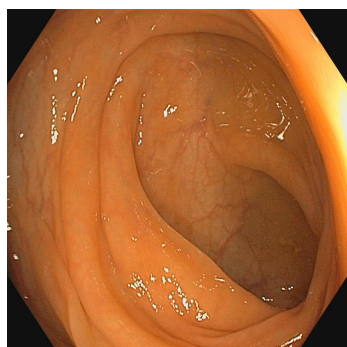

[16]



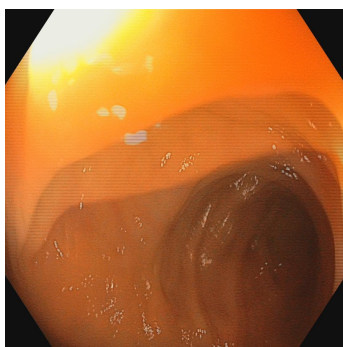

[17]



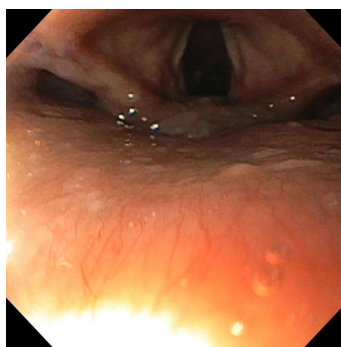

[18]



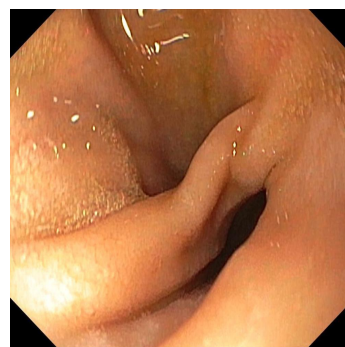

[19]



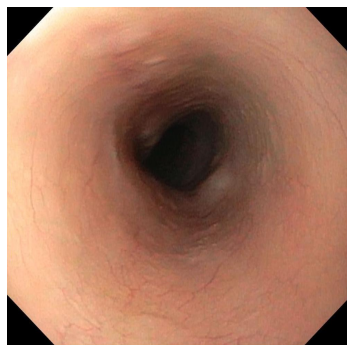

[20]

Signature _____ อ.ณรงค์ศักดิ์ รุ่งสกุลกิจ

Reported by EndoINDEX