



โรงพยาบาลสูงเนิน

280 ถนน มิตรสัมพันธ์ ตำบล สูงเนิน
อำเภอสูงเนิน นครราชสีมา 30170

HN : 000000726

Name : นางพ้องศรี อนุมาตย์

Age : 01-01-1961 (64 ปี)

Operation Date : 02-04-2568 09:31:45

Treatment Coverage :

AN :

Gender: Female

Location :

โครงการคัดกรองมะเร็งลำไส้

(Colonoscopy Screening)

Screening Report (Colonoscopy)

ENDOSCOPIST

นพ.กฤษฎาญ์ วีระเสถียร

ASSISTANTS

N/A

ATTENDENT

PATIENT IN: 09:31:45

OPERATION TIME : 09:31:45 - 09:47:58 (16 Minutes)

WITHDRAWAL TIME : - 09:47:58 (587 Minutes)

INSERTION TIME : 09:31:45 - 00000000 (571 Minutes)

PLACE :

ENDOSCOPE USED :

BRIEF HISTORY : FOT +

INDICATION : CRC screening

ANESTHESIA : IV sedation

MEDICATION : N/A

PRE-DIAGNOSTIC :

BOWEL PREPARATION : Excellent

TECHNIQUE : None

FINDINGS:

Anal canal:

Normal

Rectum:

Normal

Sigmoid Colon:

sessile polyp 2 mm NICE 1

Descending Colon:

diverticulosis

Splenic flexure:

diverticulosis

Transverse Colon:

diverticulosis

Hepatic flexure:

diverticulosis

Ascending Colon:

diverticulosis

Appendiceal Orifice:

Normal

Cecum:

Normal

Terminal ileum:

Normal

POST-DIAGNOSTIC

K635 Colonic polyp

K573 Diverticulitis/Diverticulosis/Diverticulum

PROCEDURE

4542 Polypectomy

4523 Colonoscopy

COMPLICATION : None Complication

ESTIMATED BLOOD LOSS : N/A

BLOOD TRANSFUSION : N/A

PLAN : N/A



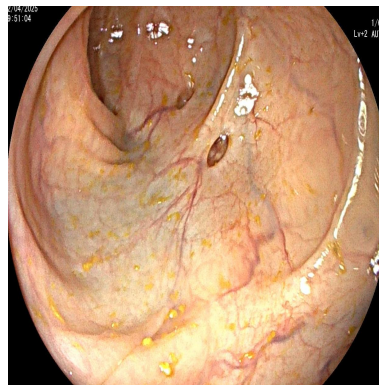

[1]



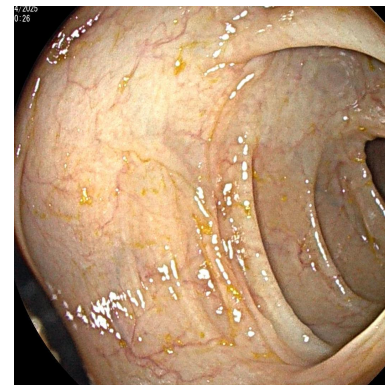

[2]



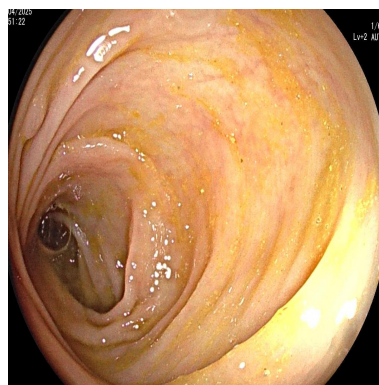

[3]



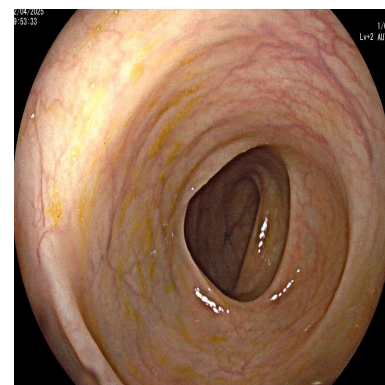

[4]



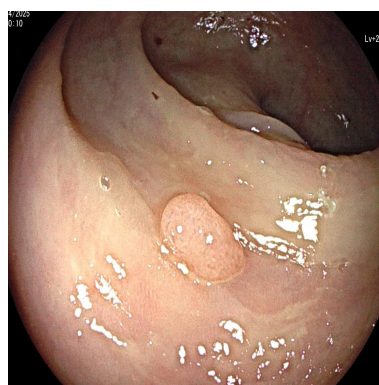

[5]



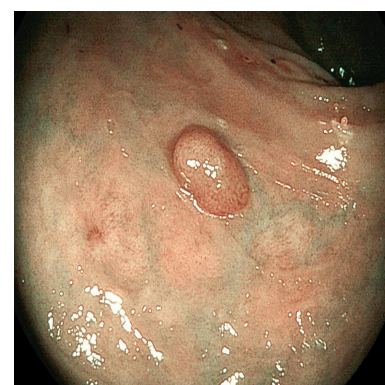

[6]



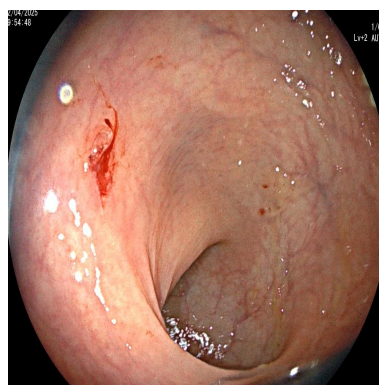

[7]



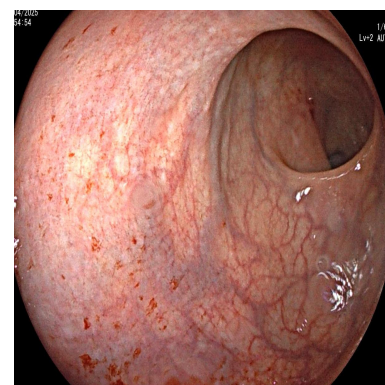

[8]

Signature _____ นพ.กฤษฎาญ์ วีระเสถียร

Reported by EndoCAPTURE