



โรงพยาบาลสูงเนิน

280 ถนน มิตรสัมพันธ์ ตำบล สูงเนิน
อำเภอสูงเนิน นครราชสีมา 30170

HN : 000009693

Name : น.ส.รัตนติยา เจริญศิริ

Age : 01-01-1976 (49 ปี)

Operation Date : 02-04-2568 13:12:43

Treatment Coverage :

AN :

Gender: Female

Location :

โครงการคัดกรองมะเร็งลำไส้

(Colonoscopy Screening)

Screening Report (Colonoscopy)

ENDOSCOPIST

นพ.กฤษฎาญ์ วีระเสถียร

ASSISTANTS

N/A

ATTENDENT

PATIENT IN: 13:12:43

OPERATION TIME : 13:12:43 - 13:26:49 (14 Minutes)

WITHDRAWAL TIME : - 13:26:49 (806 Minutes)

INSERTION TIME : 13:12:43 - 00000000 (792 Minutes)

PLACE :

ENDOSCOPE USED :

BRIEF HISTORY : FOT +

INDICATION : Fit Positive

ANESTHESIA : IV sedation

MEDICATION : N/A

PRE-DIAGNOSTIC :

BOWEL PREPARATION : Excellent

TECHNIQUE : None

FINDINGS:

Anal canal: Normal
Rectum: Normal
Sigmoid Colon: pedunculate polyp 3 mm
NICE 2A
Descending Colon: Normal
Splenic flexure: Normal
Transverse Colon: Normal
Hepatic flexure: Normal
Ascending Colon: Normal
Appendiceal Orifice: Normal
Cecum: Normal
Terminal ileum: Normal

POST-DIAGNOSTIC

K635 Colonic polyp

PROCEDURE

4523 Colonoscopy

4542 Polypectomy

COMPLICATION : None Complication

ESTIMATED BLOOD LOSS : N/A

BLOOD TRANSFUSION : N/A

PLAN : N/A



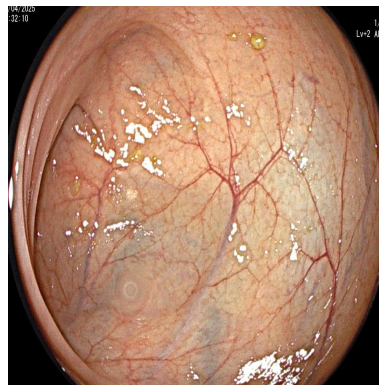

[1]



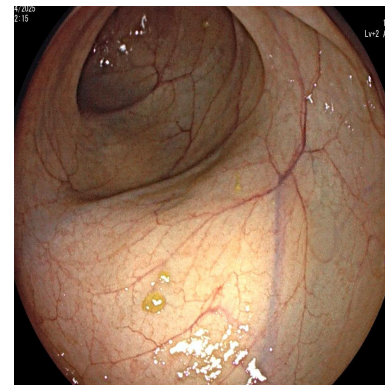

[2]



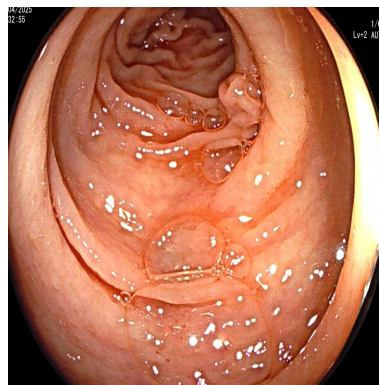

[3]



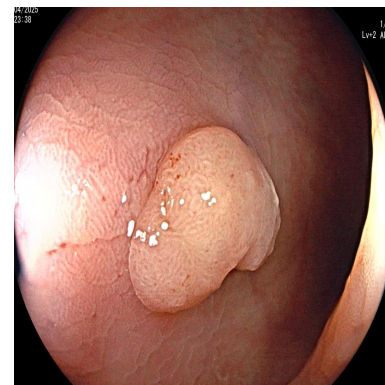

[4]



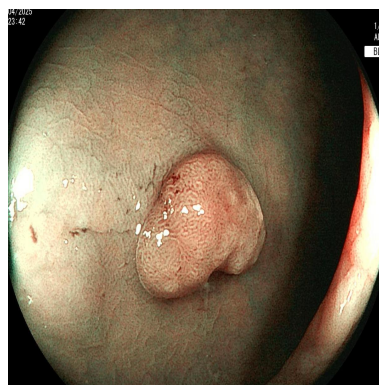

[5]



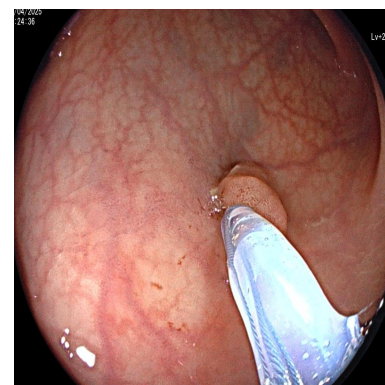

[6]



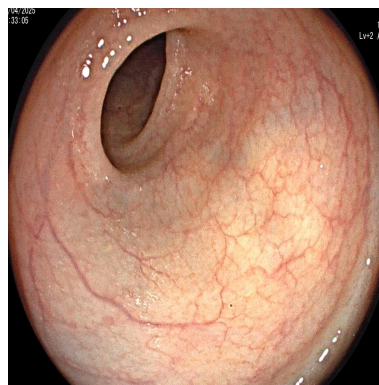

[7]



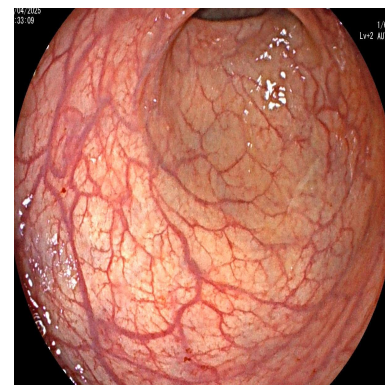

[8]

Signature

นพ.กฤษฎาญ์ วีระเสถียร

Reported by EndoCAPTURE