



Medica Healthcare

989/17, แขวงจวาลจันทร์ เขตบึงกุ่ม กรุงเทพมหานคร 10230

HN : 0003

Name : นางเทส3 ระบบ

Gender : หญิง

Age : 50 ปี

Operation Date : 28-05-2568 (14:25:03)

โครงการคัดกรองมะเร็งลำไส้ (Colonoscopy Screening)

Screening Report (Colonoscopy)

ENDOSCOPIST

ทดสอบ ระบบอีกครั้ง

ASSISTANTS

ยยยยยยยย

ATTENDENT

พญ.อิชฎาพร พานเทียน

PATIENT IN: 14:25:03

OPERATION TIME : 14:25:03 - 14:25:43 (0 Minutes)

WITHDRAWAL TIME :

INSERTION TIME :

PLACE :

ENDOSCOPE USED :

BRIEF HISTORY :

INDICATION :

ANESTHESIA : None Anesthesia

MEDICATION : N/A

PRE-DIAGNOSTIC : None Pre-Diagnosis

BOWEL PREPARATION : Good

TECHNIQUE : CO2 Sufflation
2nd forward view right sided colon

FINDINGS:

Anal canal:	Normal
Rectum:	Normal
Sigmoid Colon:	Normal
Descending Colon:	Normal
Splenic flexure:	Normal
Transverse Colon:	Normal
Hepatic flexure:	Normal
Ascending Colon:	Normal
Appendiceal Orifice:	Normal
Cecum:	tttttttttttt
Terminal ileum:	Normal

POST-DIAGNOSTIC

Normal Colonoscopy

PROCEDURE

None Other Procedure

COMPLICATION : No Immediate Complication

ESTIMATED BLOOD LOSS : N/A

BLOOD TRANSFUSION : N/A

PLAN : N/A



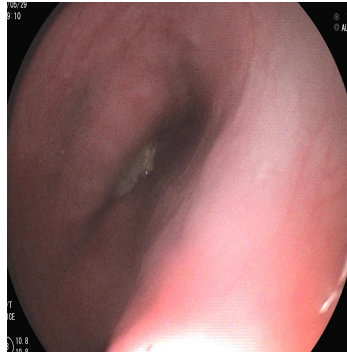

[1]Anal canal
rrrrrrrrrr



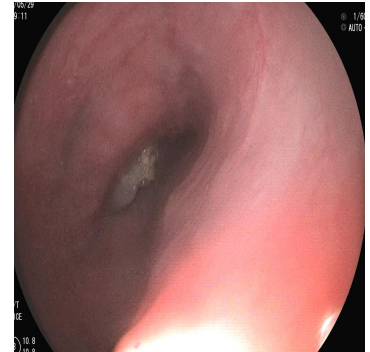

[2]Ascending Colon
rrrrrrrrrrrr



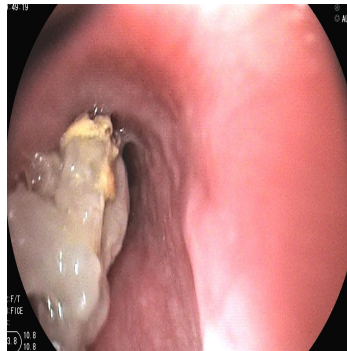

[3]Rectum
rrrrrrrrrr



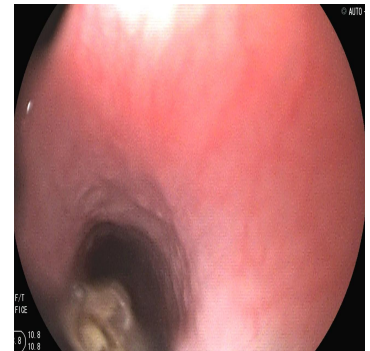

[4]Sigmoid Colon
rrrrrrrrrr



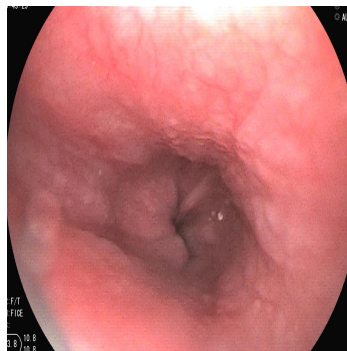

[5]Descending Colon
rrrrrrrrrr



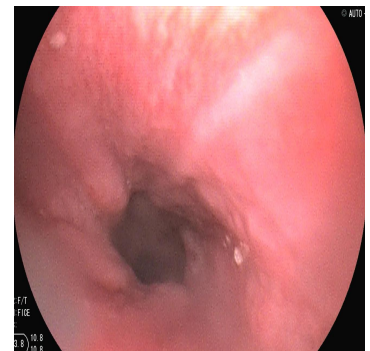

[6]Splenic flexure
rrrrrrrrrr



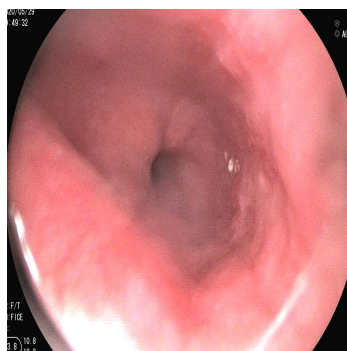

[7]Transverse Colon
rrrrrrrrrr



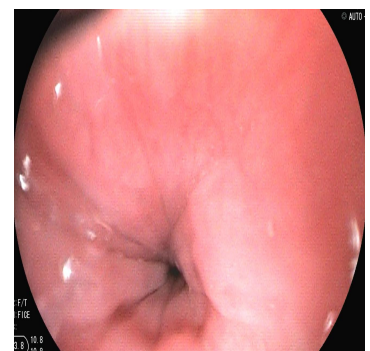

[8]Hepatic flexure
rrrrrrrrrr

Signature

ทดสอบ ระบบอีกครั้ง

Reported by EndoCAPTURE



Medica Healthcare

989/17, แขวงนวลจันทร์ เขตบึงกุ่ม กรุงเทพมหานคร 10230

HN : 0003

Name : นางเทส3 ระบบ

Gender : หญิง

Age : 50 ปี

Operation Date : 28-05-2568 (14:25:03)

โครงการคัดกรองมะเร็งลำไส้ (Colonoscopy Screening)

Screening Report (Colonoscopy)



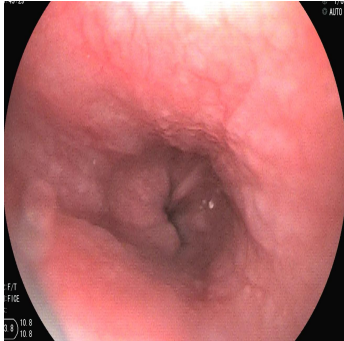

[9] Cecum
rrrrrrrr



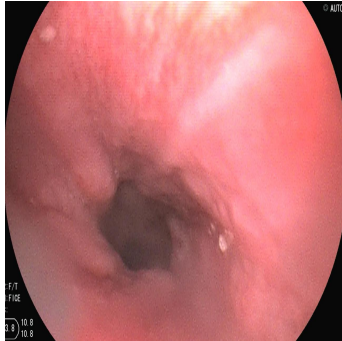

[10] Terminal ileum
rrrrrrrrrrrr



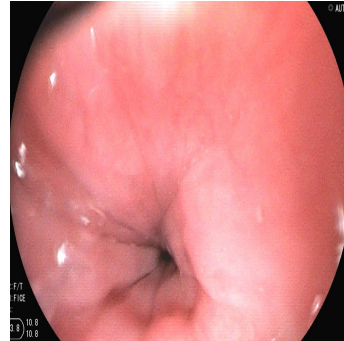

[11]



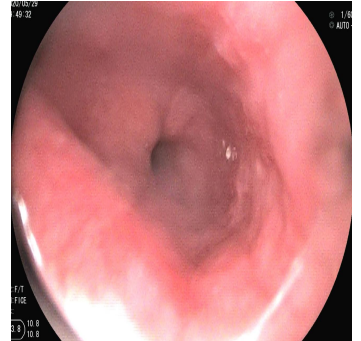

[12]

Signature

ทดสอบ ระบบอีกครั้ง

Reported by EndoCAPTURE