



Medica Healthcare

989/17, แขวงจวฬจันทร เขตบงกุ่ม กรุงเทพมหานคร 10230

HN : 0003

Name : นางเทส3 ระบบ

Gender : หญิง

Age : 50 ปี

Operation Date : 28-05-2568 (14:25:03)

โครงการคัดกรองมะเร็งลำไส้ (Colonoscopy Screening)  
Screening Report (Colonoscopy)

ENDOSCOPIST

นดสอบ ระบบอภคคัง

ASSISTANTS

ยยยยยยยย

ATTENDENT

พญ.อภภาพร พานเทียน

PATIENT IN: 14:25:03

OPERATION TIME : 14:25:03 - 14:25:43 ( 0 Minutes )

WITHDRAWAL TIME :

INSERTION TIME :

PLACE :

ENDOSCOPE USED :

BRIEF HISTORY :

INDICATION :

ANESTHESIA : None Anesthesia

MEDICATION : N/A

PRE-DIAGNOSTIC : None Pre-Diagnosis

BOWEL PREPARATION : Good

TECHNIQUE : CO2 Sufflation  
2nd forward view right sided colon

FINDINGS:

|                      |              |
|----------------------|--------------|
| Anal canal:          | Normal       |
| Rectum:              | Normal       |
| Sigmoid Colon:       | Normal       |
| Descending Colon:    | Normal       |
| Splenic flexure:     | Normal       |
| Transverse Colon:    | Normal       |
| Hepatic flexure:     | Normal       |
| Ascending Colon:     | Normal       |
| Appendiceal Orifice: | Normal       |
| Cecum:               | tttttttttttt |
| Terminal ileum:      | Normal       |

POST-DIAGNOSTIC

Normal Colonoscopy

PROCEDURE

None Other Procedure

COMPLICATION : No Immediate Complication

ESTIMATED BLOOD LOSS : N/A

BLOOD TRANSFUSION : N/A

PLAN : N/A



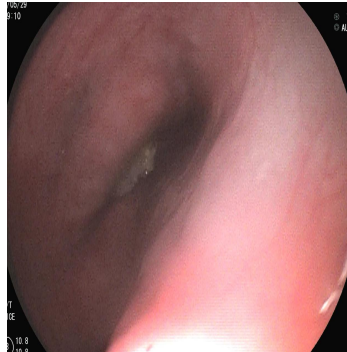

[1]Anal canal  
rrrrrrrrrr



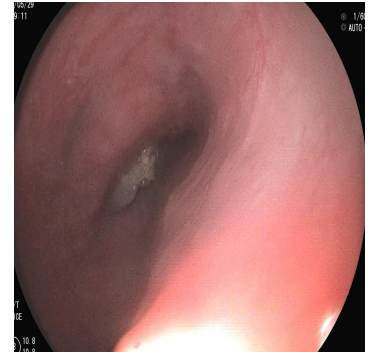

[2]Ascending Colon  
rrrrrrrrrrrr



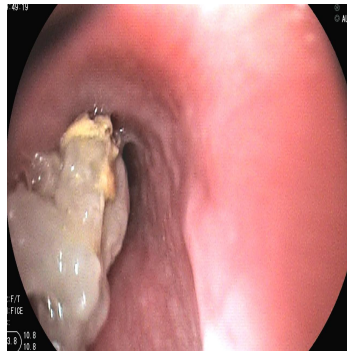

[3]Rectum  
rrrrrrrrrr



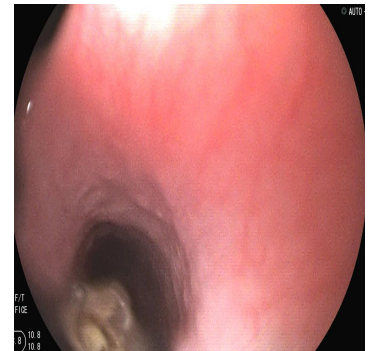

[4]Sigmoid Colon  
rrrrrrrrrr



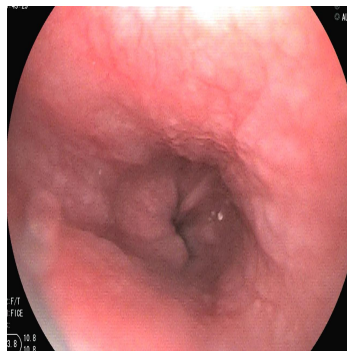

[5]Descending Colon  
rrrrrrrrrr



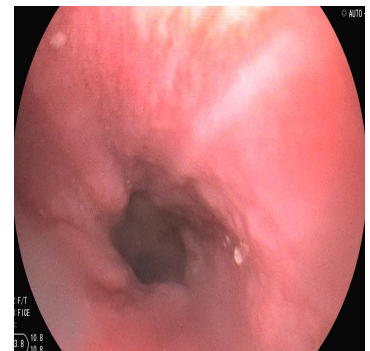

[6]Splenic flexure  
rrrrrrrrrr



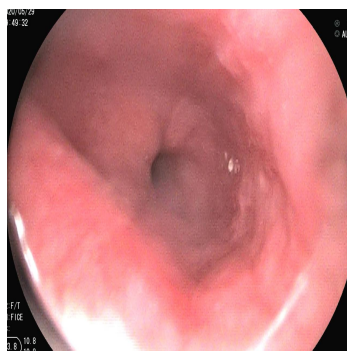

[7]Transverse Colon  
rrrrrrrrrr



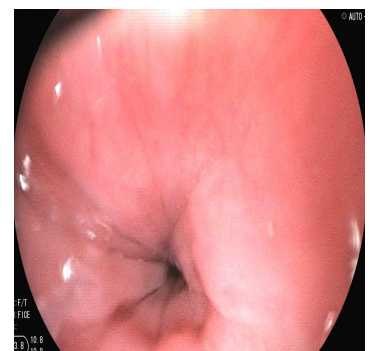

[8]Hepatic flexure  
rrrrrrrrrr

Signature

นดสอบ ระบบอภคคัง

Reported by EndoCAPTURE



Medica Healthcare

989/17, แขวงนวลจันทร์ เขตบึงกุ่ม กรุงเทพมหานคร 10230

HN : 0003

Name : นางเทส3 ระบบ

Gender : หญิง

Age : 50 ปี

Operation Date : 28-05-2568 (14:25:03)

## โครงการคัดกรองมะเร็งลำไส้ (Colonoscopy Screening)

### Screening Report (Colonoscopy)



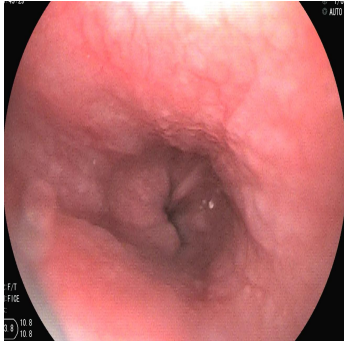

[9] Cecum  
rrrrrrrr



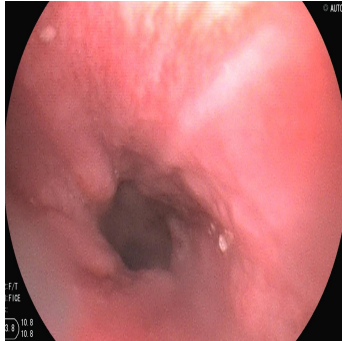

[10] Terminal ileum  
rrrrrrrrrrrr



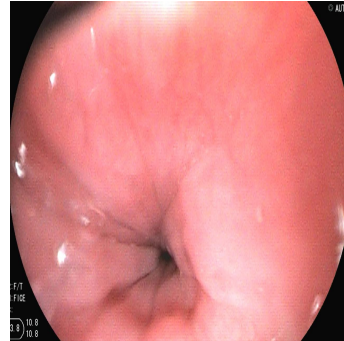

[11]



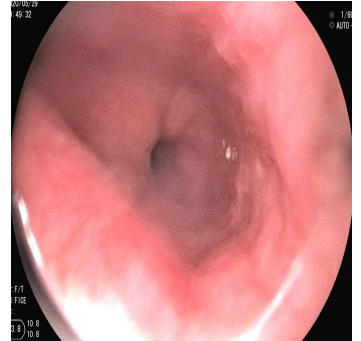

[12]

Signature

ทดสอบ ระบบอีกครั้ง

Reported by EndoCAPTURE