



Medica Healthcare

989/17, แขวงนวลจันทร์ เขตบึงกุ่ม
กรุงเทพมหานคร 10230

HN : **TEST20250402**

Name : นายtest test
Age : 01-01-1991 (34 ปี)

Operation Date : 02-04-2568 17:19:16

Treatment Coverage :

AN :

Gender: Male

Location :

โครงการคัดกรองมะเร็งลำไส้
(Colonoscopy Screening)

Screening Report (**Colonoscopy**)

ENDOSCOPIST

แพทย์นัดหมาย

ASSISTANTS

N/A

ATTENDENT

PATIENT IN: 17:19:16

OPERATION TIME : 17:19:16 - 17:21:05 (1 Minutes)

WITHDRAWAL TIME :

INSERTION TIME :

PLACE :

ENDOSCOPE USED : medica SN 00000 [medica]

BRIEF HISTORY :

INDICATION :

ANESTHESIA : N/A

MEDICATION : N/A

BOWEL PREPARATION : None

TECHNIQUE : None

FINDINGS:

Anal canal:

Rectum:

Sigmoid Colon:

Descending Colon:

Splenic flexure:

Transverse Colon:

Hepatic flexure:

Ascending Colon:

Appendiceal Orifice:

Cecum:

Terminal ileum:

Normal

Normal

Normal

Normal

Normal

Normal

Normal

Normal

Normal

Normal

Normal

**POST-DIAGNOSTIC
PROCEDURE**

COMPLICATION : None Complication

ESTIMATED BLOOD LOSS : N/A

BLOOD TRANSFUSION : N/A

PLAN : N/A



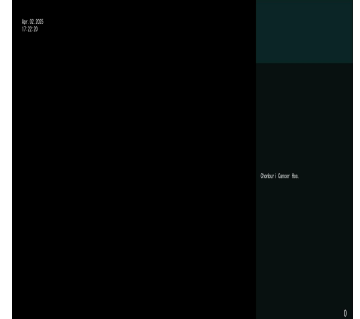

[1]



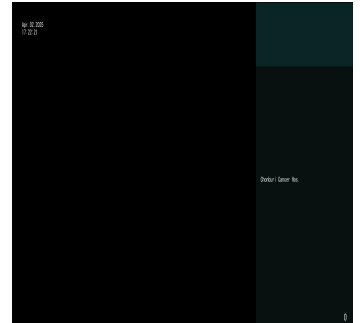

[2]



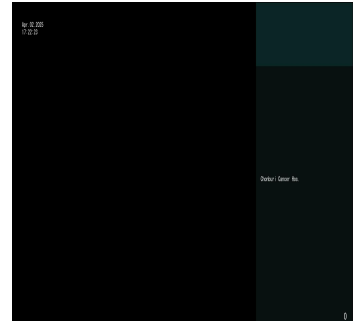

[3]



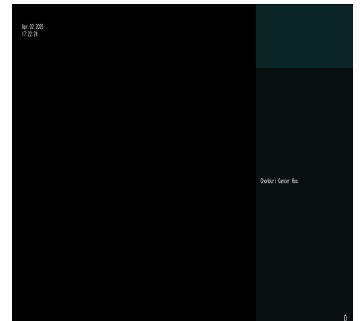

[4]

Signature _____ แพทย์นัดหมาย

Reported by EndoCAPTURE



Medica Healthcare

989/17, แขวงนวลจันทร์ เขตบึงกุ่ม
กรุงเทพมหานคร 10230

HN : TEST20250402

Name : นายtest test

Age : 01-01-1991 (34 ปี)

Operation Date : 02-04-2568 17:19:16

Treatment Coverage :

AN :

Gender: Male

Location :

โครงการคัดกรองมะเร็งลำไส้
(Colonoscopy Screening)

Screening Report (Colonoscopy)



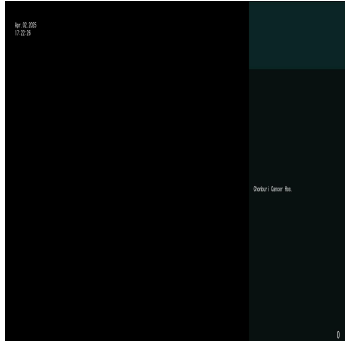

[5]



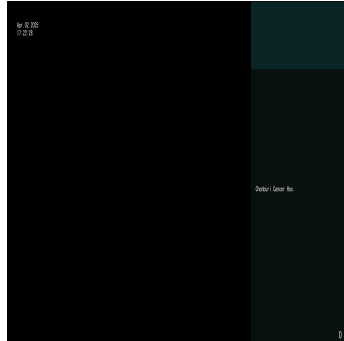

[6]



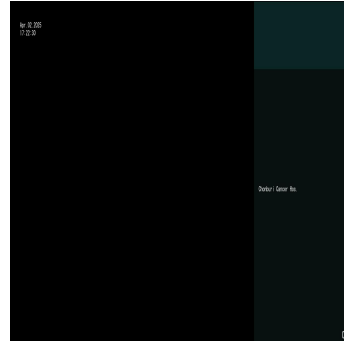

[7]



[8]



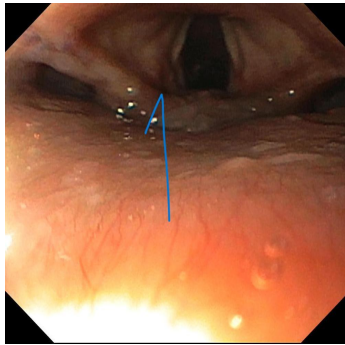

[9]



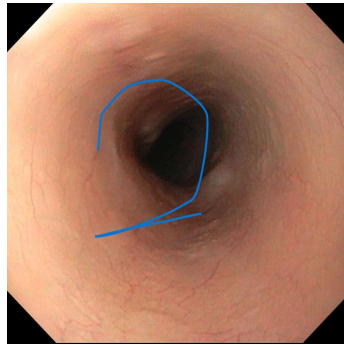

[10]



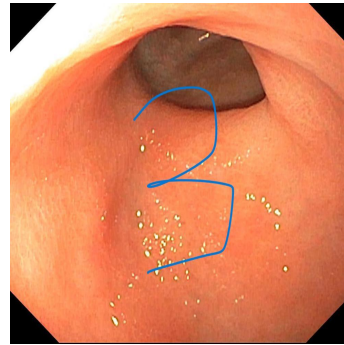

[11]



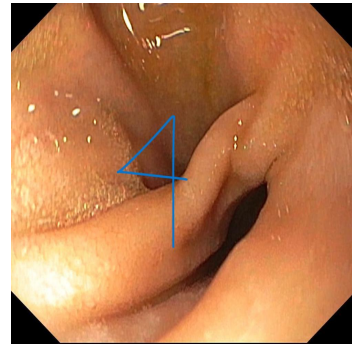

[12]

Signature_____ แพทย์นัดหมาย

Reported by EndoCAPTURE