



Medica Healthcare

989/17, แขวงนวลจันทร์ เขตบึงกุ่ม  
กรุงเทพมหานคร 10230

HN : TEST20250402

Name : นายtest test  
Gender: Male

Age : 34 ปี

โครงการคัดกรองมะเร็งลำไส้

(Colonoscopy Screening)

Screening Report (Colonoscopy)

Operation Date : 02-04-2568 17:19:16

ENDOSCOPIST

แพทย์นัดหมาย

ASSISTANTS

N/A

ATTENDENT

PATIENT IN: 17:19:16

OPERATION TIME : 17:19:16 - 17:21:05 ( 1 Minutes )

WITHDRAWAL TIME :

INSERTION TIME :

PLACE :

ENDOSCOPE USED : medica SN 00000 [medica]

BRIEF HISTORY :

INDICATION :

ANESTHESIA : N/A

MEDICATION : N/A

BOWEL PREPARATION : None

TECHNIQUE : None

FINDINGS:

|                      |        |
|----------------------|--------|
| Anal canal:          | Normal |
| Rectum:              | Normal |
| Sigmoid Colon:       | Normal |
| Descending Colon:    | Normal |
| Splenic flexure:     | Normal |
| Transverse Colon:    | Normal |
| Hepatic flexure:     | Normal |
| Ascending Colon:     | Normal |
| Appendiceal Orifice: | Normal |
| Cecum:               | Normal |
| Terminal ileum:      | Normal |

POST-DIAGNOSTIC  
PROCEDURE

COMPLICATION : None Complication

ESTIMATED BLOOD LOSS : N/A

BLOOD TRANSFUSION : N/A

PLAN : N/A



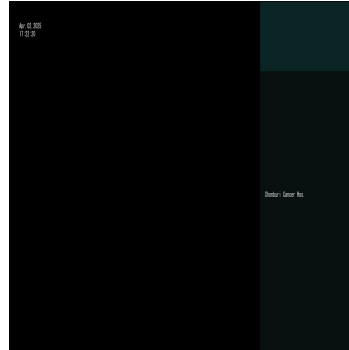

[1]



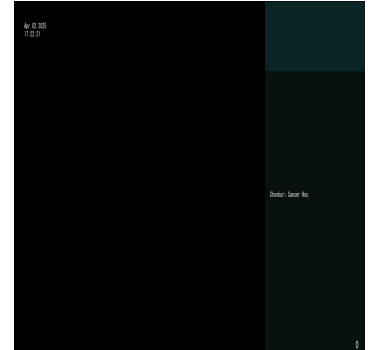

[2]



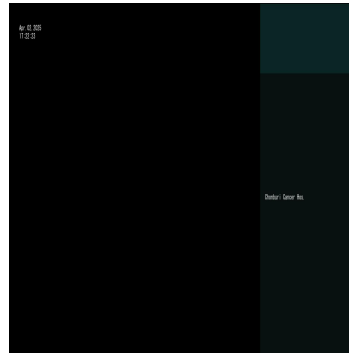

[3]



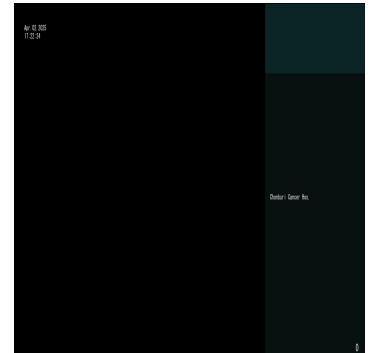

[4]



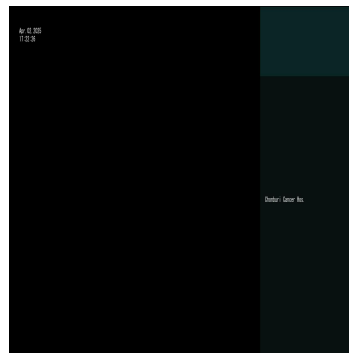

[5]



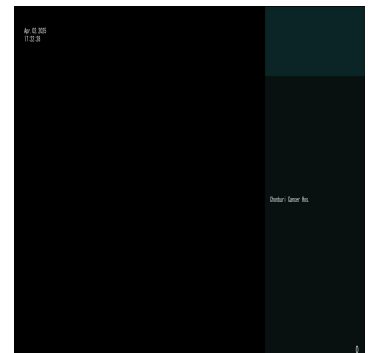

[6]



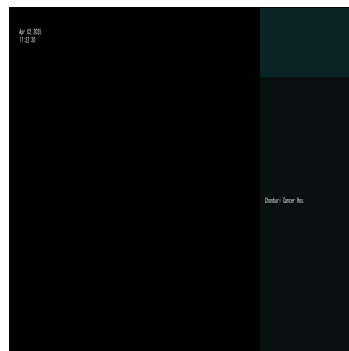

[7]



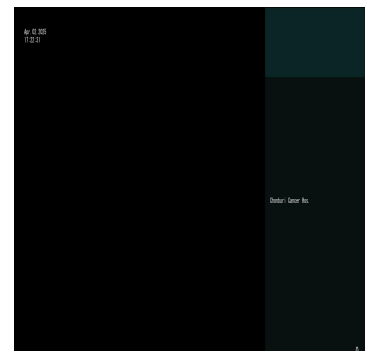

[8]

Signature \_\_\_\_\_ แพทย์นัดหมาย

Reported by EndoCAPTURE



Medica Healthcare

989/17, แขวงนวลจันทร์ เขตบึงกุ่ม  
กรุงเทพมหานคร 10230

HN : TEST20250402

Name : นายtest test

Gender: Male

Age : 34 ปี

โครงการคัดกรองมะเร็งลำไส้

(Colonoscopy Screening)

Screening Report (Colonoscopy)

Operation Date : 02-04-2568 17:19:16



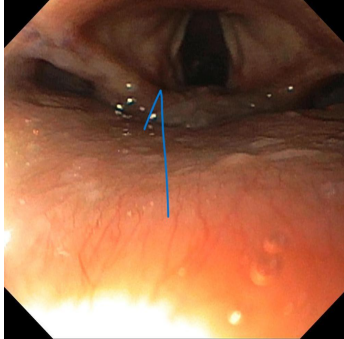

[9]



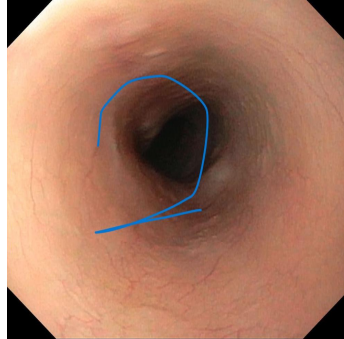

[10]



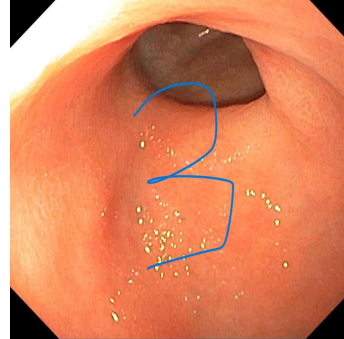

[11]



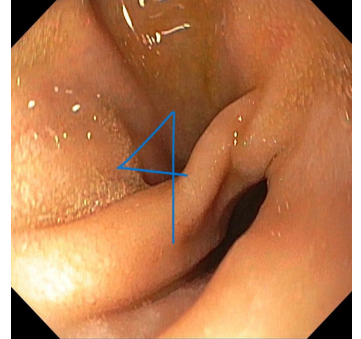

[12]

Signature\_\_\_\_\_ แพทย์นัดหมาย

Reported by EndoCAPTURE