



Medica Healthcare

989/17, แขวงนวลจันทร์ เขตบึงกุ่ม กรุงเทพมหานคร 10230

HN : TEST20250402

Name : นายtesttesttesttest
testtesttesttesttest

Gender: Male

Age : 34 ปี

Operation Date : 02-04-2568 17:19:16

โครงการคัดกรองมะเร็งลำไส้
(Colonoscopy Screening)
Screening Report (Colonoscopy)

ENDOSCOPIST

แพทย์นัดหมาย

ASSISTANTS

N/A

ATTENDENT

PATIENT IN: 17:19:16

OPERATION TIME : 17:19:16 - 17:21:05 (1 Minutes)

WITHDRAWAL TIME :

INSERTION TIME :

PLACE :

ENDOSCOPE USED : medica SN 00000 [medica]

BRIEF HISTORY :

INDICATION :

ANESTHESIA : N/A

MEDICATION : N/A

BOWEL PREPARATION : None

TECHNIQUE : None

FINDINGS:

Anal canal:	Normal
Rectum:	Normal
Sigmoid Colon:	Normal
Descending Colon:	Normal
Splenic flexure:	Normal
Transverse Colon:	Normal
Hepatic flexure:	Normal
Ascending Colon:	Normal
Appendiceal Orifice:	Normal
Cecum:	Normal
Terminal ileum:	Normal

POST-DIAGNOSTIC
PROCEDURE

COMPLICATION : None Complication

ESTIMATED BLOOD LOSS : N/A

BLOOD TRANSFUSION : N/A

PLAN : N/A



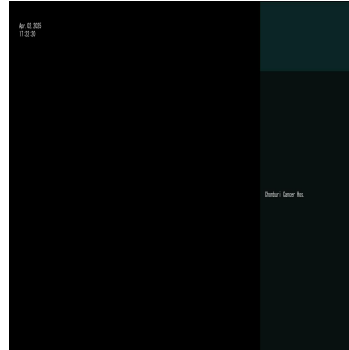

[1]



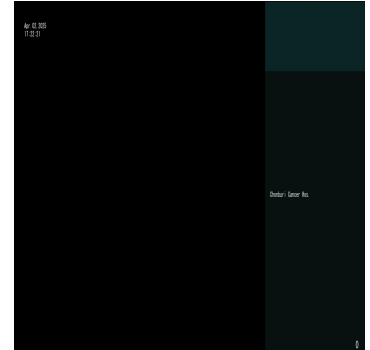

[2]



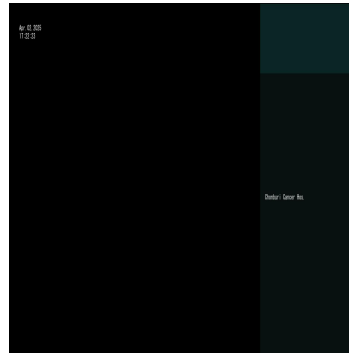

[3]



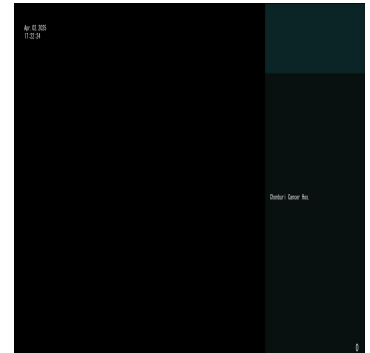

[4]



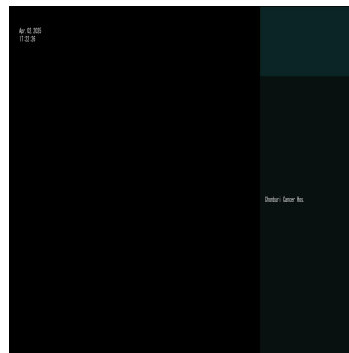

[5]



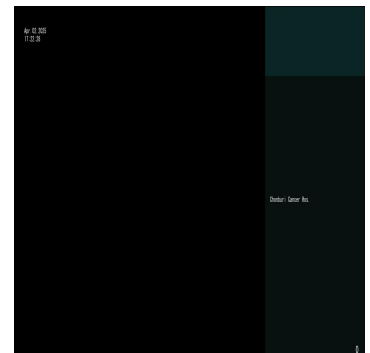

[6]



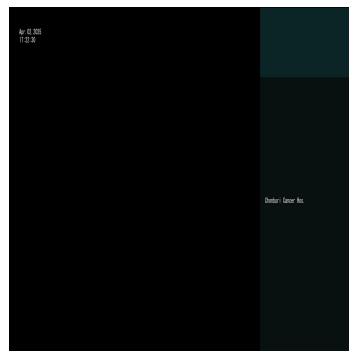

[7]



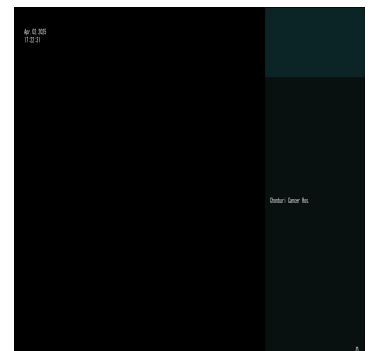

[8]

Signature _____ แพทย์นัดหมาย

Reported by EndoCAPTURE



Medica Healthcare

989/17, แขวงนวลจันทร์ เขตบึงกุ่ม กรุงเทพมหานคร 10230

HN : TEST20250402

Name : นายtesttesttesttest
testtesttesttesttest

Gender: Male

Age : 34 ปี

Operation Date : 02-04-2568 17:19:16

โครงการคัดกรองมะเร็งลำไส้
(Colonoscopy Screening)
Screening Report (Colonoscopy)



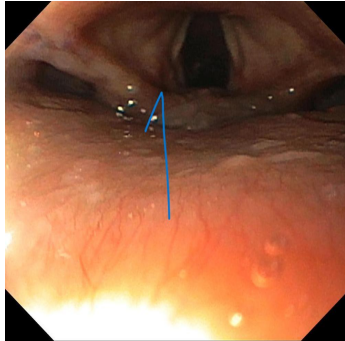

[9]



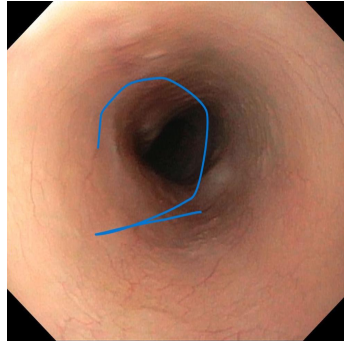

[10]



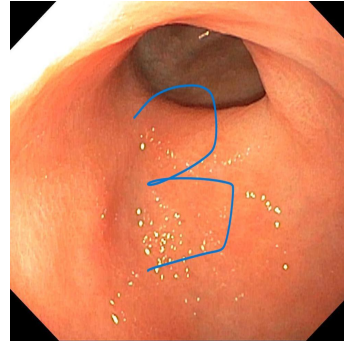

[11]



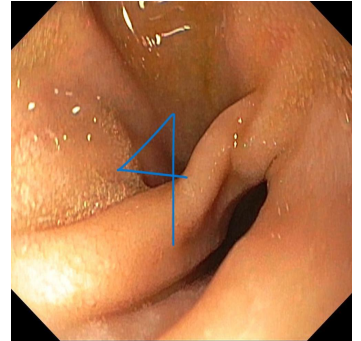

[12]

Signature_____ แพทย์นัดหมาย

Reported by EndoCAPTURE