



Medica Healthcare

989/17, แขวงนวลจันทร์ เขตบึงกุ่ม  
กรุงเทพมหานคร 10230

HN : TEST20250409

Name : นายtest test

Age : 01-01-2010 ( 15 ปี )

Operation Date : 09-04-2568

Treatment Coverage :

AN :

Gender: Male

Location :

โครงการคัดกรองมะเร็งลำไส้  
(Colonoscopy Screening)

Screening Report (Colonoscopy)

ENDOSCOPIST

แพทย์นัดหมาย

ASSISTANTS

N/A

ATTENDENT

PATIENT IN: -  
OPERATION TIME : -  
WITHDRAWAL TIME : -  
INSERTION TIME : -  
PLACE :  
ENDOSCOPE USED :  
BRIEF HISTORY :  
INDICATION :  
ANESTHESIA : N/A  
MEDICATION : N/A  
BOWEL PREPARATION : None  
TECHNIQUE : None  
FINDINGS:

|                      |        |
|----------------------|--------|
| Anal canal:          | Normal |
| Rectum:              | Normal |
| Sigmoid Colon:       | Normal |
| Descending Colon:    | Normal |
| Splenic flexure:     | Normal |
| Transverse Colon:    | Normal |
| Hepatic flexure:     | Normal |
| Ascending Colon:     | Normal |
| Appendiceal Orifice: | Normal |
| Cecum:               | Normal |
| Terminal ileum:      | Normal |

POST-DIAGNOSTIC

Normal Colonoscopy

PROCEDURE

None Other Procedure

COMPLICATION : None Complication

ESTIMATED BLOOD LOSS : N/A

BLOOD TRANSFUSION : N/A

PLAN : N/A



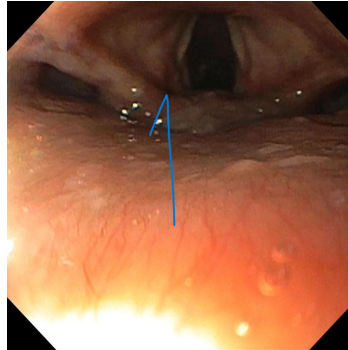

[1]Sigmoid Colon  
swqdeuqdeuq dedwefwe



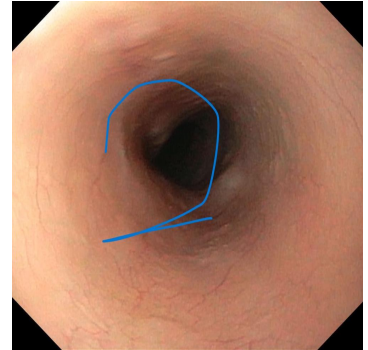

[2]Descending Colon  
fwefwre fsdfesdf



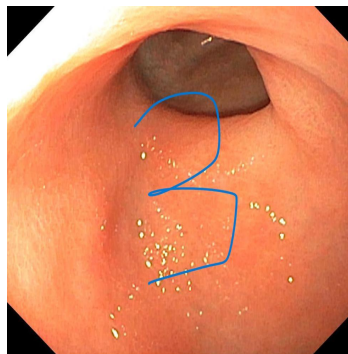

[3]Sigmoid Colon  
cefw sfdcdsfwd



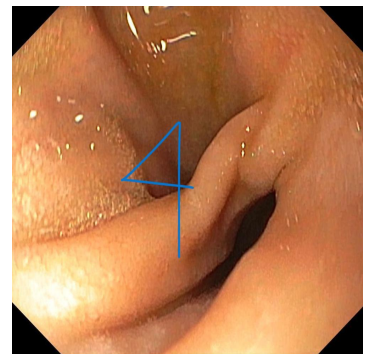

[4]Descending Colon  
dwefdwef ewefwefwefwe



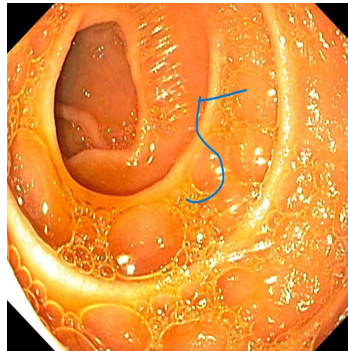

[5]Splenic flexure  
dewfdwef fdefwe



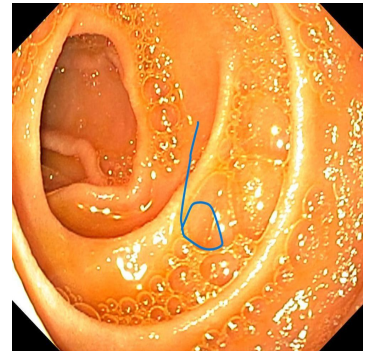

[6]Transverse Colon  
dwefdwef ddedwef



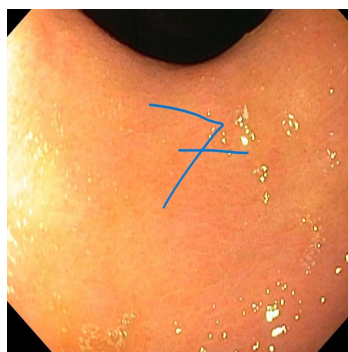

[7]Ascending Colon  
fcdfswe edfweffwfwref



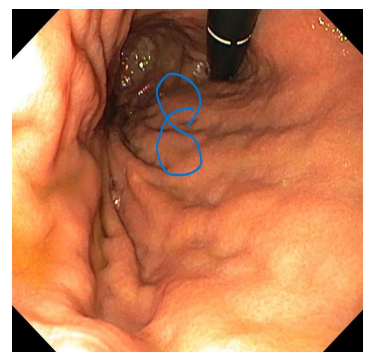

[8]Hepatic flexure  
efdwefdwef ewfwf

Signature

แพทย์นัดหมาย

Reported by EndoCAPTURE



Medica Healthcare

989/17, แขวงนวลจันทร์ เขตบึงกุ่ม  
กรุงเทพมหานคร 10230

HN : TEST20250409

Name : นายtest test

Age : 01-01-2010 ( 15 ปี )

Operation Date : 09-04-2568

Treatment Coverage :

AN :

Gender: Male

Location :

โครงการคัดกรองมะเร็งลำไส้  
(Colonoscopy Screening)

Screening Report (Colonoscopy)



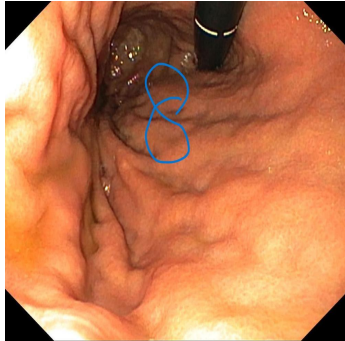

[8] Hepatic flexure  
efdwefdwef ewfwf



[9] Splenic flexure  
wefwefrwf frref

Signature

แพทย์นัดหมาย

Reported by EndoCAPTURE