



Medica Healthcare

989/17, แขวงนวลจันทร์ เขตบึงกุ่ม
กรุงเทพมหานคร 10230

HN : TEST20250409

Name : นายtest test

Age : 01-01-2010 (15 ปี)

Operation Date : 09-04-2568

Treatment Coverage :

AN :

Gender: Male

Location :

โครงการคัดกรองมะเร็งลำไส้
(Colonoscopy Screening)

Screening Report (Colonoscopy)

ENDOSCOPIST

แพทย์นัดหมาย

ASSISTANTS

N/A

ATTENDENT

PATIENT IN: -
OPERATION TIME : -
WITHDRAWAL TIME : -
INSERTION TIME : -
PLACE :
ENDOSCOPE USED :
BRIEF HISTORY :
INDICATION :
ANESTHESIA : N/A
MEDICATION : N/A
BOWEL PREPARATION : None
TECHNIQUE : None
FINDINGS:

Anal canal:	Normal
Rectum:	Normal
Sigmoid Colon:	Normal
Descending Colon:	Normal
Splenic flexure:	Normal
Transverse Colon:	Normal
Hepatic flexure:	Normal
Ascending Colon:	Normal
Appendiceal Orifice:	Normal
Cecum:	Normal
Terminal ileum:	Normal

POST-DIAGNOSTIC

Normal Colonoscopy

PROCEDURE

None Other Procedure

COMPLICATION : None Complication

ESTIMATED BLOOD LOSS : N/A

BLOOD TRANSFUSION : N/A

PLAN : N/A



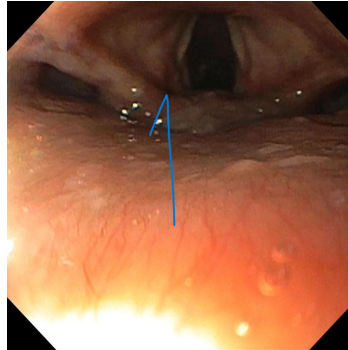

[1]Sigmoid Colon
swqdeuqdeuq dedwefwe



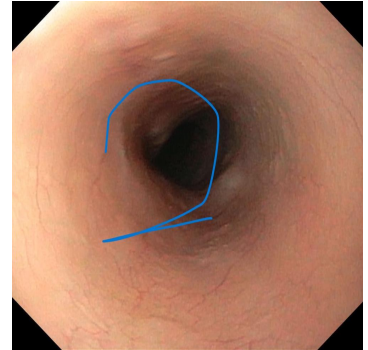

[2]Descending Colon
fwefwre fsdfesdf



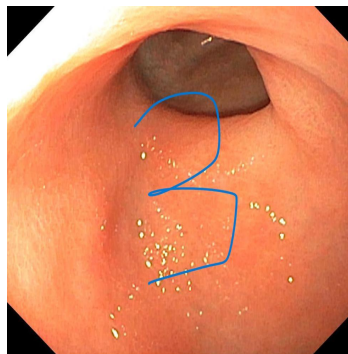

[3]Sigmoid Colon
cefw sfdcdsfwd



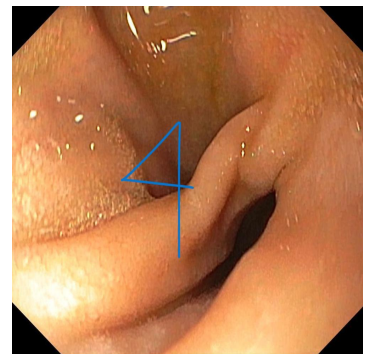

[4]Descending Colon
dwefdwef ewefwefwefwe



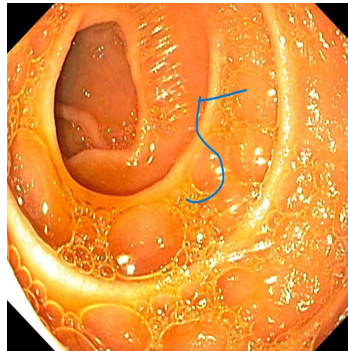

[5]Splenic flexure
dewfdwef fdefwe



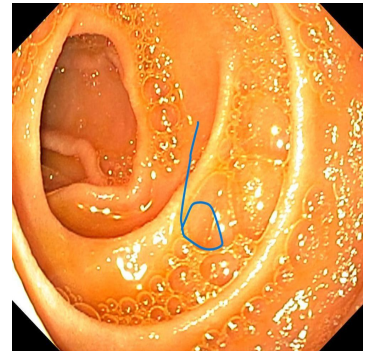

[6]Transverse Colon
dwefdwef ddedwef



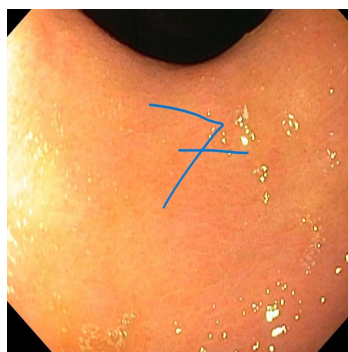

[7]Ascending Colon
fcdfswe edfweffwfwef



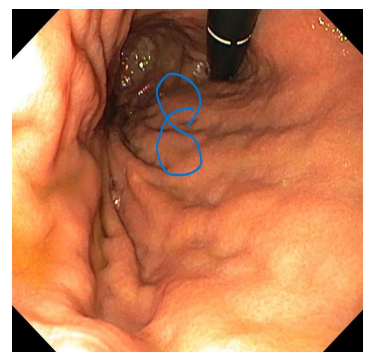

[8]Hepatic flexure
efdwefdwef ewfwf

Signature

แพทย์นัดหมาย

Reported by EndoCAPTURE



Medica Healthcare

989/17, แขวงนวลจันทร์ เขตบึงกุ่ม
กรุงเทพมหานคร 10230

HN : TEST20250409

Name : นายtest test

Age : 01-01-2010 (15 ปี)

Operation Date : 09-04-2568

Treatment Coverage :

AN :

Gender: Male

Location :

โครงการคัดกรองมะเร็งลำไส้
(Colonoscopy Screening)

Screening Report (Colonoscopy)



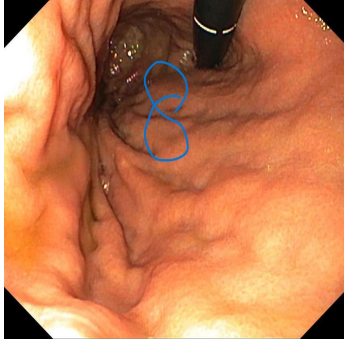

[8] Hepatic flexure
efdwefdwef ewfwf



[9] Splenic flexure
wefwefrwf frref

Signature

แพทย์นัดหมาย

Reported by EndoCAPTURE