



Image not found or type unknown

HN : test03

Name : นายtest test

Gender : ชาย

Age : 57 ปี

Operation Date : 25-03-2568 (14:18:48)

โครงการคัดกรองมะเร็งลำไส้ (Colonoscopy Screening)
Screening Report (Colonoscopy)

ENDOSCOPIST

แพทย์นัดหมาย

ASSISTANTS

N/A

ATTENDENT

PATIENT IN: 14:18:48
OPERATION TIME : 14:18:48 - 14:18:52 (0 Minutes)
WITHDRAWAL TIME :
INSERTION TIME :
PLACE :
ENDSCOPE USED : medica SN 00000 [medica]
BRIEF HISTORY :
INDICATION :
ANESTHESIA : N/A
MEDICATION : N/A
BOWEL PREPARATION : None
TECHNIQUE : None
FINDINGS:
Anal canal: Normal
Rectum: Normal
Sigmoid Colon: Normal
Descending Colon: Normal
Splenic flexure: Normal
Transverse Colon: Normal
Hepatic flexure: Normal
Ascending Colon: Normal
Appendiceal Orifice: Normal
Cecum: Normal
Terminal ileum: Normal
POST-DIAGNOSTIC
PROCEDURE
COMPLICATION : None Complication
ESTIMATED BLOOD LOSS : N/A
BLOOD TRANSFUSION : N/A
PLAN : N/A



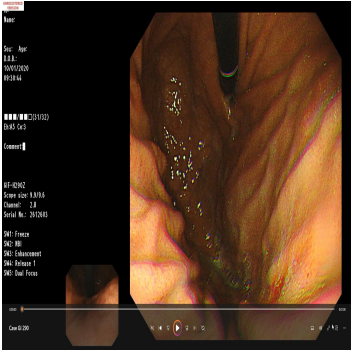

[1]Splenic flexure



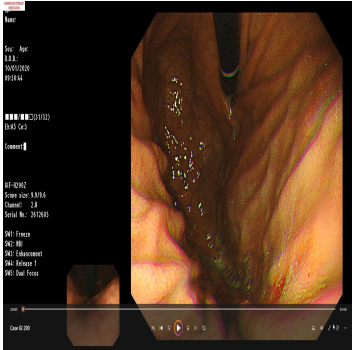

[2]Descending Colon

Signature_____แพทย์นัดหมาย

Reported by EndoCAPTURE