



โรงพยาบาลสุราษฎร์ธานี

168 ม.3 ต.ด่านซ้าย อ.ด่านซ้าย จ.เลย
42120

HN : 00001717

Name : นางไพโรธย์ ด่อนแก้ว
Age : 01-01-1961 (64 ปี)

AN :

Gender: Female
Location :

โครงการคัดกรองมะเร็งลำไส้
(Colonoscopy Screening)

Operation Date : 14-01-2568 08:34:45
Treatment Coverage :

ENDOSCOPIST

ASSISTANTS

ATTENDENT

พว.อภัยนุช นันทา

N/A

PATIENT IN: 08:34:45

OPERATION TIME : 08:34:45 - 08:44:12 (9 Minutes)

WITHDRAWAL TIME : - 08:44:12 (524 Minutes)

INSERTION TIME : 08:34:45 - 00000000 (514 Minutes)

PLACE : Scope 1

ENDOSCOPE USED : GIF-1100-OR01 SN 2201520
[GIF-1100]

BRIEF HISTORY :

INDICATION : CRC screening
Fit Positive

ANESTHESIA : N/A

MEDICATION : N/A

BOWEL PREPARATION : None

TECHNIQUE : None

FINDINGS:

Anal canal: Normal
Rectum: Normal
Sigmoid Colon: Normal
Descending Colon: Normal
Splenic flexure: Normal
Transverse Colon: Normal
Hepatic flexure: Normal
Ascending Colon: out pouching lesion 2 mm in diameter without sign of infection or inflammation => diverticular

Appendiceal Orifice: Normal
Cecum: Normal
Terminal ileum: Normal

POST-DIAGNOSTIC

colonic diverticular

PROCEDURE

4523 Colonoscopy

COMPLICATION : None Complication

ESTIMATED BLOOD LOSS : N/A

BLOOD TRANSFUSION : N/A

PLAN : N/A



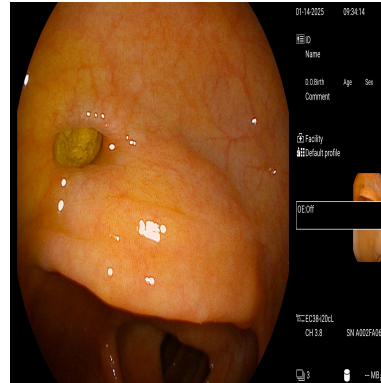

[1]Ascending Colon



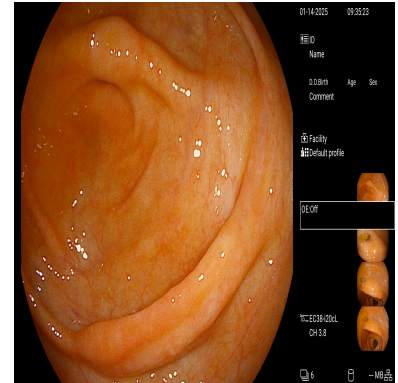

[2]



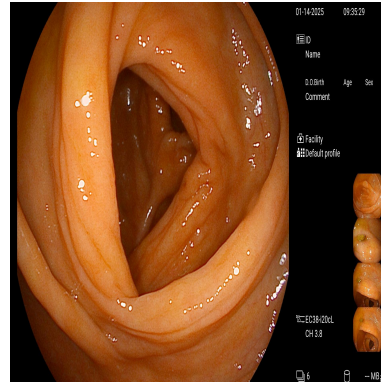

[3]



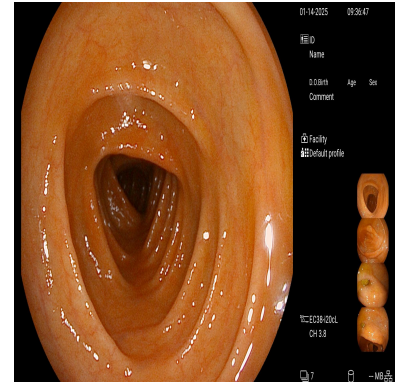

[4]



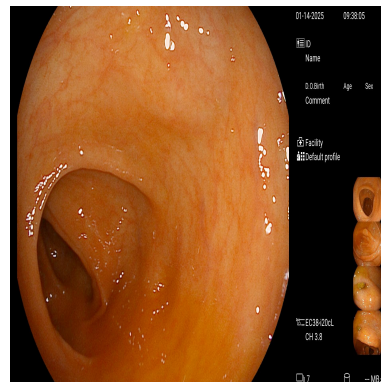

[5]



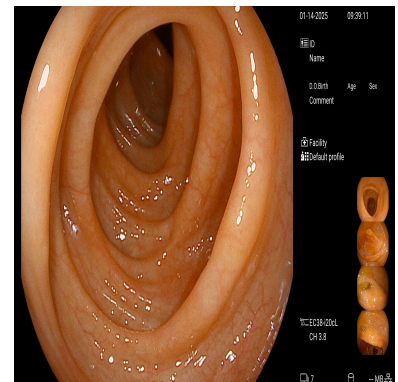

[6]



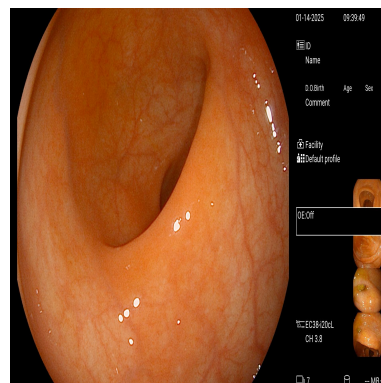

[7]



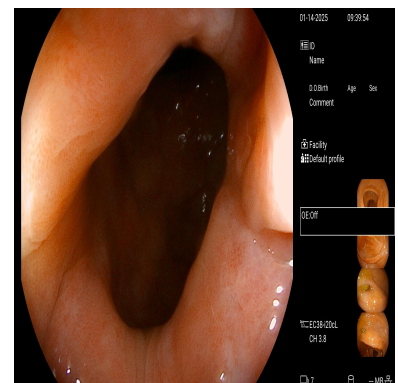

[8]

Signature _____ พว.อภัยนุช นันทา

Reported by EndoINDEX