



โรงพยาบาลสุราษฎร์ธานี

168 ม.3 ต.ด่านซ้าย อ.ด่านซ้าย จ.เลย
42120

HN : 00003310

Name : น.ส.คุณา เนตรแสงศรี
Age : 01-01-1965 (60 ปี)

AN :

Gender: Female
Location :

โครงการคัดกรองมะเร็งลำไส้
(Colonoscopy Screening)

Operation Date : 14-01-2568 11:40:08
Treatment Coverage :

Screening Report (Colonoscopy)

ENDOSCOPIST

นพ.พัชร สอหิรินทร์

ASSISTANTS

N/A

ATTENDENT

PATIENT IN: 11:40:08

OPERATION TIME : 11:40:08 - 11:56:33 (16
Minutes)

WITHDRAWAL TIME : - 11:56:33 (716 Minutes)

INSERTION TIME : 11:40:08 - 00000000 (700
Minutes)

PLACE : Scope 1

ENDOSCOPE USED : GIF-1100-OR01 SN 2201520
[GIF-1100]

BRIEF HISTORY :

INDICATION : CRC screening
Fit Positive

ANESTHESIA : N/A

MEDICATION : N/A

BOWEL PREPARATION : None

TECHNIQUE : None

FINDINGS:

Anal canal:	Normal
Rectum:	Normal
Sigmoid Colon:	Normal
Descending Colon:	Normal
Splenic flexure:	Normal
Transverse Colon:	Normal
Hepatic flexure:	Normal
Ascending Colon:	polyp 0.5 un
Appendiceal Orifice:	Normal
Cecum:	Normal
Terminal ileum:	N/A

POST-DIAGNOSTIC

K635 Colonic polyp

PROCEDURE

4542 Polypectomy

COMPLICATION : None Complication

ESTIMATED BLOOD LOSS : N/A

BLOOD TRANSFUSION : N/A

PLAN : N/A



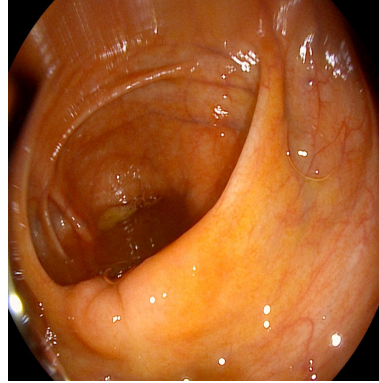

[1]



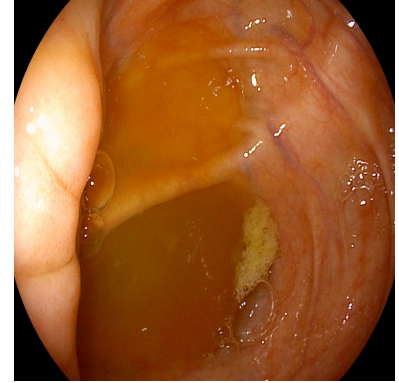

[2]



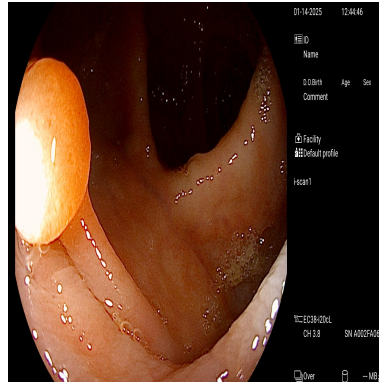

[3]



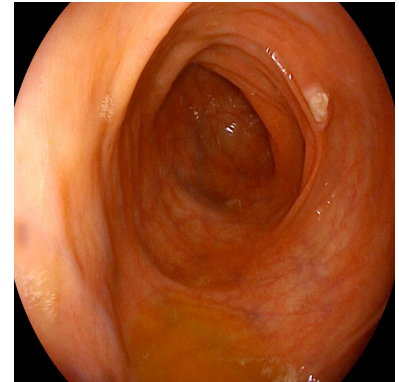

[4]



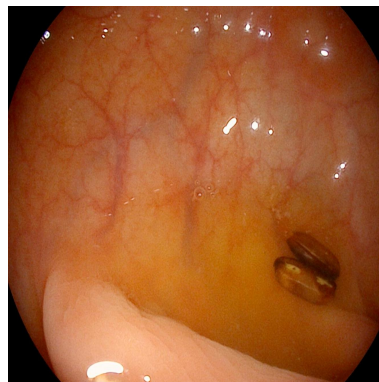

[5]



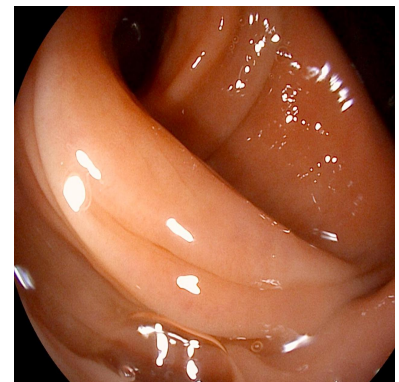

[6]



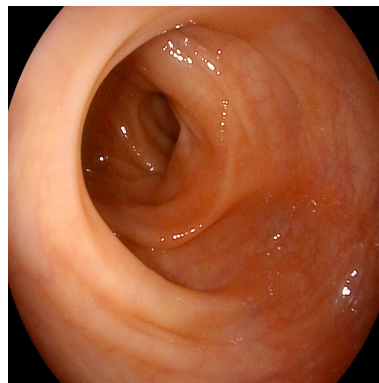

[7]



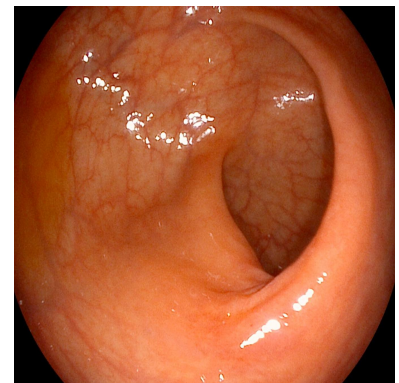

[8]

Signature _____ นพ.พัชร สอหิรินทร์

Reported by EndoINDEX