โรงพยาบาลยุพราชด่านซ้าย
168 ม.3 ต.ด่านซ้าย อ.ด่านซ้าย จ.เลย 42120

HN : 00003563
Name : นางเชียม สีแสง
Age : 01-01-1955 ( 70 ปี )
Operation Date : 14-01-2568 10:17:37
Treatment Coverage :

AN :
Gender: Female
Location :

โครงการคัดกรองมะเร็งลำไส้
(Colonoscopy Screening)
Screening Report (Colonoscopy)

**ENDOSCOPIST**
นพ.กนกพจน์ จันทร์ภิวัฒน์

**ASSISTANTS**
N/A

**ATTENDENT**

**PATIENT IN:** 10:17:37
**OPERATION TIME :** 10:17:37 - 10:33:20 ( 15 Minutes )
**WITHDRAWAL TIME :** 10:20:21 - 10:33:20 (12 Minutes)
**INSERTION TIME :** 10:17:37 - 10:20:21 ( 2 Minutes )
**PLACE :** Scope 1
**ENDOSCOPE USED :** GIF-1100-OR01 SN 2201520 [GIF-1100]
**BRIEF HISTORY :**
**INDICATION :** CRC screening
Fit Positive
**ANESTHESIA :** IV sedation
**MEDICATION :** N/A
**BOWEL PREPARATION :** Fair
**TECHNIQUE :** None
**FINDINGS:**

| | |
|---|---|
| Anal canal: | **Internal hemorrhoids** |
| Rectum: | **Normal** |
| Sigmoid Colon: | **Normal** |
| Descending Colon: | **Normal** |
| Splenic flexure: | **Normal** |
| Transverse Colon: | **Normal** |
| Hepatic flexure: | **Normal** |
| Ascending Colon: | **A sessile polyp 5 mm** |
| Appendiceal Orifice: | **Normal** |
| Cecum: | **Normal** |
| Terminal ileum: | **Normal** |

**POST-DIAGNOSTIC**
K635 Colonic polyp
I842 Internal hemorrhoids without complication
**PROCEDURE**
4542 Polypectomy
**SPECIMEN :** Polyp at ascending 1 Bottle
**COMPLICATION :** No Immediate Complication
**ESTIMATED BLOOD LOSS :** N/A
**BLOOD TRANSFUSION :** N/A
**PLAN :** N/A

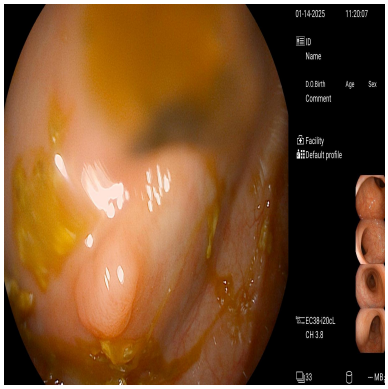
[1]

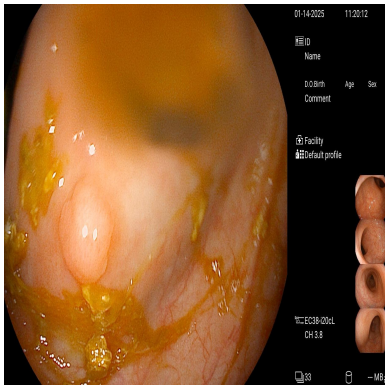
[2]

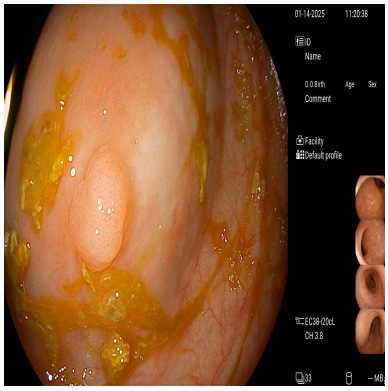
[3]

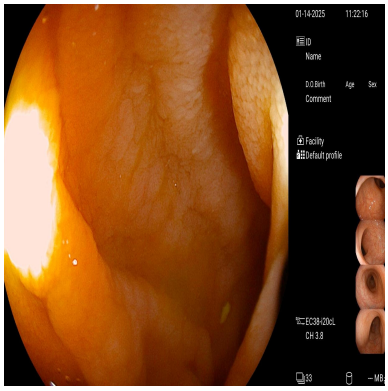
[4]

[5]

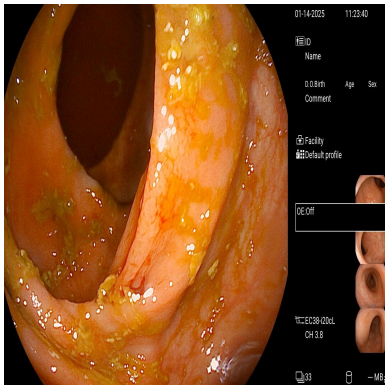
[6]

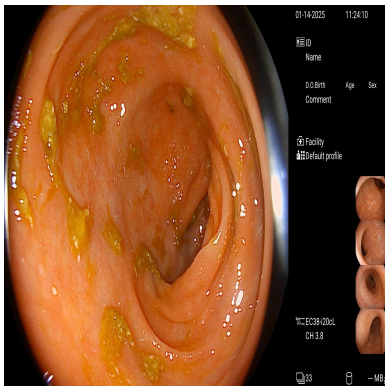
[7]

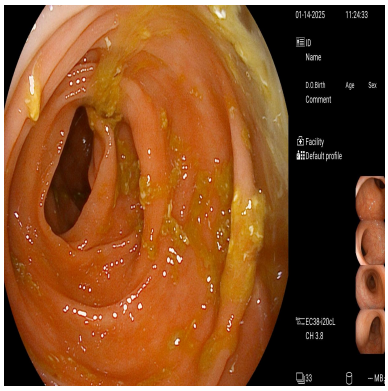
[8]

**Signature**_____ นพ.กนกพจน์ จันทร์ภิวัฒน์

Reported by EndoINDEX

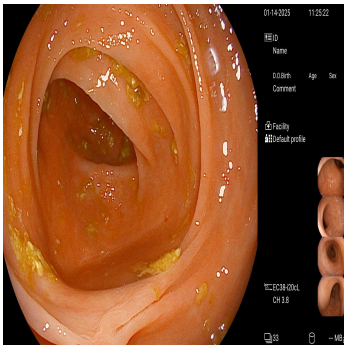
[9]

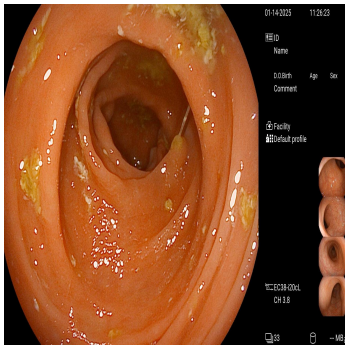
[10]

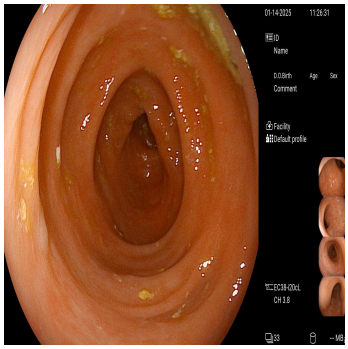
[11]

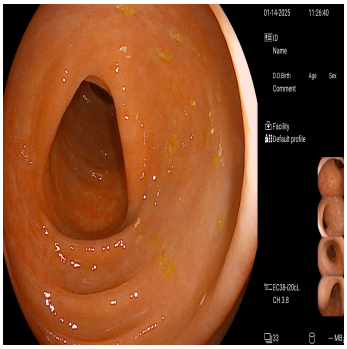
[12]

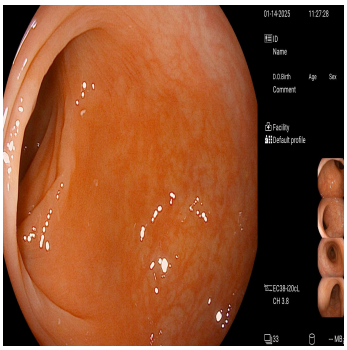
[13]

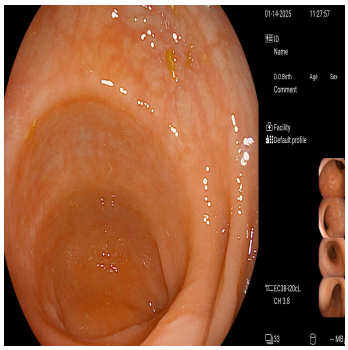
[14]

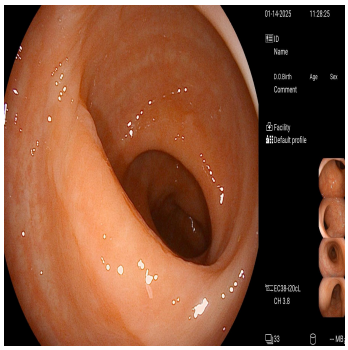
[15]

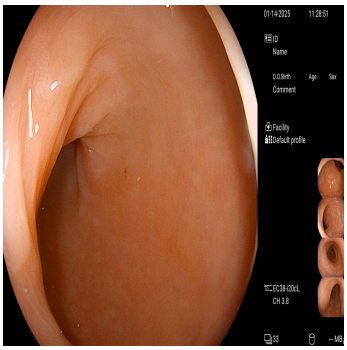
[16]

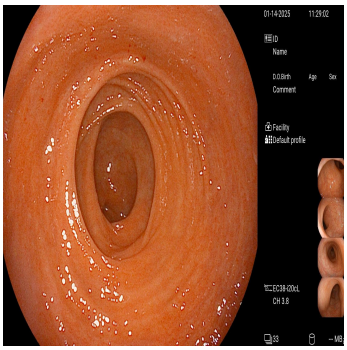
[17]

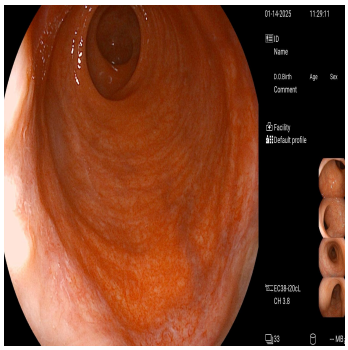
[18]