



โรงพยาบาลด่านซ้าย

989/17 ถนนวลจันทร์ แขวงวลจันทร์
เขตบึงกุ่ม กทม. 10230

HN : 00005970

Name : นายคำปิ่น วงษ์อุปรี
Age : 01-01-1964 (61 ปี)
Operation Date : 13-01-2568
Treatment Coverage :

AN :

Gender: Male
Location :
Equipment : GIF-1100 GIF-XP180

โครงการคัดกรองมะเร็งลำไส้
(Colonoscopy Screening)

Screening Report (Colonoscopy)

ENDOSCOPIST

นพ.ศิริบูรณ์ อัครธัญญ์

ASSISTANTS

N/A

ATTENDENT

PATIENT IN: -

OPERATION TIME : -

WITHDRAWAL TIME : -

INSERTION TIME : -

Boston Bowel Prep Score : -

PLACE :

ENDOSCOPE USED : GIF-1100-OR01 SN 2201520
[GIF-1100]

BRIEF HISTORY :

INDICATION : CRC screening

ANESTHESIA : IV sedation

MEDICATION : N/A

BOWEL PREPARATION : Good

TECHNIQUE : None

FINDINGS:

Anal canal:

Normal

Rectum:

Normal

Sigmoid Colon:

Normal

Descending Colon:

Normal

Splenic flexure:

Normal

Transverse Colon:

A 3-mm sessile polyp,
NICDE-II, prophylactic
clipsx2

Hepatic flexure:

Normal

Ascending Colon:

Normal

Appendiceal Orifice:

Normal

Cecum:

A 1-cm sessile polyp,
NICE_II

Terminal ileum:

Normal

POST-DIAGNOSTIC

K635 Colonic polyp

PROCEDURE

4542 Polypectomy

4523 Colonoscopy

COMPLICATION : None Complication

ESTIMATED BLOOD LOSS : N/A

BLOOD TRANSFUSION : N/A

PLAN : N/A



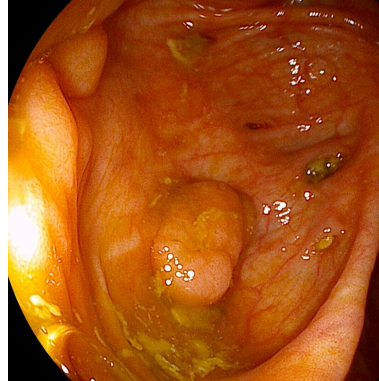

[1]Cecum



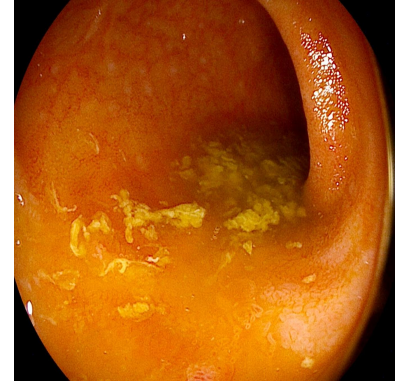

[2]Terminal ileum



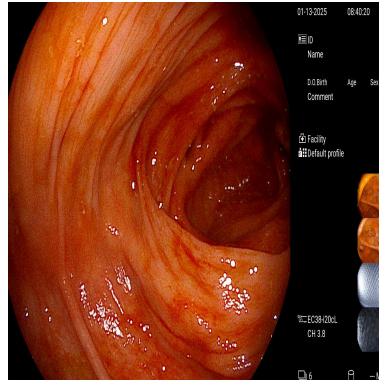

[3]Ascending Colon



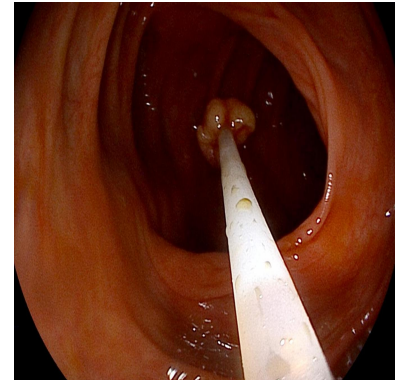

[4]Descending Colon



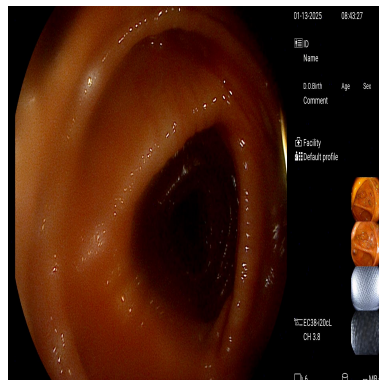

[5]Descending Colon



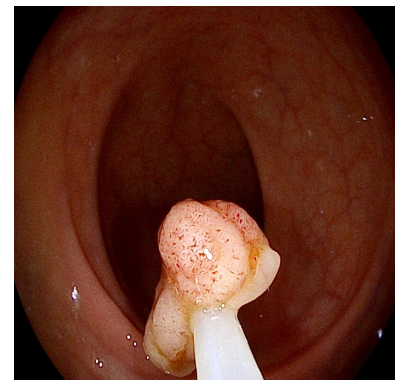

[6]Rectum

Signature _____ นพ.ศิริบูรณ์ อัครธัญญ์

Reported by EndoINDEX