



โรงพยาบาลสุราษฎร์ธานี

168 ม.3 ต.ด่านซ้าย อ.ด่านซ้าย จ.เลย
42120

HN : 00010065

Name : นางสาวกัทธรา ภูมิรัตน์
Age : 01-01-1963 (62 ปี)

AN :

Gender: Female
Location :

โครงการคัดกรองมะเร็งลำไส้
(Colonoscopy Screening)

Operation Date : 14-01-2568 10:48:33
Treatment Coverage :

Screening Report (Colonoscopy)

ENDOSCOPIST

แพทย์นัดหมาย -

ASSISTANTS

N/A

ATTENDENT

PATIENT IN: 10:48:33

OPERATION TIME : 10:48:33 - 11:11:28 (22
Minutes)

WITHDRAWAL TIME : - 11:11:28 (671 Minutes)

INSERTION TIME : 10:48:33 - 00000000 (648
Minutes)

PLACE :

ENDOSCOPE USED : GIF-1100-OR01 SN 2201520
[GIF-1100]

BRIEF HISTORY : Screening colonoscopy

INDICATION : Fit Positive

ANESTHESIA : IV sedation

MEDICATION : N/A

PRE-DIAGNOSTIC : Occult GI hemorrhage

BOWEL PREPARATION : Excellent

TECHNIQUE : None

FINDINGS:

Anal canal:	Normal
Rectum:	Normal
Sigmoid Colon:	Normal
Descending Colon:	Normal
Splenic flexure:	Normal
Transverse Colon:	Normal
Hepatic flexure:	Normal
Ascending Colon:	Normal
Appendiceal Orifice:	Normal
Cecum:	Normal
Terminal ileum:	N/A

POST-DIAGNOSTIC

Normal Colonoscopy

PROCEDURE

None Other Procedure

COMPLICATION : No Immediate Complication

ESTIMATED BLOOD LOSS : N/A

BLOOD TRANSFUSION : N/A

PLAN : N/A



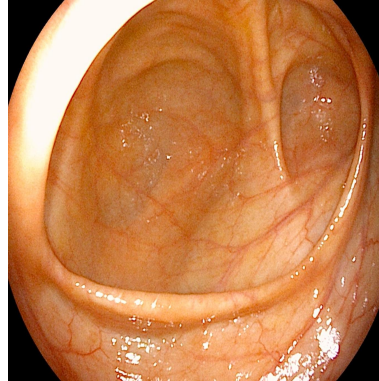

[1]Cecum



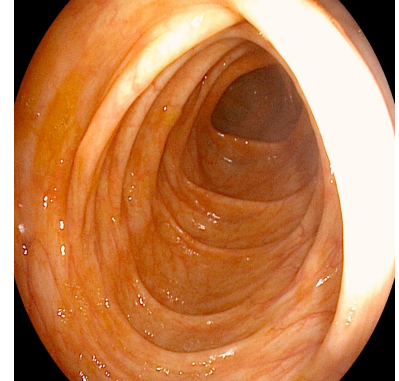

[2]Ascending Colon



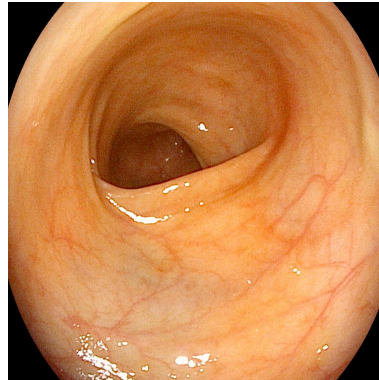

[3]Transverse Colon



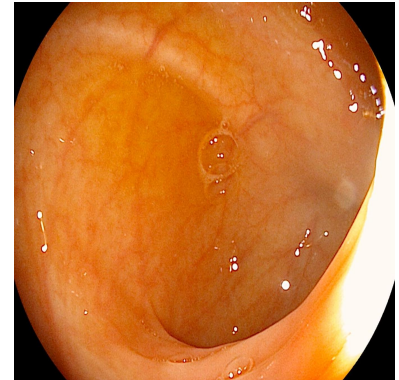

[4]Descending Colon



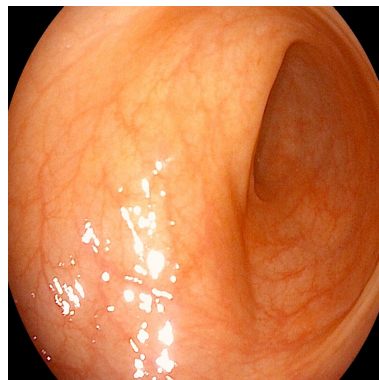

[5]Descending Colon



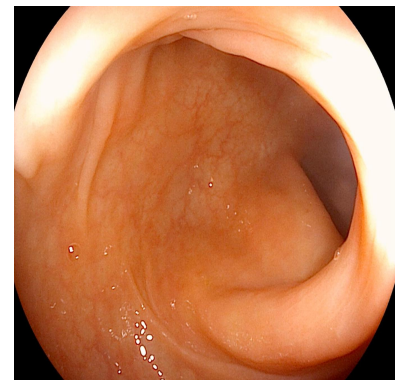

[6]Sigmoid Colon



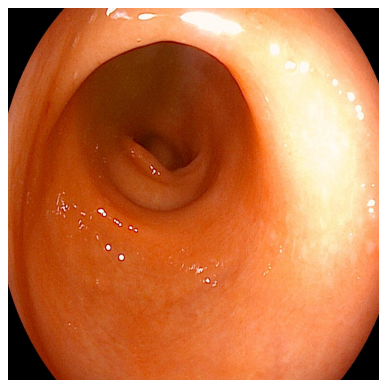

[7]Rectum



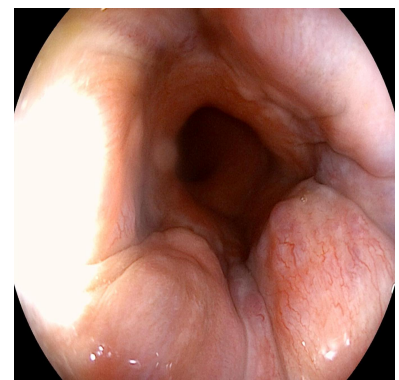

[8]Rectum

Signature _____ แพทย์นัดหมาย -

Reported by EndoINDEX