



โรงพยาบาลสุราษฎร์ธานี

168 ม.3 ต.ด่านซ้าย อ.ด่านซ้าย จ.เลย
42120

HN : 00010247

Name : นางทองเตย เชื้อบุญมี
Age : 01-01-1972 (53 ปี)

AN :

Gender: Female
Location :

โครงการคัดกรองมะเร็งลำไส้

(Colonoscopy Screening)

Screening Report (Colonoscopy)

Operation Date : 14-01-2568 10:50:40

Treatment Coverage :

ENDOSCOPIST

นพ.กนกพจน์ จันทรภักดิ์

ASSISTANTS

N/A

ATTENDENT

PATIENT IN: 10:50:40

OPERATION TIME : 10:50:40 - 11:08:23 (17
Minutes)

WITHDRAWAL TIME : 10:55:00 - 11:08:23 (13
Minutes)

INSERTION TIME : 10:50:40 - 10:55:00 (4 Minutes
)

PLACE :

ENDOSCOPE USED : GIF-1100-OR01 SN 2201520
[GIF-1100]

BRIEF HISTORY :

INDICATION : CRC screening
Fit Positive

ANESTHESIA : IV sedation

MEDICATION : N/A

BOWEL PREPARATION : Excellent

TECHNIQUE : Water Infusion

FINDINGS:

Anal canal:	Large internal hemorrhoids with spot bleeding
Rectum:	Normal
Sigmoid Colon:	Normal
Descending Colon:	Normal
Splenic flexure:	Normal
Transverse Colon:	Normal
Hepatic flexure:	Normal
Ascending Colon:	Normal
Appendiceal Orifice:	Normal
Cecum:	Normal
Terminal ileum:	Normal

POST-DIAGNOSTIC

Bleeding internal hemorrhoids

PROCEDURE

4523 Colonoscopy

COMPLICATION : No Immediate Complication

ESTIMATED BLOOD LOSS : N/A

BLOOD TRANSFUSION : N/A

PLAN : N/A



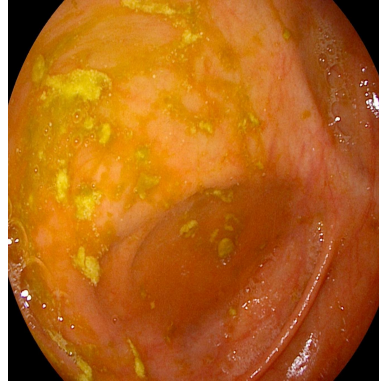

[1]



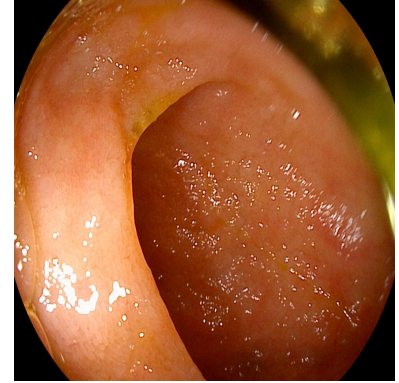

[2]



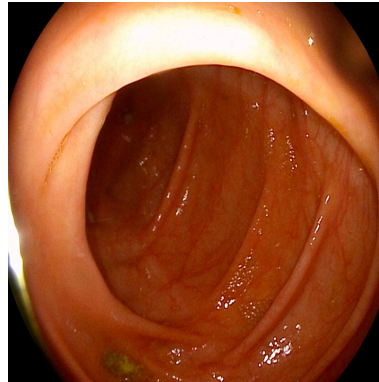

[3]



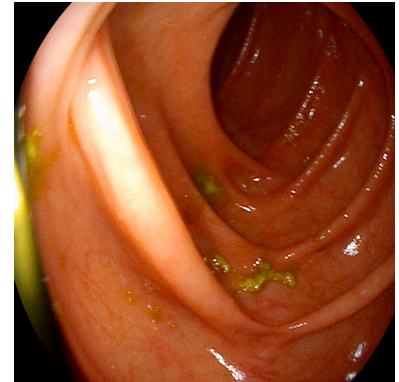

[4]



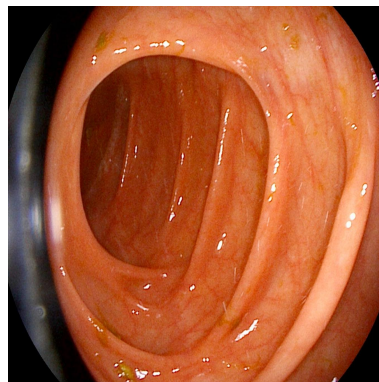

[5]



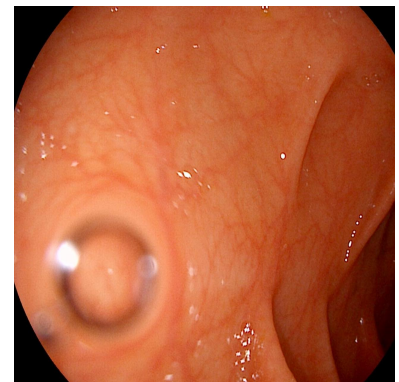

[6]



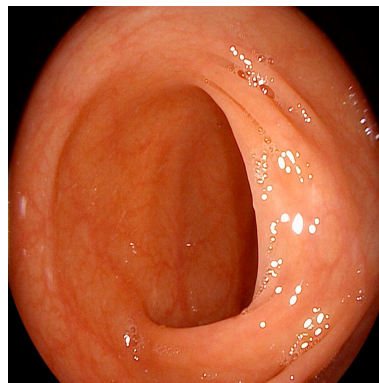

[7]



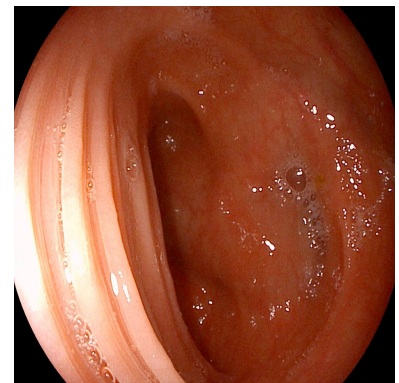

[8]

Signature _____ นพ.กนกพจน์ จันทรภักดิ์

Reported by EndoINDEX



โรงพยาบาลราชดำเนินชัย

168 ม.3 ต.ด่านซ้าย อ.ด่านซ้าย จ.เลย
42120

HN : 00010247

Name : นางทองเตย เชื้อบุญมี
Age : 01-01-1972 (53 ปี)

AN :

Gender: Female
Location :

โครงการคัดกรองมะเร็งลำไส้
(Colonoscopy Screening)

Operation Date : 14-01-2568 10:50:40

Treatment Coverage :

Screening Report (Colonoscopy)



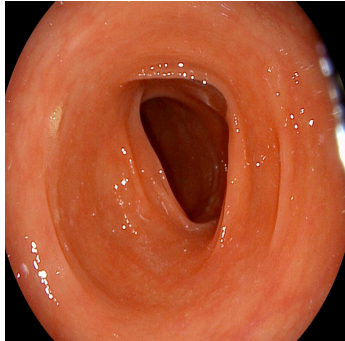

[9]



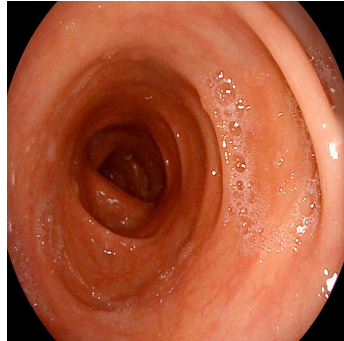

[10]



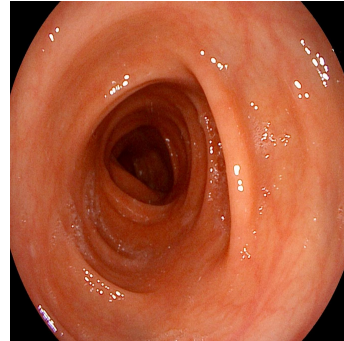

[11]



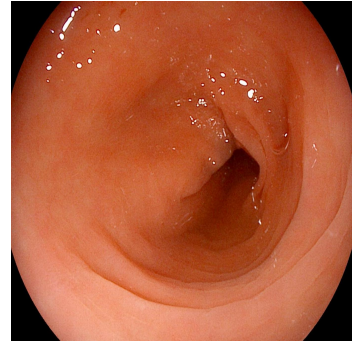

[12]



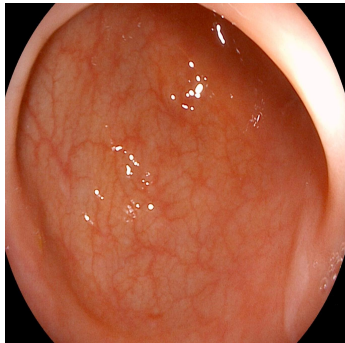

[13]



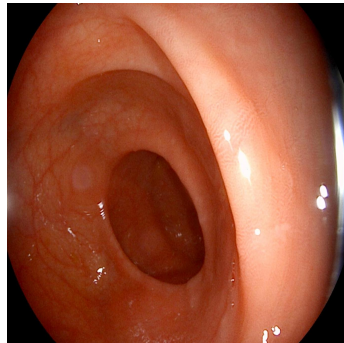

[14]



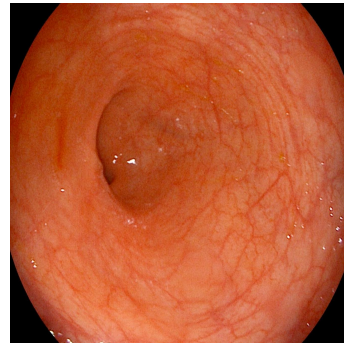

[15]



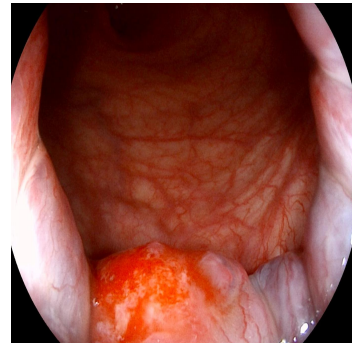

[16]



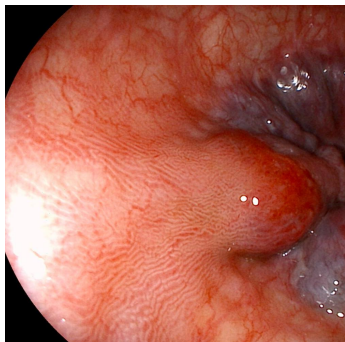

[17]

Signature _____ นพ.นุกพจน์ จันทรภักดิ์

Reported by EndoINDEX