



โรงพยาบาลสุราษฎร์ธานี

168 ม.3 ต.ด่านซ้าย อ.ด่านซ้าย จ.เลย  
42120

HN : 00011419

Name : นางลา สีทาสังข์  
Age : 01-01-1959 ( 66 ปี )

AN :

Gender: Female  
Location :

โครงการคัดกรองมะเร็งลำไส้  
(Colonoscopy Screening)

Operation Date : 14-01-2568 08:21:47  
Treatment Coverage :

Screening Report (Colonoscopy)

#### ENDOSCOPIST

แพทย์นัดหมาย -

#### ASSISTANTS

N/A

#### ATTENDENT

PATIENT IN: 08:21:47

OPERATION TIME : 08:21:47 - 08:35:52 ( 14  
Minutes )

WITHDRAWAL TIME : - 08:35:52 (515 Minutes)

INSERTION TIME : 08:21:47 - 00000000 ( 501  
Minutes )

PLACE :

ENDOSCOPE USED : GIF-1100-OR01 SN 2201520  
[GIF-1100]

BRIEF HISTORY : Screening colonoscopy

INDICATION : Fit Positive

ANESTHESIA : IV sedation

MEDICATION : N/A

PRE-DIAGNOSTIC : Occult GI hemorrhage

BOWEL PREPARATION : Excellent

TECHNIQUE : None

#### FINDINGS:

|                      |        |
|----------------------|--------|
| Anal canal:          | Normal |
| Rectum:              | Normal |
| Sigmoid Colon:       | Normal |
| Descending Colon:    | Normal |
| Splenic flexure:     | Normal |
| Transverse Colon:    | Normal |
| Hepatic flexure:     | Normal |
| Ascending Colon:     | Normal |
| Appendiceal Orifice: | Normal |
| Cecum:               | Normal |
| Terminal ileum:      | N/A    |

#### POST-DIAGNOSTIC

Normal Colonoscopy

#### PROCEDURE

None Other Procedure

COMPLICATION : No Immediate Complication

ESTIMATED BLOOD LOSS : N/A

BLOOD TRANSFUSION : N/A

PLAN : N/A



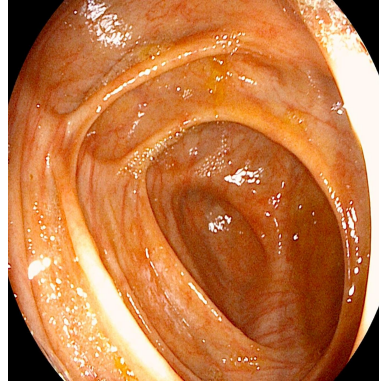

[1]Cecum



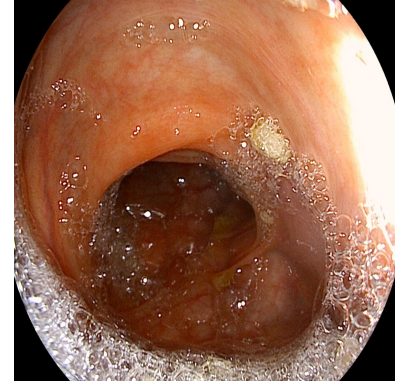

[2]Ascending Colon



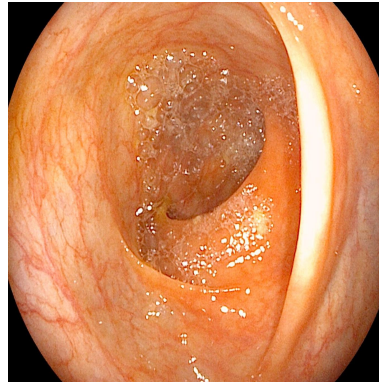

[3]Transverse Colon



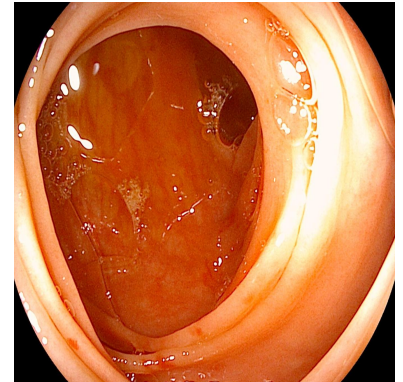

[4]Descending Colon



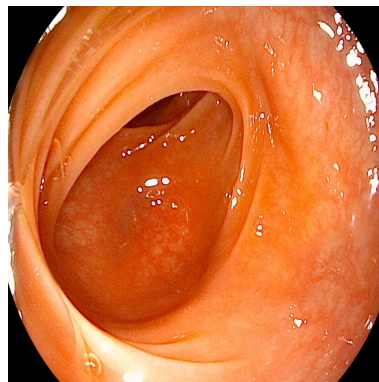

[5]Descending Colon



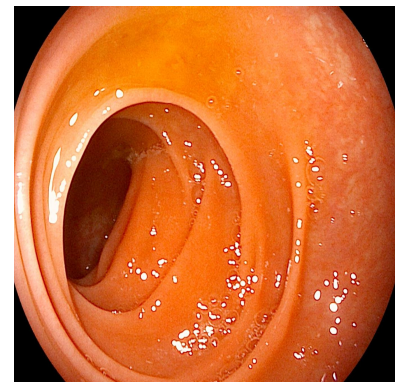

[6]Sigmoid Colon



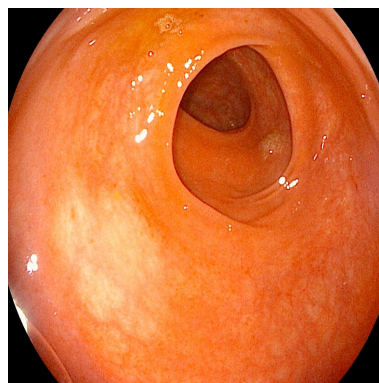

[7]Rectum



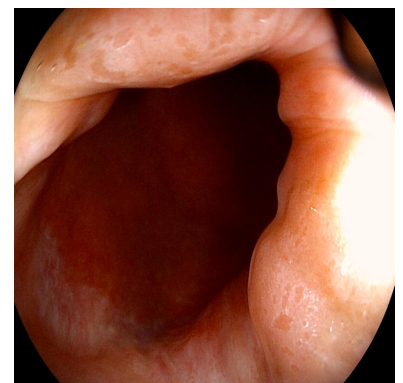

[8]Anal canal

Signature \_\_\_\_\_ แพทย์นัดหมาย -

Reported by EndoINDEX