



โรงพยาบาลพรชานชัย

168 ม.3 ต.ด่านซ้าย อ.ด่านซ้าย จ.เลย
42120

HN : 00011485

Name : นางจุฬารัตน์ พรหมรักษา
Age : 01-01-1959 (66 ปี)

AN :

Gender: Female
Location :

โครงการคัดกรองมะเร็งลำไส้

(Colonoscopy Screening)

Screening Report (Colonoscopy)

Operation Date : 14-01-2568 11:26:10

Treatment Coverage :

ENDOSCOPIST

แพทย์นัดหมาย -

ASSISTANTS

N/A

ATTENDENT

PATIENT IN: 11:26:10

OPERATION TIME : 11:26:10 - 11:46:24 (20 Minutes)

WITHDRAWAL TIME : - 11:46:24 (706 Minutes)

INSERTION TIME : 11:26:10 - 00000000 (686 Minutes)

PLACE : Scope 1

ENDOSCOPE USED : GIF-1100-OR01 SN 2201520 [GIF-1100]

BRIEF HISTORY :

INDICATION : CRC screening

ANESTHESIA : IV sedation

MEDICATION : N/A

BOWEL PREPARATION : Excellent

TECHNIQUE : None

FINDINGS:

Anal canal:

Normal

Rectum:

polyp 0.3 cm at upper rectum 15 cm from AV

Sigmoid Colon:

Normal

Descending Colon:

Normal

Splenic flexure:

Normal

Transverse Colon:

Normal

Hepatic flexure:

Normal

Ascending Colon:

Normal

Appendiceal Orifice:

Normal

Cecum:

Normal

Terminal ileum:

N/A

POST-DIAGNOSTIC

K621 Rectal polyp

PROCEDURE

4523 Colonoscopy

4542 Polypectomy

COMPLICATION : No Immediate Complication

ESTIMATED BLOOD LOSS : N/A

BLOOD TRANSFUSION : N/A

PLAN : N/A



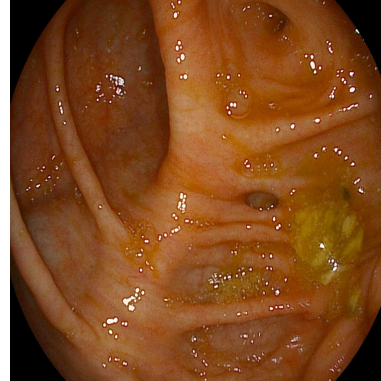

[1]Cecum



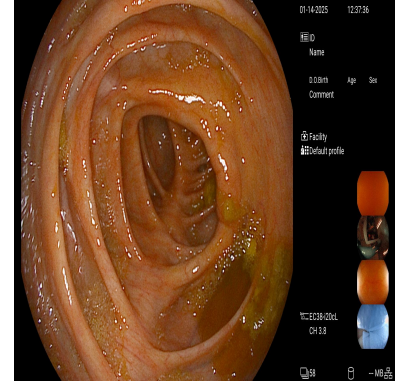

[2]Ascending Colon



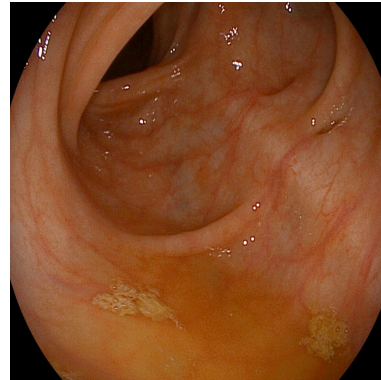

[3]Transverse Colon



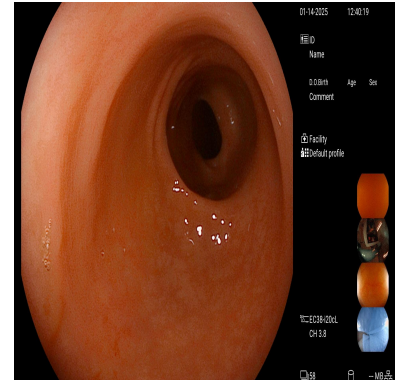

[4]Descending Colon



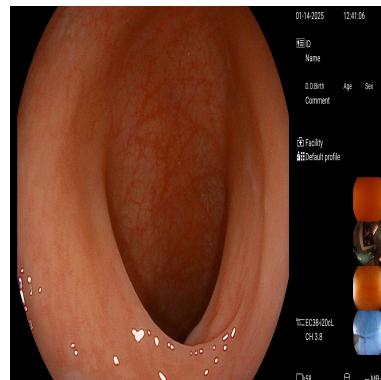

[5]Sigmoid Colon



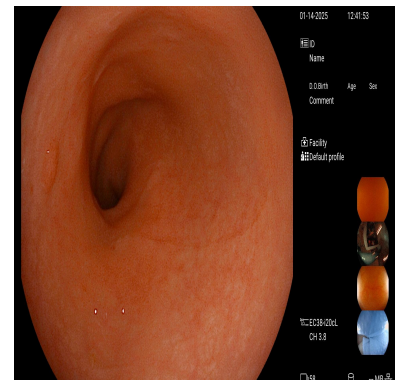

[6]Rectum
polyp 0.3 cm



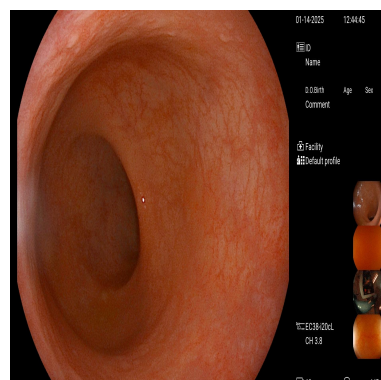

Signature _____ แพทย์นัดหมาย -

Reported by EndoINDEX