



โรงพยาบาลสุราษฎร์ธานี

168 ม.3 ต.ด่านซ้าย อ.ด่านซ้าย จ.เลย
42120

HN : 00015476

Name : นายจินดา เชื้อบุญมี
Age : 01-01-1964 (61 ปี)

Operation Date : 13-01-2568

Treatment Coverage :

AN :

Gender: Male

Location :

โครงการคัดกรองมะเร็งลำไส้

(Colonoscopy Screening)

Screening Report (Colonoscopy)

ENDOSCOPIST

พญ.ภาณิญา เพิ่มพิพัฒน์

ASSISTANTS

N/A

ATTENDENT

PATIENT IN: -

OPERATION TIME : -

WITHDRAWAL TIME : -

INSERTION TIME : -

PLACE :

ENDOSCOPE USED : GIF-1100-OR01 SN 2201520
[GIF-1100]

BRIEF HISTORY : FIT +ve 2568

INDICATION : Fit Positive

ANESTHESIA : IV sedation

MEDICATION : Fentanyl 50 mcg.

PRE-DIAGNOSTIC : FIT +ve 2568

BOWEL PREPARATION : Good

TECHNIQUE : Water Infusion

FINDINGS:

Anal canal:

sessile polyp size 5 mm
S/P HSP

Rectum:

sessile polyp size 4 mm
S/P HSP

Sigmoid Colon:

Normal

Descending Colon:

Normal

Splenic flexure:

Normal

Transverse Colon:

multiple diverticular
without complication

Hepatic flexure:

multiple diverticular
without complication

Ascending Colon:

multiple diverticular
without complication

Appendiceal Orifice:

Normal

Cecum:

multiple diverticular
without complication ,
sessile polyp size 2 mm
S/P biopsy
Normal

Terminal ileum:

POST-DIAGNOSTIC

K635 Colonic polyp

K621 Rectal polyp

PROCEDURE

4523 Colonoscopy

4525 Biopsy

4542 Polypectomy

SPECIMEN : cecum , rectum ,sigmoid 3 Bottle

COMPLICATION : No Immediate Complication

ESTIMATED BLOOD LOSS : 0.1 ml.

BLOOD TRANSFUSION : 0 ml.

PLAN : N/A



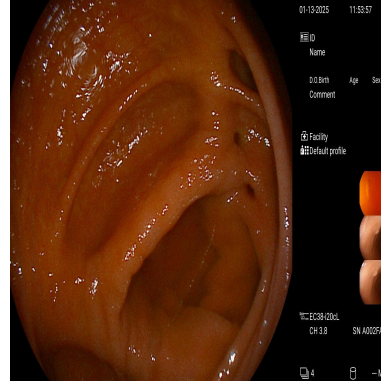

[1]Cecum



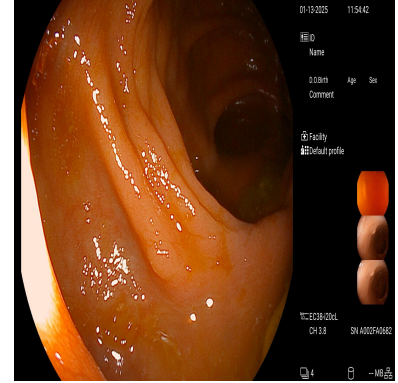

[2]Cecum



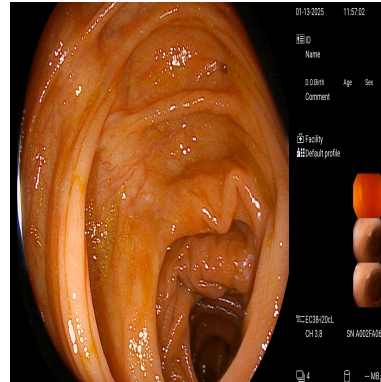

[3]Hepatic flexure



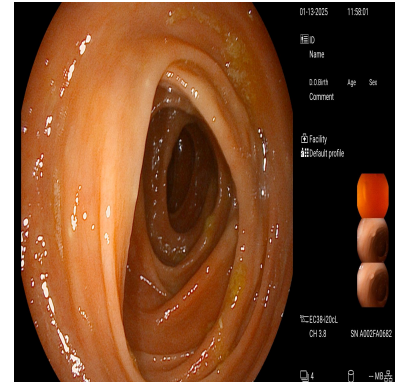

[4]Transverse Colon



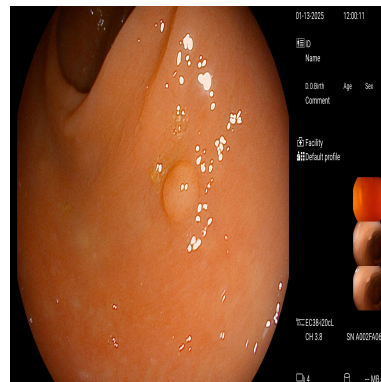

[5]Rectum



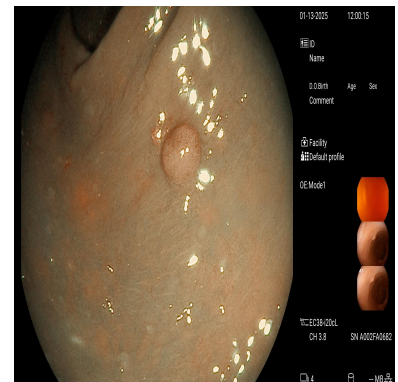

[6]Rectum



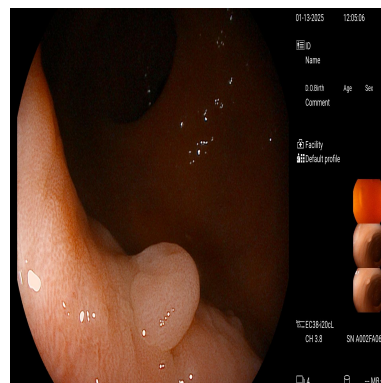

[7]Anal canal



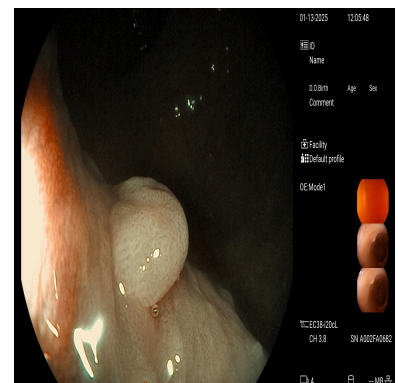

[8]Anal canal

Signature _____ พญ.ภาณิญา เพิ่มพิพัฒน์

Reported by EndoINDEX