



โรงพยาบาลพรานด่านซ้าย

168 ม.3 ต.ด่านซ้าย อ.ด่านซ้าย จ.เลย
42120

HN : 00016120

Name : นางวราภรณ์ เสนาบุษ
Age : 01-01-1968 (57 ปี)

AN :

Gender: Female
Location :

โครงการคัดกรองมะเร็งลำไส้
(Colonoscopy Screening)

Operation Date : 14-01-2568 10:38:06
Treatment Coverage :

Screening Report (Colonoscopy)

ENDOSCOPIST

พญ.ดร.ณทิตพย์ อยู่จำ

ASSISTANTS

N/A

ATTENDENT

PATIENT IN: 10:38:06

OPERATION TIME : 10:38:06 - 10:57:42 (19 Minutes)

WITHDRAWAL TIME : - 10:57:42 (657 Minutes)

INSERTION TIME : 10:38:06 - 00000000 (638 Minutes)

PLACE :

ENDOSCOPE USED : GIF-1100-OR01 SN 2201520
[GIF-1100]

BRIEF HISTORY : CRC screening FOBT+

INDICATION : CRC screening

ANESTHESIA : IV sedation

MEDICATION : N/A

PRE-DIAGNOSTIC : CRC screening FOBT+

BOWEL PREPARATION : Good

TECHNIQUE : None

FINDINGS:

Anal canal:	Internal hemorrhoid gr. I
Rectum:	Normal
Sigmoid Colon:	Normal
Descending Colon:	Normal
Splenic flexure:	Normal
Transverse Colon:	Normal
Hepatic flexure:	Normal
Ascending Colon:	Pedunculated polyp 5 mm
Appendiceal Orifice:	Normal
Cecum:	Normal
Terminal ileum:	Normal

POST-DIAGNOSTIC

K635 Colonic polyp

PROCEDURE

4542 Polypectomy

COMPLICATION : No Immediate Complication

ESTIMATED BLOOD LOSS : minimal ml.

BLOOD TRANSFUSION : N/A

PLAN : N/A



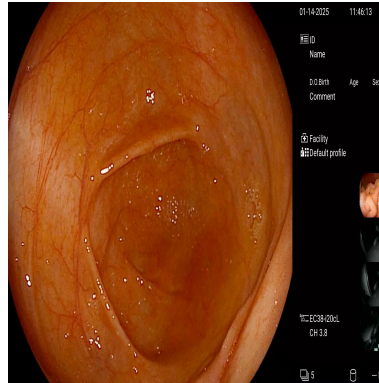

[1]Cecum



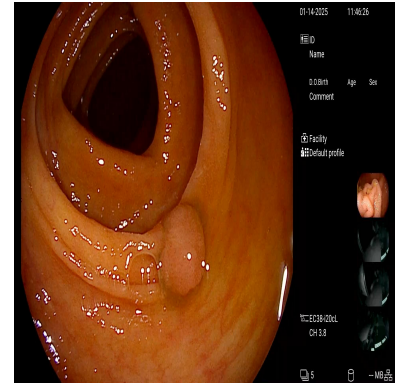

[2]Ascending Colon
70 cm from IC



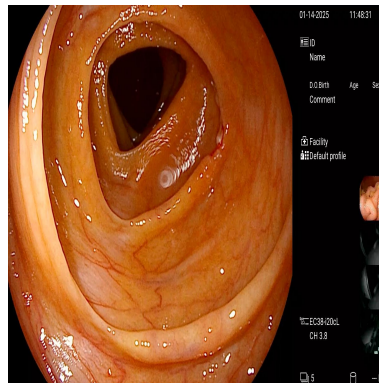

[3]Ascending Colon
post cold snare polypectomy



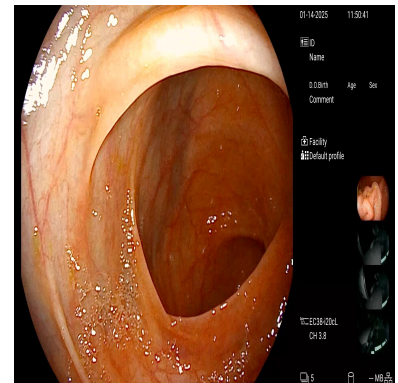

[4]Hepatic flexure



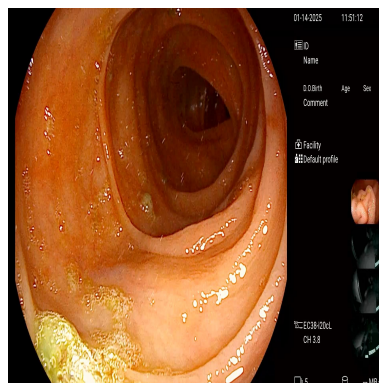

[5]Transverse Colon



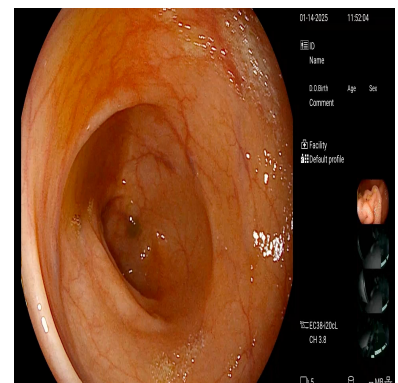

[6]Descending Colon



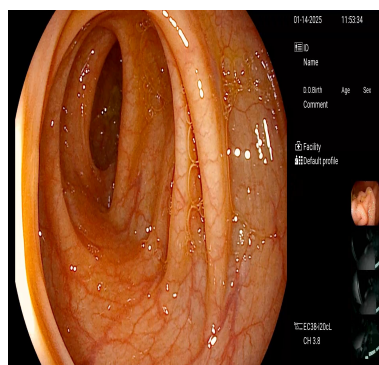

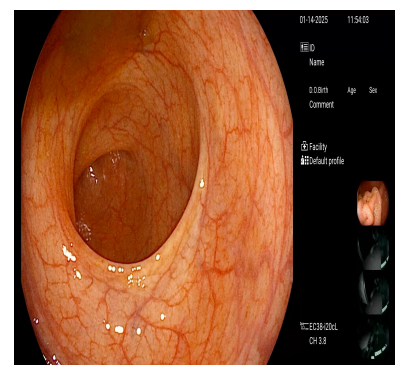

Signature _____ พญ.ดร.ณทิตพย์ อยู่จำ

umReported by EndoINDEX



โรงพยาบาลสุราษฎร์ธานี

168 ม.3 ต.ด่านซ้าย อ.ด่านซ้าย จ.เลย
42120

HN : 00016120

Name : นางวราภรณ์ เสนาบุษ

Age : 01-01-1968 (57 ปี)

Operation Date : 14-01-2568 10:38:06

Treatment Coverage :

AN :

Gender: Female

Location :

โครงการคัดกรองมะเร็งลำไส้
(Colonoscopy Screening)

Screening Report (Colonoscopy)



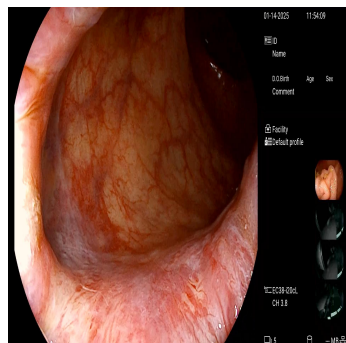

[9] Anal canal

Signature _____ พญ.ดร.ณทิตย อภัย

Reported by EndoINDEX