โรงพยาบาลยุพราชด่านซ้าย
168 ม.3 ต.ด่านซ้าย อ.ด่านซ้าย จ.เลย 42120

HN : 00016370
Name : นางสุวรรณา กาญจนสิน
Age : 01-01-1958 (67 ปี)
Operation Date : 14-01-2568 12:00:09
Treatment Coverage :

AN :
Gender: Female
Location :

โครงการคัดกรองมะเร็งลำไส้
(Colonoscopy Screening)
Screening Report (Colonoscopy)

ENDOSCOPIST
นพ.สามารถ ภูวไพรศิริศาล

ASSISTANTS
N/A

ATTENDENT

PATIENT IN: 12:00:09
OPERATION TIME : 12:00:09 - 12:19:19 (19 Minutes)
WITHDRAWAL TIME : - 12:19:19 (739 Minutes)
INSERTION TIME : 12:00:09 - 00000000 (720 Minutes)
PLACE : Scope 1
ENDOSCOPE USED : GIF-1100-OR01 SN 2201520 [GIF-1100]
BRIEF HISTORY : CRC screening FOBT +
INDICATION : CRC screening Fit Positive
ANESTHESIA : N/A
MEDICATION : Propofol Fentanyl
PRE-DIAGNOSTIC : CRC screening FOBT +
BOWEL PREPARATION : Good
TECHNIQUE : None
FINDINGS:

Anal canal:	Normal
Rectum:	Normal
Sigmoid Colon:	Normal
Descending Colon:	Normal
Splenic flexure:	Normal
Transverse Colon:	Normal
Hepatic flexure:	Normal
Ascending Colon:	Normal
Appendiceal Orifice:	Normal
Cecum:	Normal
Terminal ileum:	Normal

POST-DIAGNOSTIC
Normal Colonoscopy
PROCEDURE
4523 Colonoscopy

COMPLICATION : None Complication
ESTIMATED BLOOD LOSS : N/A
BLOOD TRANSFUSION : N/A
PLAN : N/A

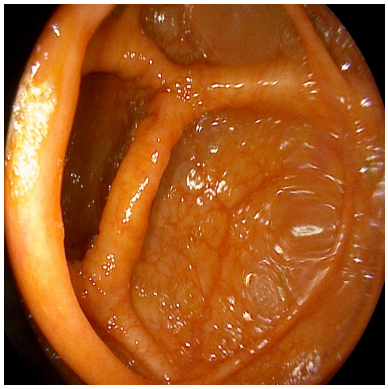
[1]

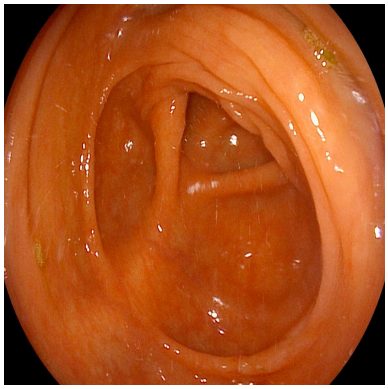
[2]

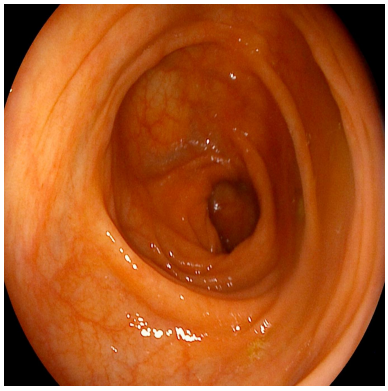
[3]

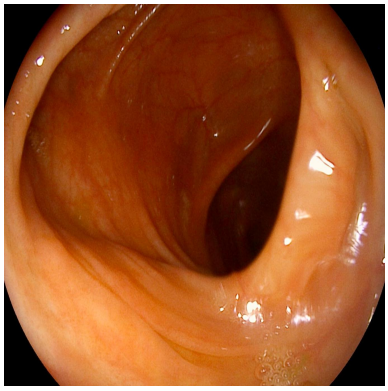
[4]

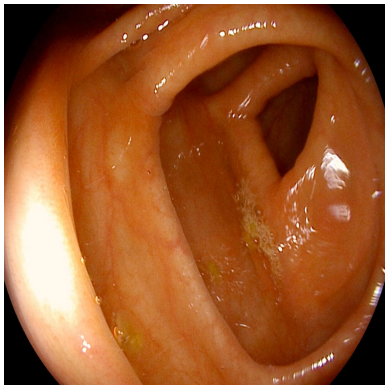
[5]

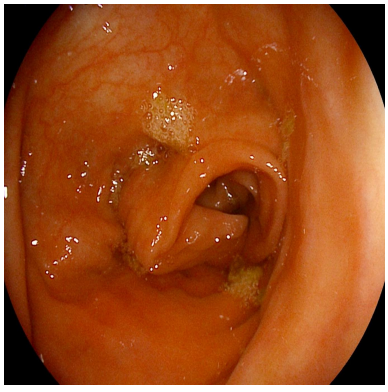
[6]

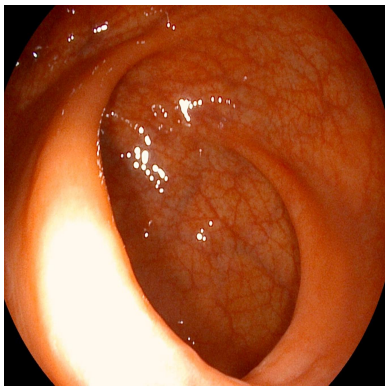
[7]

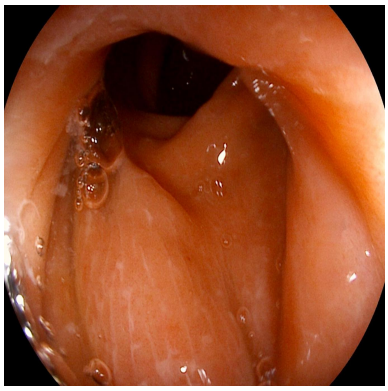
[8]

Signature_____ นพ.สามารถ ภูวไพรศิริศาล

Reported by EndoINDEX