



โรงพยาบาลสุราษฎร์ธานี

168 ม.3 ต.ด่านซ้าย อ.ด่านซ้าย จ.เลย
42120

HN : 00017029

Name : นางเปรมฤดี คำพิมพ์
Age : 01-01-1964 (61 ปี)

AN :

Gender: Female
Location :

โครงการคัดกรองมะเร็งลำไส้
(Colonoscopy Screening)

Operation Date : 14-01-2568 12:26:15
Treatment Coverage :

Screening Report (Colonoscopy)

ENDOSCOPIST

นพ.วรรณรัช รอดชมภู

ASSISTANTS

N/A

ATTENDENT

PATIENT IN: 12:26:15

OPERATION TIME : 12:26:15 - 12:38:58 (12 Minutes)

WITHDRAWAL TIME : - 12:38:58 (758 Minutes)

INSERTION TIME : 12:26:15 - 00000000 (746 Minutes)

PLACE :

ENDOSCOPE USED : GIF-1100-OR01 SN 2201520 [GIF-1100]

BRIEF HISTORY : Fit test positive

INDICATION : CRC screening
Fit Positive

ANESTHESIA : IV sedation

MEDICATION : N/A

PRE-DIAGNOSTIC : LGIH

BOWEL PREPARATION : Good

TECHNIQUE : None

FINDINGS:

Anal canal:	Normal
Rectum:	Normal
Sigmoid Colon:	Normal
Descending Colon:	Normal
Splenic flexure:	Normal
Transverse Colon:	Diverticulum
Hepatic flexure:	Normal
Ascending Colon:	Normal
Appendiceal Orifice:	Normal
Cecum:	Normal
Terminal ileum:	Normal

POST-DIAGNOSTIC

K573 Diverticulitis/Diverticulosis/Diverticulum
PROCEDURE

4523 Colonoscopy

COMPLICATION : No Immediate Complication

ESTIMATED BLOOD LOSS : N/A

BLOOD TRANSFUSION : N/A

PLAN : N/A



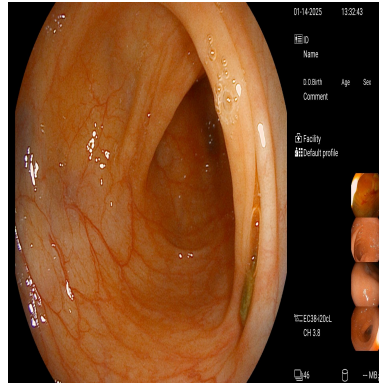

[1]



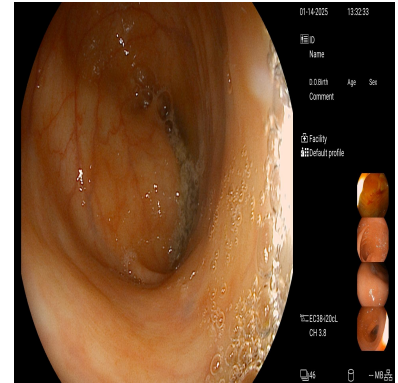

[2]



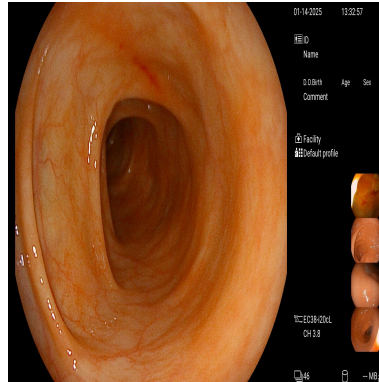

[3]



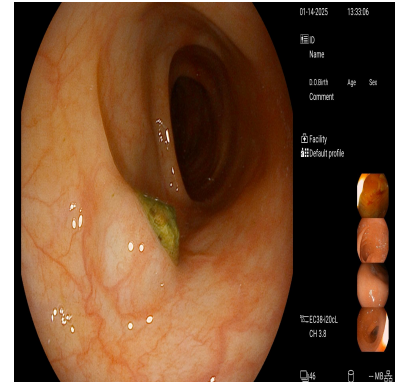

[4]



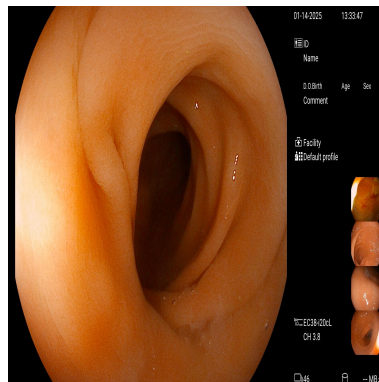

[5]



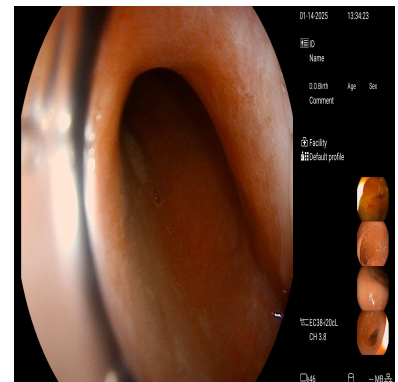

[6]



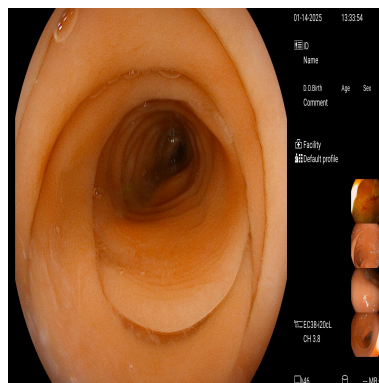

[7]



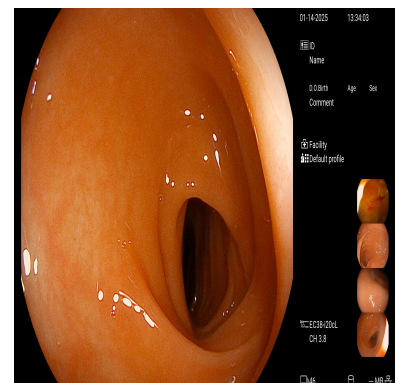

[8]

Signature _____ นพ.วรรณรัช รอดชมภู

Reported by EndoINDEX