



โรงพยาบาลสุราษฎร์ธานี

168 ม.3 ต.ด่านซ้าย อ.ด่านซ้าย จ.เลย
42120

HN : 00022820

Name : นางคำพัน อ่อนอุทัย
Age : 01-01-1956 (69 ปี)

AN :

Gender: Female
Location :

โครงการคัดกรองมะเร็งลำไส้
(Colonoscopy Screening)

Operation Date : 14-01-2568 12:43:41
Treatment Coverage :

Screening Report (Colonoscopy)

ENDOSCOPIST

พญ.ดรณทิพย์ อยู่จำเริญ

ASSISTANTS

N/A

ATTENDENT

PATIENT IN: 12:43:41

OPERATION TIME : 12:43:41 - 12:58:34 (14 Minutes)

WITHDRAWAL TIME : - 12:58:34 (778 Minutes)

INSERTION TIME : 12:43:41 - 00000000 (763 Minutes)

PLACE :

ENDOSCOPE USED : GIF-1100-OR01 SN 2201520 [GIF-1100]

BRIEF HISTORY : CRC screening FOBT +

INDICATION : CRC screening

ANESTHESIA : IV sedation

MEDICATION : N/A

PRE-DIAGNOSTIC : CRC screening FOBT +

BOWEL PREPARATION : Good

TECHNIQUE : None

FINDINGS:

Anal canal:

Normal

Rectum:

Normal

Sigmoid Colon:

Many diverticuli

Descending Colon:

Many diverticuli

Splenic flexure:

Many diverticuli

Transverse Colon:

Many diverticuli

Hepatic flexure:

Many diverticuli

Ascending Colon:

Many diverticuli

Appendiceal Orifice:

Many diverticuli

Cecum:

Many diverticuli

Terminal ileum:

N/A

POST-DIAGNOSTIC

K573 Diverticulitis/Diverticulosis/Diverticulum
PROCEDURE

4523 Colonoscopy

COMPLICATION : No Immediate Complication

ESTIMATED BLOOD LOSS : 0 ml.

BLOOD TRANSFUSION : 0 ml.

PLAN : N/A



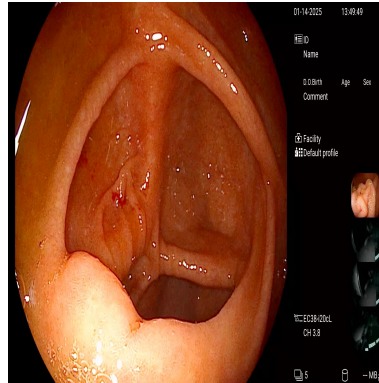

[1]



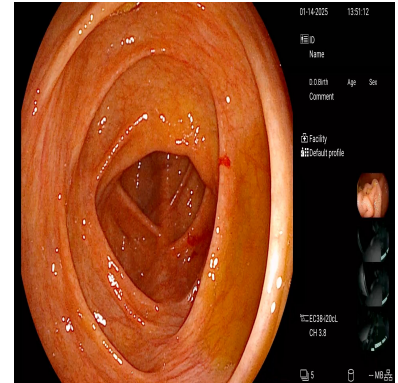

[2]



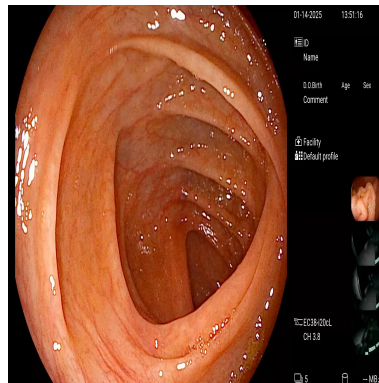

[3]



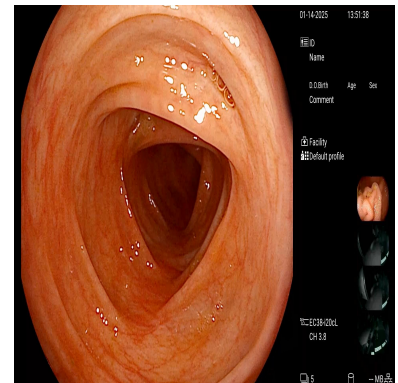

[4]



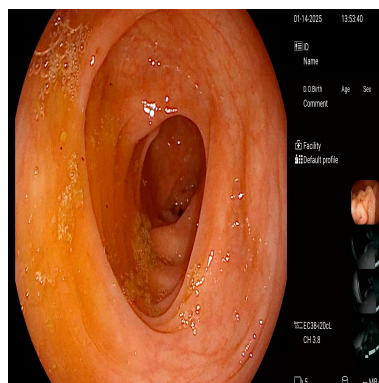

[5]



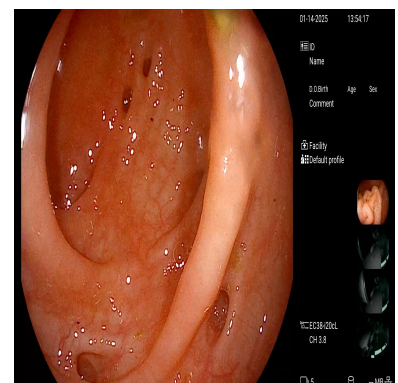

[6]



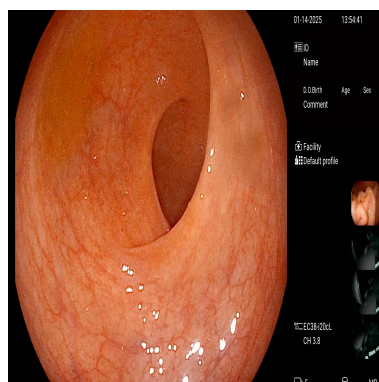

[7]



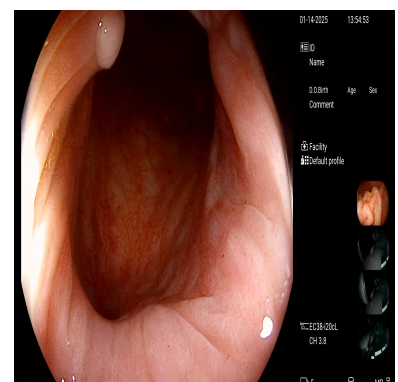

[8]

Signature _____ พญ.ดรณทิพย์ อยู่จำเริญ

Reported by EndoINDEX