



โรงพยาบาลพราหมณ์ดำนชัย

168 ม.3 ต.ด่านชัย อ.ด่านชัย จ.เลย
42120

HN : 00022850

Name : นางอำภา มั่นเข็มทอง
Age : 01-01-1962 (63 ปี)

AN :

Gender: Female
Location :

โครงการคัดกรองมะเร็งลำไส้
(Colonoscopy Screening)

Operation Date : 14-01-2568 11:49:40
Treatment Coverage :

Screening Report (Colonoscopy)

ENDOSCOPIST

แพทย์นัดหมาย -

ASSISTANTS

N/A

ATTENDENT

PATIENT IN: 11:49:40

OPERATION TIME : 11:49:40 - 11:57:20 (7 Minutes)

WITHDRAWAL TIME : - 11:57:20 (717 Minutes)

INSERTION TIME : 11:49:40 - 00000000 (709 Minutes)

PLACE :

ENDOSCOPE USED : GIF-1100-OR01 SN 2201520
[GIF-1100]

BRIEF HISTORY : CRC screening FOBT +

INDICATION : CRC screening
Fit Positive

ANESTHESIA : IV sedation

MEDICATION : Propofol
Fentanyl

PRE-DIAGNOSTIC : CRC screening FOBT +

BOWEL PREPARATION : Excellent

TECHNIQUE : None

FINDINGS:

Anal canal:	Internal Hemorrhoid
Rectum:	Normal
Sigmoid Colon:	Normal
Descending Colon:	Normal
Splenic flexure:	Normal
Transverse Colon:	Normal
Hepatic flexure:	Normal
Ascending Colon:	Normal
Appendiceal Orifice:	Normal
Cecum:	Normal
Terminal ileum:	Normal

POST-DIAGNOSTIC

I842 Internal hemorrhoids without
complication

PROCEDURE

4523 Colonoscopy

COMPLICATION : None Complication

ESTIMATED BLOOD LOSS : N/A

BLOOD TRANSFUSION : N/A

PLAN : N/A



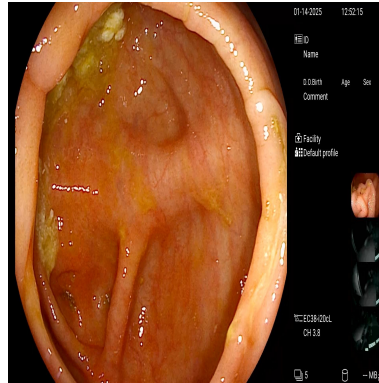

[1]



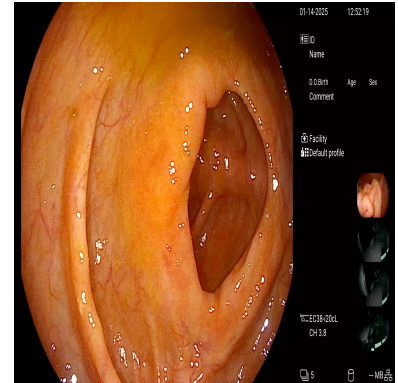

[2]



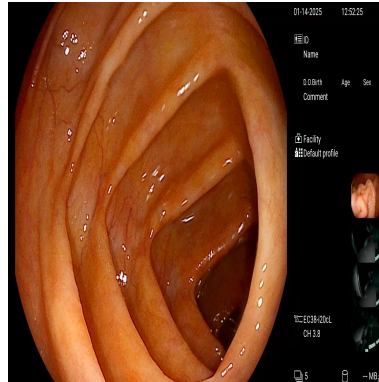

[3]



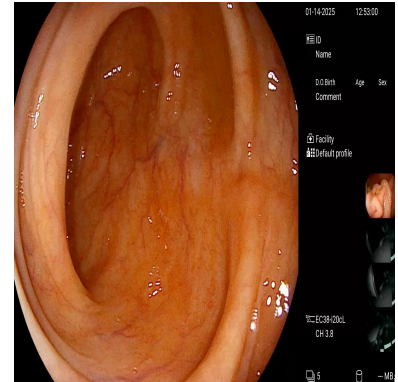

[4]



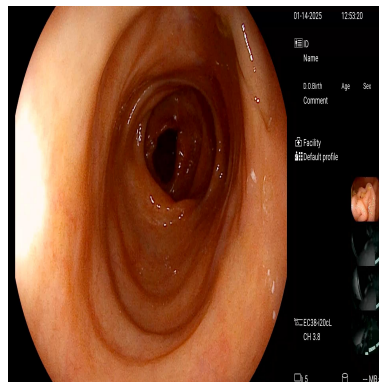

[5]



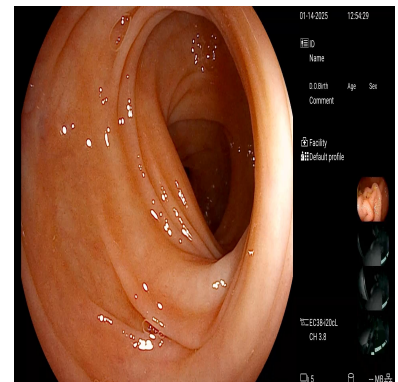

[6]



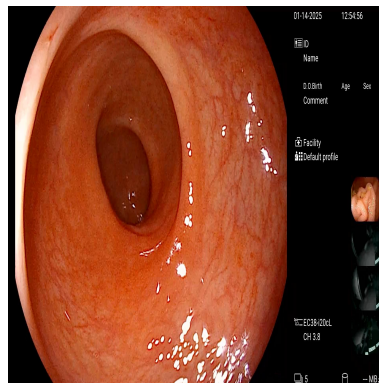

[7]



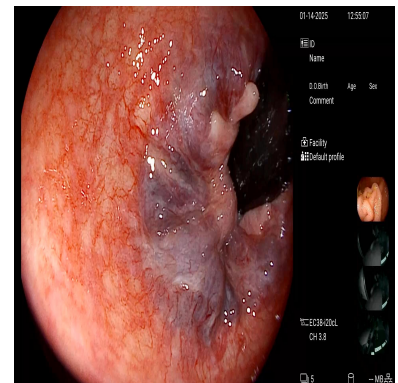

[8]

Signature _____ แพทย์นัดหมาย -

Reported by EndoINDEX