



โรงพยาบาลด่านซ้าย

989/17 ถนนพลจันทร์ แขวงพลจันทร์
เขตบึงกุ่ม กทม. 10230

HN : 00027340

Name : นางอุดม เชื้อบุญมี
Age : 01-01-1967 (58 ปี)

AN :

Gender: Female
Location :

โครงการคัดกรองมะเร็งลำไส้
(Colonoscopy Screening)

Operation Date : 13-01-2568 07:38:58
Treatment Coverage :

Equipment : GIF-1100 GIF-XP180

ENDOSCOPIST

ASSISTANTS

ATTENDENT

อ.สามารถ ภูไพรศิริศา

N/A

PATIENT IN: 07:38:58

OPERATION TIME : 07:38:58 - 07:55:06 (16
Minutes)

WITHDRAWAL TIME : - 07:55:06 (475 Minutes)

INSERTION TIME : 07:38:58 - 00000000 (458
Minutes)

Boston Bowel Prep Score : -

PLACE : Station02

ENDOSCOPE USED : GIF-1100-OR01 SN 2201520
[GIF-1100]

BRIEF HISTORY : CRC screening FOBT +

INDICATION : Fit Positive

ANESTHESIA : IV sedation

MEDICATION : Propofol
Pethidine

PRE-DIAGNOSTIC : CRC screening FOBT +

BOWEL PREPARATION : Excellent

TECHNIQUE : None

FINDINGS:

Anal canal:	Normal
Rectum:	Normal
Sigmoid Colon:	Normal
Descending Colon:	Normal
Splenic flexure:	Normal
Transverse Colon:	Normal
Hepatic flexure:	Normal
Ascending Colon:	Normal
Appendiceal Orifice:	Normal
Cecum:	Normal
Terminal ileum:	Normal

POST-DIAGNOSTIC

Normal Colonoscopy

PROCEDURE

4523 Colonoscopy

COMPLICATION : No Immediate Complication

ESTIMATED BLOOD LOSS : N/A

BLOOD TRANSFUSION : N/A

PLAN : N/A



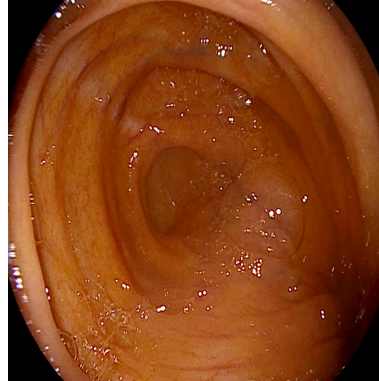

[1]Cecum



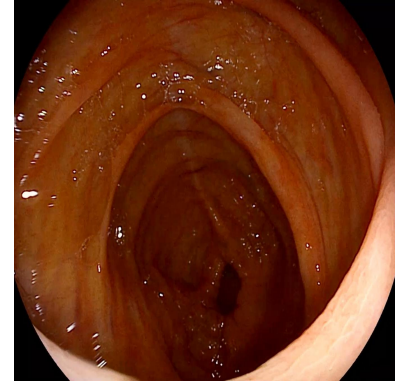

[2]Ascending Colon



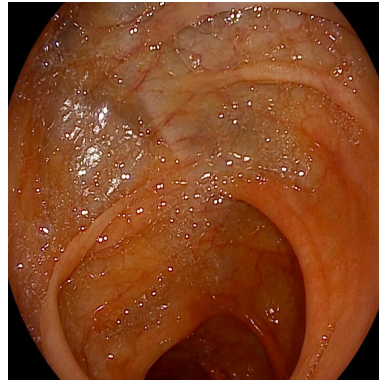

[3]Transverse Colon



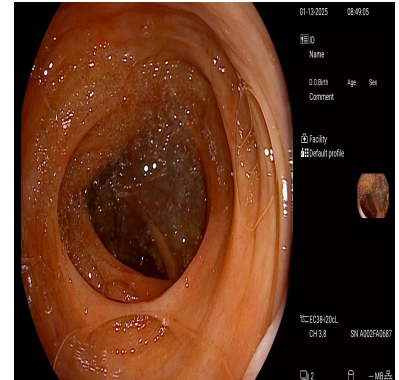

[4]Transverse Colon



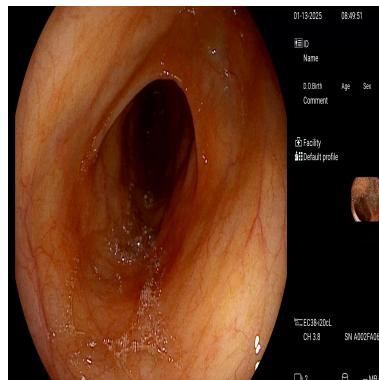

[5]Descending Colon



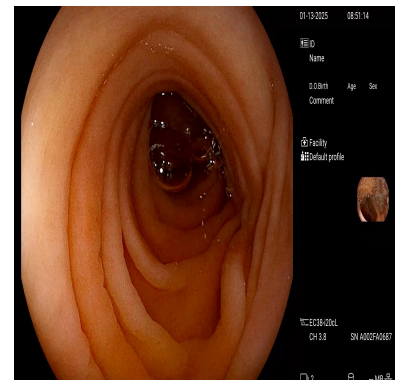

[6]Sigmoid Colon



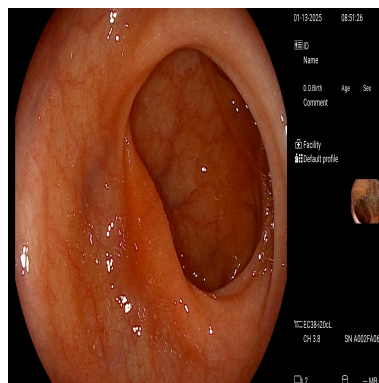

[7]Rectum



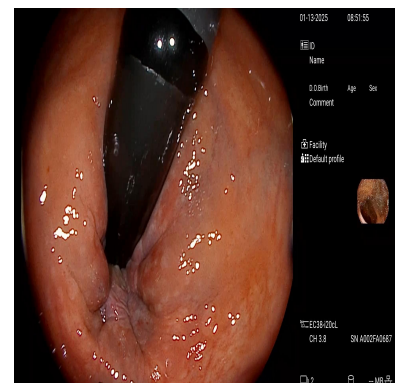

[8]Anal canal

Signature _____ อ.สามารถ ภูไพรศิริศา

Reported by EndoINDEX