



โรงพยาบาลสุราษฎร์ธานี

168 ม.3 ต.ด่านซ้าย อ.ด่านซ้าย จ.เลย
42120

โครงการคัดกรองมะเร็งลำไส้
(Colonoscopy Screening)

Screening Report (Colonoscopy)

HN : 00027340

Name : นางอุดม เชื้อบุญมี
Age : 01-01-1967 (58 ปี)

Operation Date : 13-01-2568 07:38:58

Treatment Coverage :

AN :

Gender: Female

Location :

ENDOSCOPIST

อ.สามารถ ภูวไพโรศิศา

ASSISTANTS

N/A

ATTENDENT

PATIENT IN: 07:38:58

OPERATION TIME : 07:38:58 - 07:55:06 (16
Minutes)

WITHDRAWAL TIME : - 07:55:06 (475 Minutes)

INSERTION TIME : 07:38:58 - 00000000 (458
Minutes)

PLACE : Station02

ENDOSCOPE USED : medica SN 00000 [medica]

BRIEF HISTORY : CRC screening FOBT +

INDICATION : Fit Positive

ANESTHESIA : IV sedation

MEDICATION : Propofol
Pethidine

PRE-DIAGNOSTIC : CRC screening FOBT +

BOWEL PREPARATION : Excellent

TECHNIQUE : None

FINDINGS:

Anal canal:	Normal
Rectum:	Normal
Sigmoid Colon:	Normal
Descending Colon:	Normal
Splenic flexure:	Normal
Transverse Colon:	Normal
Hepatic flexure:	Normal
Ascending Colon:	Normal
Appendiceal Orifice:	Normal
Cecum:	Normal
Terminal ileum:	Normal

POST-DIAGNOSTIC

Normal Colonoscopy

PROCEDURE

4523 Colonoscopy

COMPLICATION : No Immediate Complication

ESTIMATED BLOOD LOSS : N/A

BLOOD TRANSFUSION : N/A

PLAN : N/A



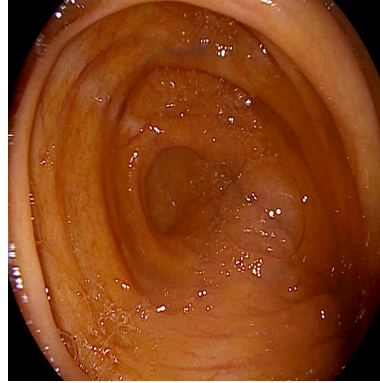

[1]Cecum



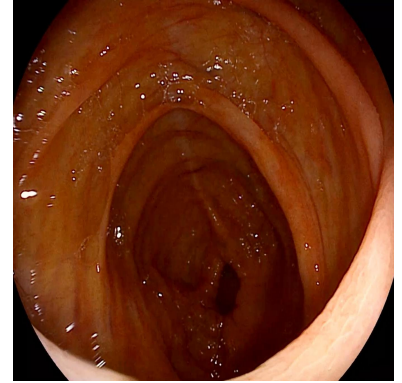

[2]Ascending Colon



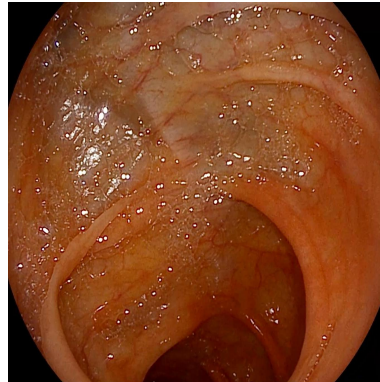

[3]Transverse Colon



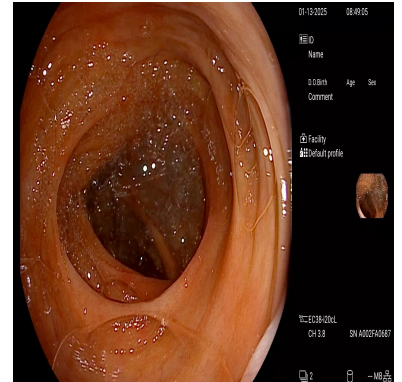

[4]Transverse Colon



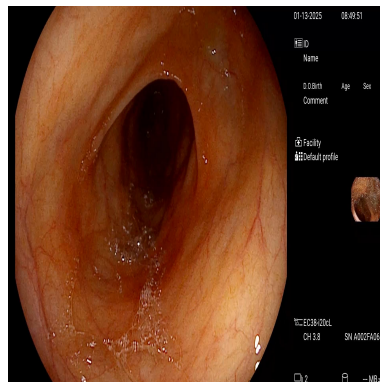

[5]Descending Colon



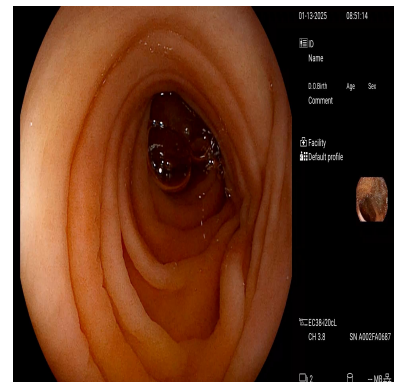

[6]Sigmoid Colon



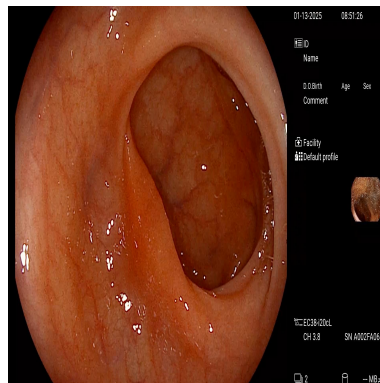

[7]Rectum



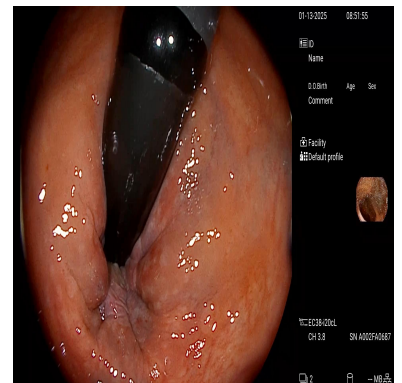

[8]Anal canal

Signature _____ อ.สามารถ ภูวไพโรศิศา

Reported by EndoINDEX