



โรงพยาบาลสุราษฎร์ธานี

168 ม.3 ต.ด่านซ้าย อ.ด่านซ้าย จ.เลย
42120

HN : 00027605

Name : นางมาลินี ศรีพรหม
Age : 01-01-1960 (65 ปี)

AN :

Gender: Female
Location :

โครงการคัดกรองมะเร็งลำไส้
(Colonoscopy Screening)

Operation Date : 14-01-2568 09:21:08
Treatment Coverage :

Screening Report (Colonoscopy)

ENDOSCOPIST

พว.อภัยยุทธ นันทา

ASSISTANTS

N/A

ATTENDENT

PATIENT IN: 09:21:08

OPERATION TIME : 09:21:08 - 09:36:56 (15
Minutes)

WITHDRAWAL TIME : 09:27:53 - 09:36:56 (9
Minutes)

INSERTION TIME : 09:21:08 - 09:27:53 (6 Minutes
)

PLACE :

ENDOSCOPE USED : GIF-1100-OR01 SN 2201520
[GIF-1100]

BRIEF HISTORY :

INDICATION : CRC screening
Fit Positive

ANESTHESIA : N/A

MEDICATION : N/A

BOWEL PREPARATION : None

TECHNIQUE : None

FINDINGS:

Anal canal:	Normal
Rectum:	Normal
Sigmoid Colon:	Normal
Descending Colon:	Normal
Splenic flexure:	Normal
Transverse Colon:	out pouching lesion without sign of infection inflammation
Hepatic flexure:	Normal
Ascending Colon:	Normal
Appendiceal Orifice:	Normal
Cecum:	Normal
Terminal ileum:	Normal

POST-DIAGNOSTIC

K573 Diverticulitis/Diverticulosis/Diverticulum
PROCEDURE

4523 Colonoscopy

COMPLICATION : None Complication

ESTIMATED BLOOD LOSS : N/A

BLOOD TRANSFUSION : N/A

PLAN : N/A



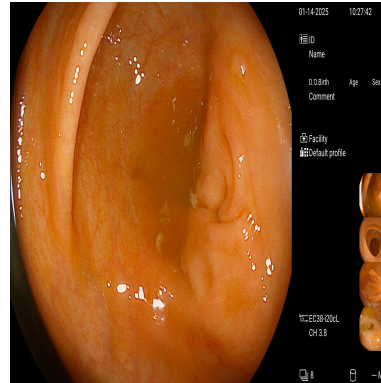

[1]



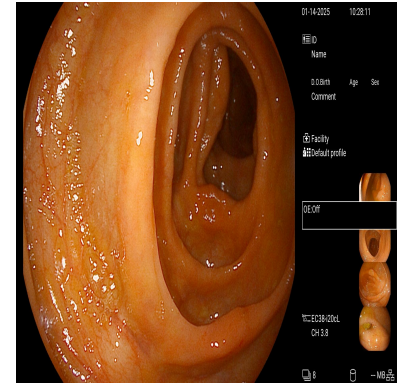

[2]



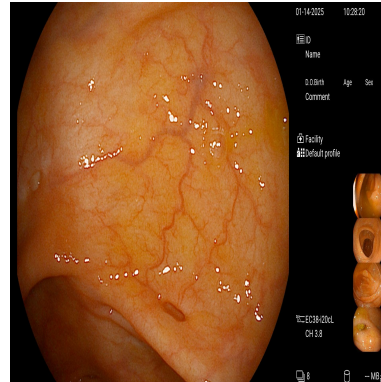

[3]



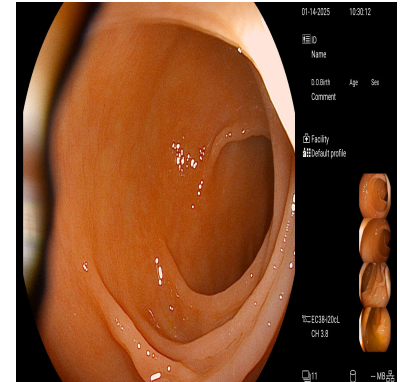

[4]



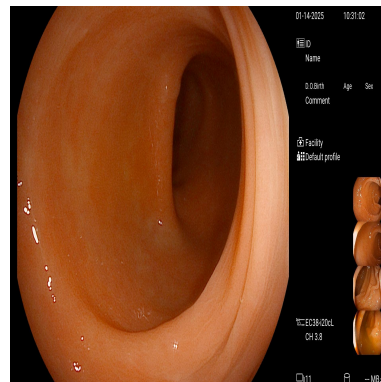

[5]



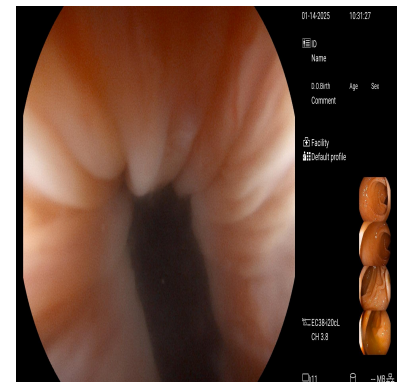

[6]

Signature _____ พว.อภัยยุทธ นันทา

Reported by EndoINDEX