



โรงพยาบาลสุราษฎร์ธานี

168 ม.3 ต.ด่านซ้าย อ.ด่านซ้าย จ.เลย
42120

HN : 00028252

Name : นางสาวห้วง วิสาระพันธ์
Age : 01-01-1966 (59 ปี)

AN :

Gender: Female
Location :

โครงการคัดกรองมะเร็งลำไส้
(Colonoscopy Screening)

Operation Date : 14-01-2568 09:41:08
Treatment Coverage :

Screening Report (Colonoscopy)

ENDOSCOPIST

พญ.วันยศิริ สุวรรณพันธ์

ASSISTANTS

N/A

ATTENDENT

PATIENT IN: 09:41:08

OPERATION TIME : 09:41:08 - 10:13:02 (31
Minutes)

WITHDRAWAL TIME : - 10:13:02 (613 Minutes)

INSERTION TIME : 09:41:08 - 00000000 (581
Minutes)

PLACE : Scope 1

ENDOSCOPE USED : GIF-1100-OR01 SN 2201520
[GIF-1100]

BRIEF HISTORY :

INDICATION : CRC screening

ANESTHESIA : IV sedation

MEDICATION : N/A

BOWEL PREPARATION : Good

TECHNIQUE : None

FINDINGS:

Anal canal: Normal

Rectum: Normal

Sigmoid Colon: 25% circumferential mass
at 40 cm from AV

Descending Colon: Normal

Splenic flexure: Normal

Transverse Colon: Normal

Hepatic flexure: Normal

Ascending Colon: Normal

Appendiceal Orifice: Normal

Cecum: Normal

Terminal ileum: Normal

POST-DIAGNOSTIC

CA Sigmoid

PROCEDURE

4523 Colonoscopy

4525 Biopsy

Tattoo was done

COMPLICATION : No Immediate Complication

ESTIMATED BLOOD LOSS : N/A

BLOOD TRANSFUSION : N/A

PLAN : N/A



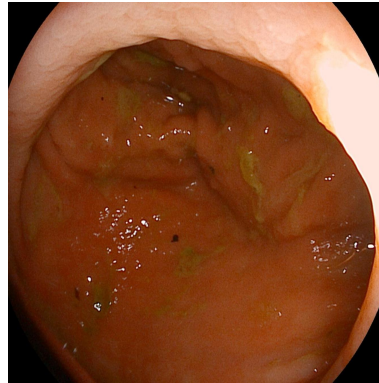

[1]Cecum



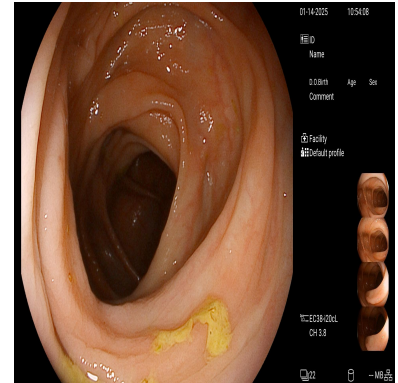

[2]Transverse Colon



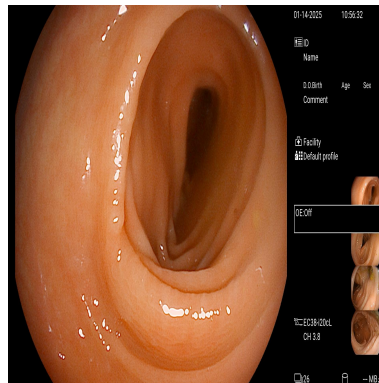

[3]Descending Colon



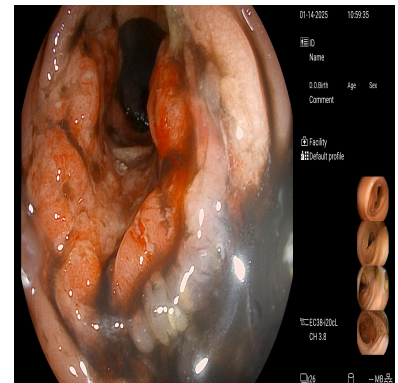

[4]Sigmoid Colon
25% circumferential mass



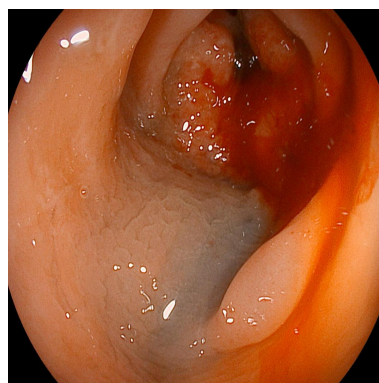

[5]Sigmoid Colon
tattooing



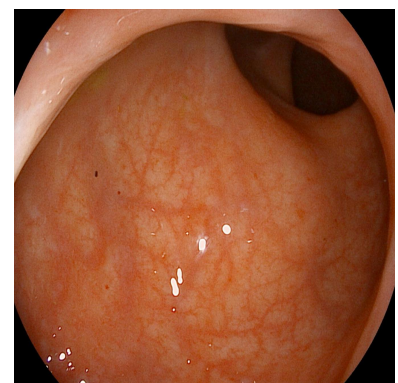

[6]Rectum

Signature _____ พญ.วันยศิริ สุวรรณพันธ์

Reported by EndoINDEX