



โรงพยาบาลพรชด้านซ้าย

168 ม.3 ต.ด่านซ้าย อ.ด่านซ้าย จ.เลย
42120

HN : 00029224

Name : นางย่อน คำผาง
Age : 01-01-1963 (62 ปี)

AN :

Gender: Female
Location :

โครงการคัดกรองมะเร็งลำไส้
(Colonoscopy Screening)

Operation Date : 14-01-2568 09:56:58
Treatment Coverage :

Screening Report (Colonoscopy)

ENDOSCOPIST

พญ.ดรณทิพย์ อยู่จำ

ASSISTANTS

N/A

ATTENDENT

PATIENT IN: 09:56:58

OPERATION TIME : 09:56:58 - 10:14:33 (17 Minutes)

WITHDRAWAL TIME : - 10:14:33 (614 Minutes)

INSERTION TIME : 09:56:58 - 00000000 (596 Minutes)

PLACE :

ENDOSCOPE USED : GIF-1100-OR01 SN 2201520
[GIF-1100]

BRIEF HISTORY : CRC screening FOBT+

INDICATION : CRC screening

ANESTHESIA : IV sedation

MEDICATION : N/A

PRE-DIAGNOSTIC : CRC screening FOBT+

BOWEL PREPARATION : Good

TECHNIQUE : None

FINDINGS:

Anal canal:

Normal

Rectum:

Normal

Sigmoid Colon:

Normal

Descending Colon:

Normal

Splenic flexure:

Normal

Transverse Colon:

Polyp 4 mm, NICE II

Hepatic flexure:

Normal

Ascending Colon:

Normal

Appendiceal Orifice:

Normal

Cecum:

Normal

Terminal ileum:

N/A

POST-DIAGNOSTIC

K635 Colonic polyp

PROCEDURE

4542 Polypectomy

Hemoclip 1 pcs.

COMPLICATION : None Complication

ESTIMATED BLOOD LOSS : 1 ml.

BLOOD TRANSFUSION : N/A

PLAN : N/A



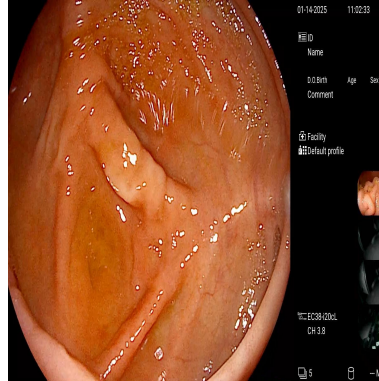

[1]Cecum



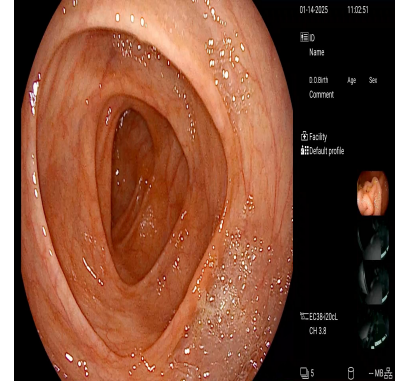

[2]Ascending Colon



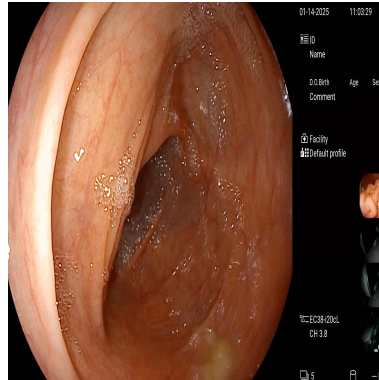

[3]Hepatic flexure



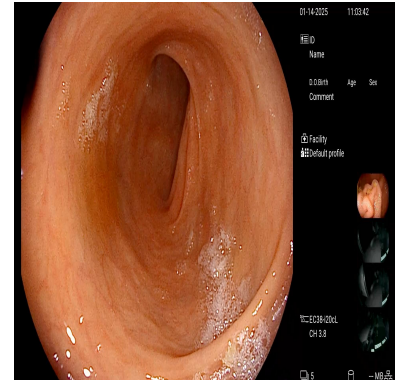

[4]Hepatic flexure



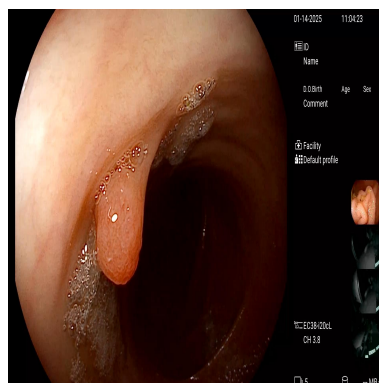

[5]Transverse Colon
Polyp



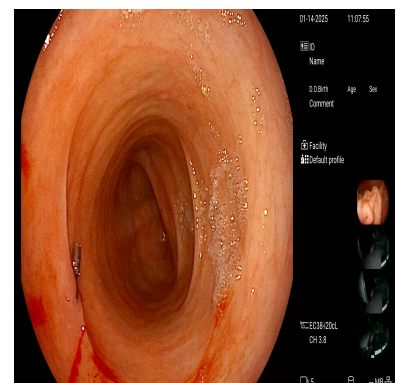

[6]Transverse Colon
Hemoclip 11mm



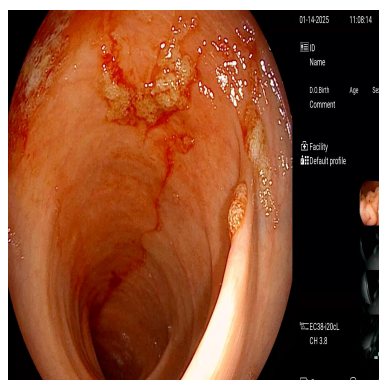

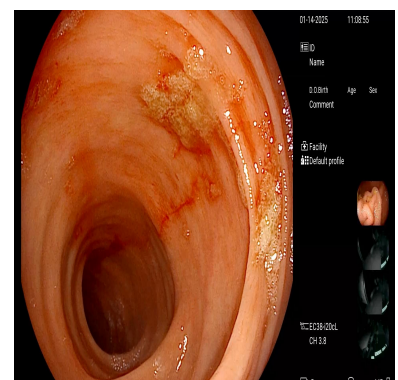

Signature _____ พญ.ดรณทิพย์ อยู่จำ

isverse Colon
Reported by EndoINDEX



โรงพยาบาลสุราษฎร์ธานี

168 ม.3 ต.ด่านซ้าย อ.ด่านซ้าย จ.เลย
42120

HN : 00029224

Name : นางย่อน คำภาพ
Age : 01-01-1963 (62 ปี)

Operation Date : 14-01-2568 09:56:58

Treatment Coverage :

AN :

Gender: Female
Location :

โครงการคัดกรองมะเร็งลำไส้

(Colonoscopy Screening)

Screening Report (Colonoscopy)



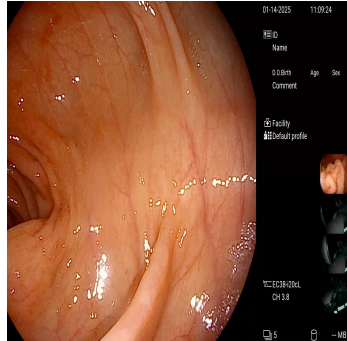

[9] Splenic flexure



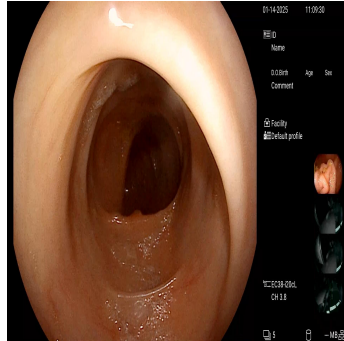

[10] Descending Colon



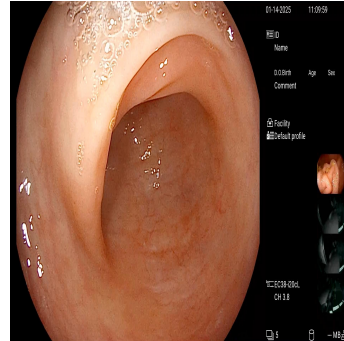

[11] Sigmoid Colon



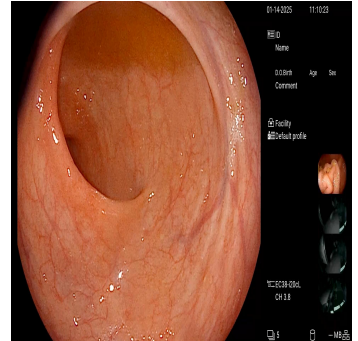

[12] Rectum



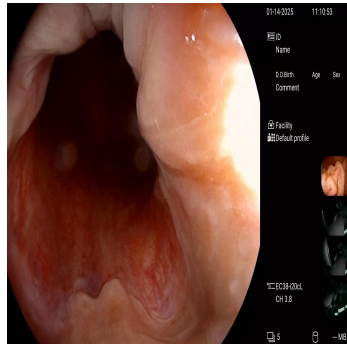

[13] Anal canal

Signature _____ พญ.ดรณทิพย์ อัญญา

Reported by EndoINDEX