



โรงพยาบาลสุราษฎร์ธานี

168 ม.3 ต.ด่านซ้าย อ.ด่านซ้าย จ.เลย
42120

HN : 00032909

Name : นางกมล มี กันร
Age : 01-01-1975 (50 ปี)

AN :

Gender: Female
Location :

โครงการคัดกรองมะเร็งลำไส้
(Colonoscopy Screening)

Operation Date : 13-01-2568 08:48:38
Treatment Coverage :

Screening Report (Colonoscopy)

ENDOSCOPIST

นพ.สามารถ ภูวไพริศรา

ASSISTANTS

N/A

ATTENDENT

PATIENT IN: 08:48:38

OPERATION TIME : 08:48:38 - 09:04:10 (15 Minutes)

WITHDRAWAL TIME : - 09:04:10 (544 Minutes)

INSERTION TIME : 08:48:38 - 00000000 (528 Minutes)

PLACE : Station02

ENDOSCOPE USED : GIF-1100-OR01 SN 2201520 [GIF-1100]

BRIEF HISTORY : CRC screening FOBT +

INDICATION :

ANESTHESIA : IV sedation

MEDICATION : N/A

PRE-DIAGNOSTIC : CRC screening FOBT +

BOWEL PREPARATION : Excellent

TECHNIQUE : None

FINDINGS:

Anal canal: Normal

Rectum: Normal

Sigmoid Colon: Sessile polyp 0.3 cm NICE II at 40 cm from AV --> CSP

Descending Colon: Normal

Splenic flexure: Normal

Transverse Colon: Normal

Hepatic flexure: Normal

Ascending Colon: Normal

Appendiceal Orifice: Normal

Cecum: Normal

Terminal ileum: Normal

POST-DIAGNOSTIC

K635 Colonic polyp

PROCEDURE

4542 Polypectomy

SPECIMEN : polyp at 40 cm from AV 1 Bottle

COMPLICATION : None Complication

ESTIMATED BLOOD LOSS : N/A

BLOOD TRANSFUSION : N/A

PLAN : N/A



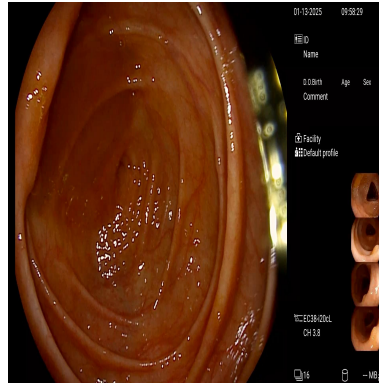

[1]



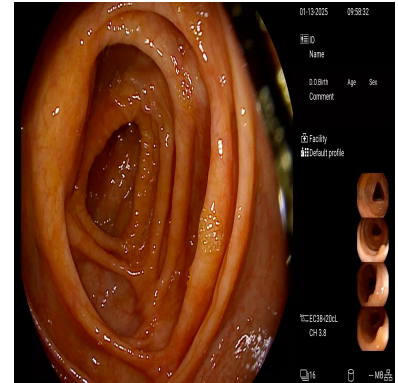

[2]



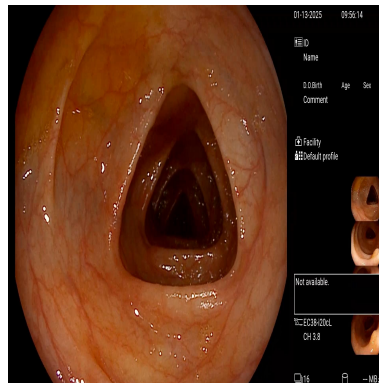

[3]



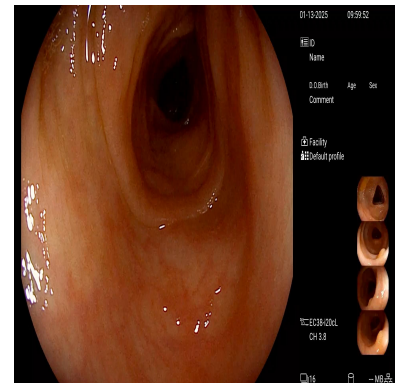

[4]



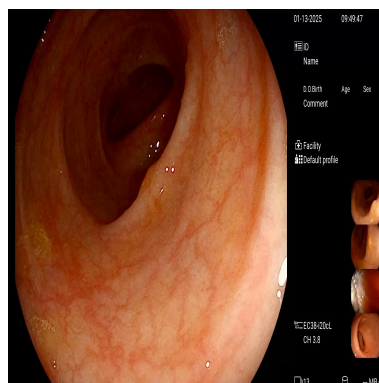

[5]



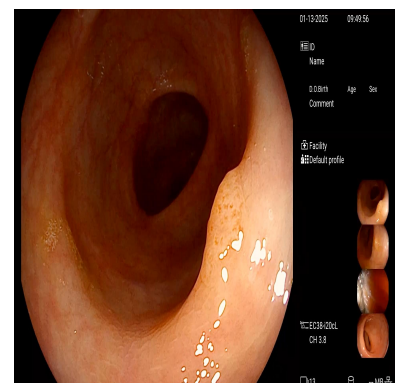

[6]



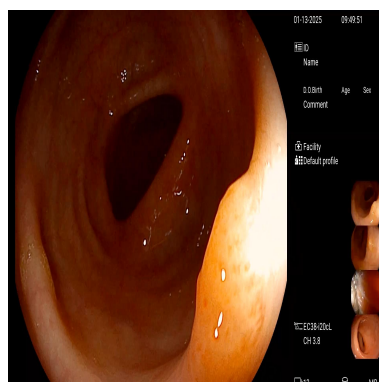

[7]



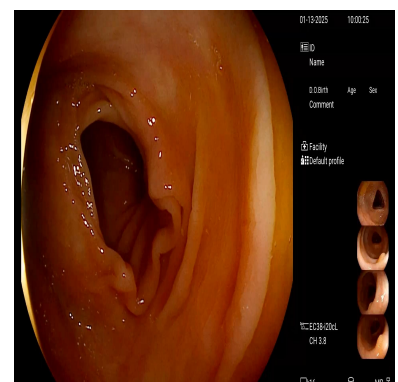

[8]

Signature _____ นพ.สามารถ ภูวไพริศรา

Reported by EndoINDEX



โรงพยาบาลสุราษฎร์ธานี

168 ม.3 ต.ด่านซ้าย อ.ด่านซ้าย จ.เลย
42120

HN : 00032909

Name : นางกมล มี กันธ
Age : 01-01-1975 (50 ปี)

AN :

Gender: Female
Location :

โครงการคัดกรองมะเร็งลำไส้
(Colonoscopy Screening)

Operation Date : 13-01-2568 08:48:38

Treatment Coverage :

Screening Report (Colonoscopy)



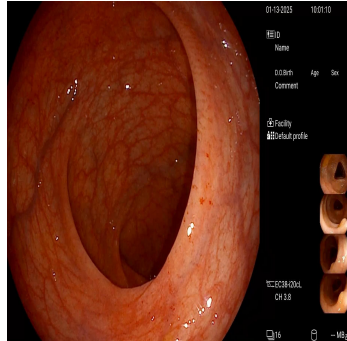

[9]



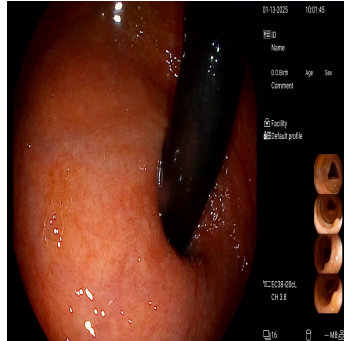

[10]

Signature _____ นว.สามารถ ภูวไพโรศิศา

Reported by EndoINDEX