



โรงพยาบาลสุราษฎร์ธานี

168 ม.3 ต.ด่านซ้าย อ.ด่านซ้าย จ.เลย  
42120

HN : 00038278

Name : นางสาวพิน อุมารังษี  
Age : 01-01-1956 ( 69 ปี )

AN :

Gender: Female  
Location :

โครงการคัดกรองมะเร็งลำไส้

(Colonoscopy Screening)

Screening Report (Colonoscopy)

Operation Date : 14-01-2568 08:22:08

Treatment Coverage :

#### ENDOSCOPIST

นพ.สามารถ ภูวไพริศรตา

#### ASSISTANTS

N/A

#### ATTENDENT

PATIENT IN: 08:22:08

OPERATION TIME : 08:22:08 - 08:36:22 ( 14  
Minutes )

WITHDRAWAL TIME : - 08:36:22 (516 Minutes)

INSERTION TIME : 08:22:08 - 00000000 ( 502  
Minutes )

PLACE : Scope 1

ENDOSCOPE USED : GIF-1100-OR01 SN 2201520  
[GIF-1100]

BRIEF HISTORY : CRC screening FOBT +

INDICATION : CRC screening  
Fit Positive

ANESTHESIA : IV sedation

MEDICATION : Propofol  
Fentanyl

PRE-DIAGNOSTIC : CRC screening FOBT +

BOWEL PREPARATION : Excellent

TECHNIQUE : None

#### FINDINGS:

|                      |                     |
|----------------------|---------------------|
| Anal canal:          | External hemorrhoid |
| Rectum:              | Normal              |
| Sigmoid Colon:       | Normal              |
| Descending Colon:    | Normal              |
| Splenic flexure:     | Normal              |
| Transverse Colon:    | Normal              |
| Hepatic flexure:     | Normal              |
| Ascending Colon:     | Normal              |
| Appendiceal Orifice: | Normal              |
| Cecum:               | Normal              |
| Terminal ileum:      | Normal              |

#### POST-DIAGNOSTIC

I841 External hemorrhoids without  
complication

#### PROCEDURE

4523 Colonoscopy

COMPLICATION : No Immediate Complication

ESTIMATED BLOOD LOSS : N/A

BLOOD TRANSFUSION : N/A

PLAN : N/A



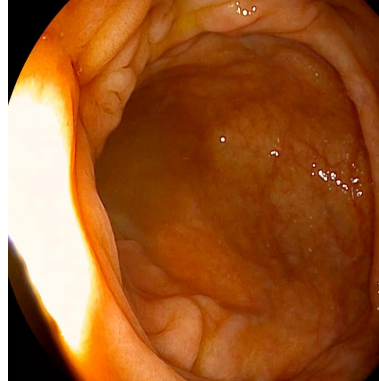

[1]



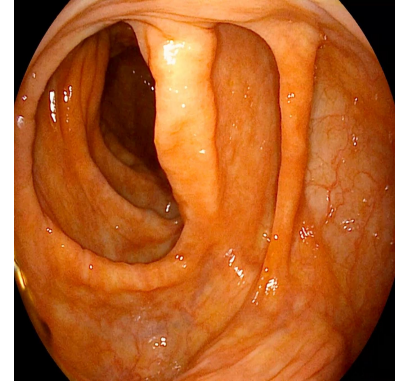

[2]



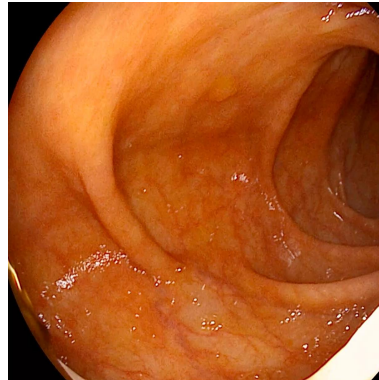

[3]



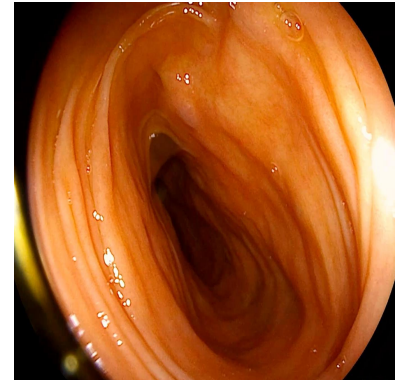

[4]



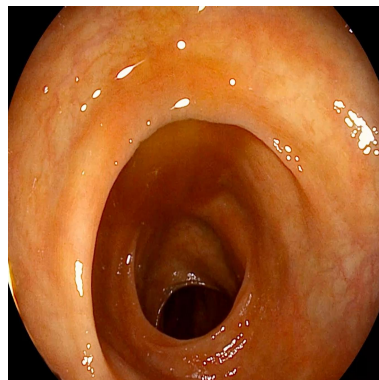

[5]



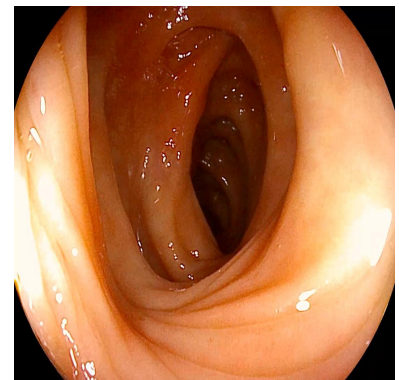

[6]



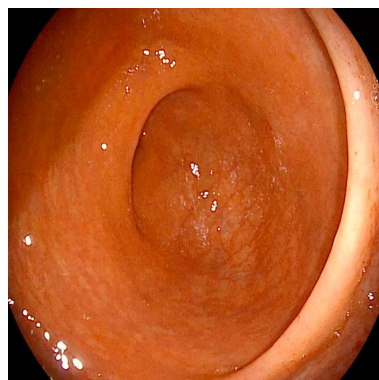

[7]



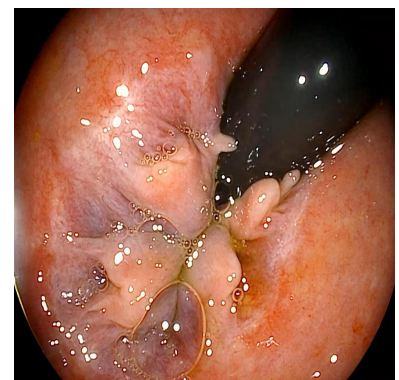

[8]

Signature \_\_\_\_\_ นพ.สามารถ ภูวไพริศรตา

Reported by EndoINDEX