



โรงพยาบาลสุราษฎร์ธานี

168 ม.3 ต.ด่านซ้าย อ.ด่านซ้าย จ.เลย
42120

HN : 00039012

Name : นายมิ่ง แก้วท่า
Age : 01-01-1967 (58 ปี)

Operation Date : 14-01-2568 09:08:19

Treatment Coverage :

AN :

Gender: Male
Location :

โครงการคัดกรองมะเร็งลำไส้
(Colonoscopy Screening)

Screening Report (Colonoscopy)

ENDOSCOPIST

แพทย์นัดหมาย -

ASSISTANTS

N/A

ATTENDENT

PATIENT IN: 09:08:19

OPERATION TIME : 09:08:19 - 09:35:00 (26
Minutes)

WITHDRAWAL TIME : - 09:35:00 (575 Minutes)

INSERTION TIME : 09:08:19 - 00000000 (548
Minutes)

PLACE : Scope 1

ENDOSCOPE USED : GIF-1100-OR01 SN 2201520
[GIF-1100]

BRIEF HISTORY :

INDICATION : CRC screening

ANESTHESIA : IV sedation

MEDICATION : N/A

PRE-DIAGNOSTIC : Positive stool FIT

BOWEL PREPARATION : Excellent

TECHNIQUE : None

FINDINGS:

Anal canal:	Normal
Rectum:	Normal
Sigmoid Colon:	Few diverticula
Descending Colon:	Normal
Splenic flexure:	Normal
Transverse Colon:	Normal
Hepatic flexure:	Normal
Ascending Colon:	Few diverticula
Appendiceal Orifice:	Normal
Cecum:	Normal
Terminal ileum:	Normal

POST-DIAGNOSTIC

K573 Diverticulitis/Diverticulosis/Diverticulum
PROCEDURE

4523 Colonoscopy

COMPLICATION : No Immediate Complication

ESTIMATED BLOOD LOSS : N/A

BLOOD TRANSFUSION : N/A

PLAN : N/A



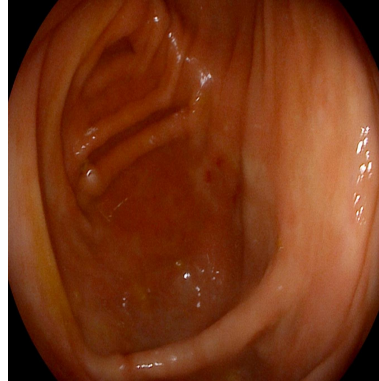

[1]Cecum



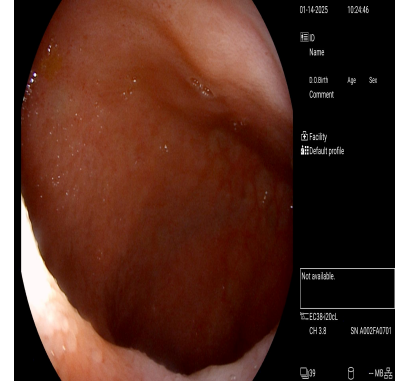

[2]Terminal ileum



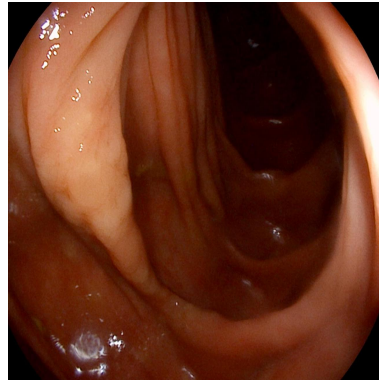

[3]Ascending Colon



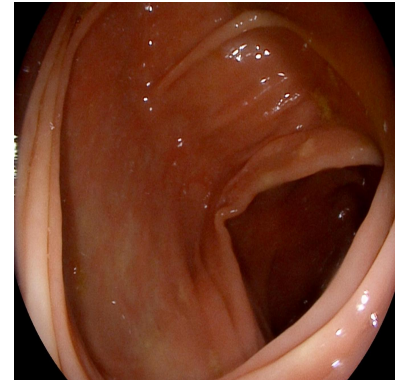

[4]Transverse Colon



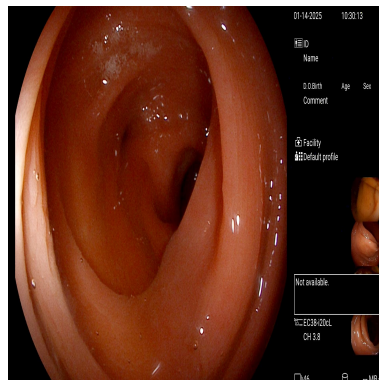

[5]Descending Colon



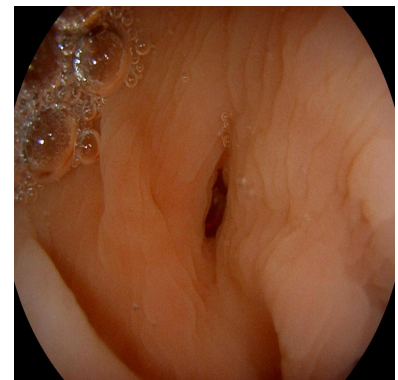

[6]Sigmoid Colon
diverticula



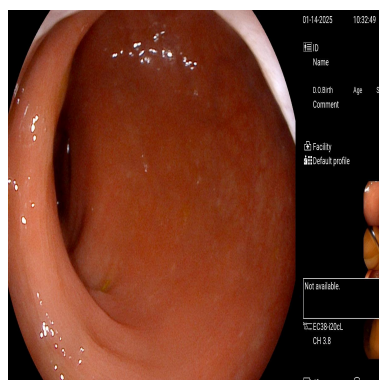

Signature _____ แพทย์นัดหมาย -

Reported by EndoINDEX