



โรงพยาบาลสุพรรณจันทน์

168 ม.3 ต.ด่านซ้าย อ.ด่านซ้าย จ.เลย  
42120

HN : 00043501

Name : นายวรุณ นรพุด  
Age : 01-01-1961 ( 64 ปี )

AN :

Gender: Male  
Location :

โครงการคัดกรองมะเร็งลำไส้  
(Colonoscopy Screening)

Operation Date : 14-01-2568 08:35:23  
Treatment Coverage :

Screening Report (Colonoscopy)

#### ENDOSCOPIST

นพ.ทวี รัตนสุขเอก

#### ASSISTANTS

N/A

#### ATTENDENT

PATIENT IN: 08:35:23

OPERATION TIME : 08:35:23 - 08:42:58 ( 7 Minutes )

WITHDRAWAL TIME : 08:42:35 - 08:42:58 ( 0 Minutes )

INSERTION TIME : 08:35:23 - 08:42:35 ( 7 Minutes )

PLACE : Scope 1

ENDOSCOPE USED : GIF-1100-OR01 SN 2201520  
[GIF-1100]

BRIEF HISTORY : positive FIT

INDICATION : CRC screening

ANESTHESIA : IV sedation

MEDICATION : N/A

PRE-DIAGNOSTIC : Positive FIT

BOWEL PREPARATION : Excellent

TECHNIQUE : None

#### FINDINGS:

|                      |        |
|----------------------|--------|
| Anal canal:          | Normal |
| Rectum:              | Normal |
| Sigmoid Colon:       | Normal |
| Descending Colon:    | Normal |
| Splenic flexure:     | Normal |
| Transverse Colon:    | Normal |
| Hepatic flexure:     | Normal |
| Ascending Colon:     | Normal |
| Appendiceal Orifice: | Normal |
| Cecum:               | Normal |
| Terminal ileum:      | Normal |

#### POST-DIAGNOSTIC

Normal Colonoscopy

#### PROCEDURE

4523 Colonoscopy

COMPLICATION : No Immediate Complication

ESTIMATED BLOOD LOSS : N/A

BLOOD TRANSFUSION : N/A

PLAN : N/A



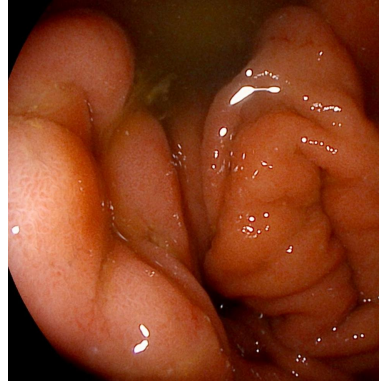

[1]Cecum



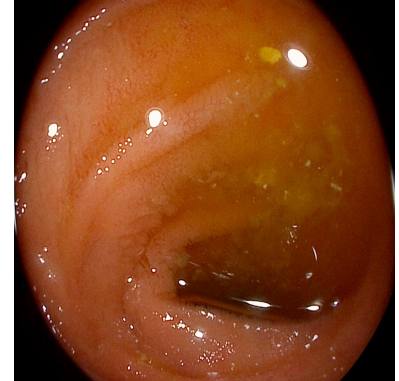

[2]Terminal ileum



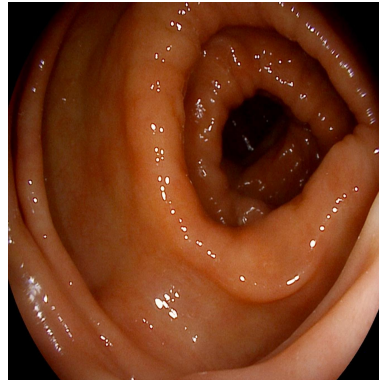

[3]Ascending Colon



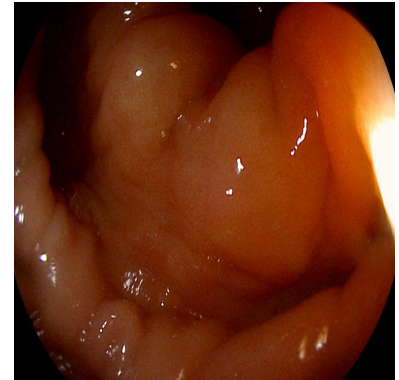

[4]Hepatic flexure



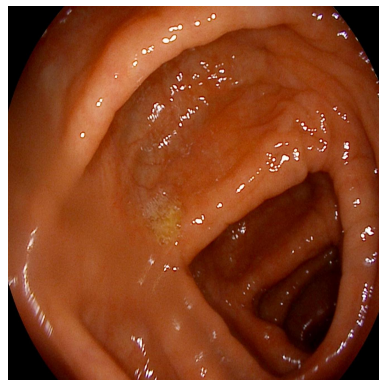

[5]Transverse Colon



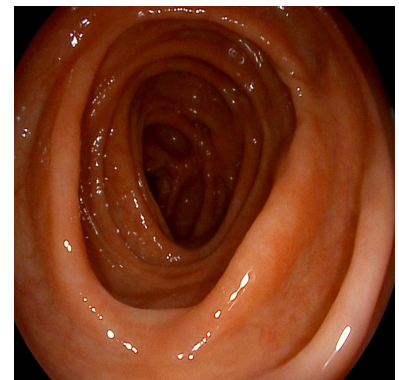

[6]Splenic flexure



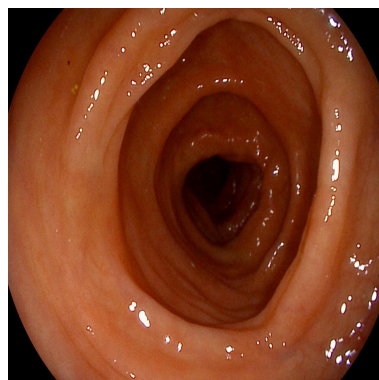

[7]



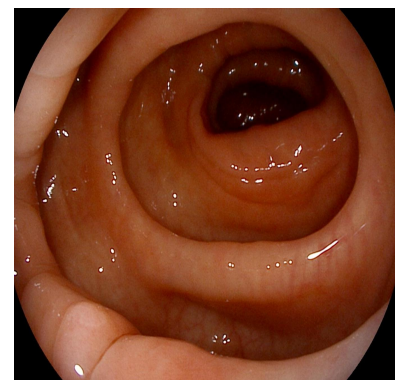

[8]Descending Colon

Signature \_\_\_\_\_ นพ.ทวี รัตนสุขเอก

Reported by EndoINDEX



โรงพยาบาลอุบลราชธานี

168 ม.3 ต.ด่านซ้าย อ.ด่านซ้าย จ.เลย  
42120

HN : 00043501

Name : นายวรุณ ทรงพูน  
Age : 01-01-1961 ( 64 ปี )

AN :

Gender: Male  
Location :

โครงการคัดกรองมะเร็งลำไส้  
(Colonoscopy Screening)

Operation Date : 14-01-2568 08:35:23

Treatment Coverage :

Screening Report (Colonoscopy)



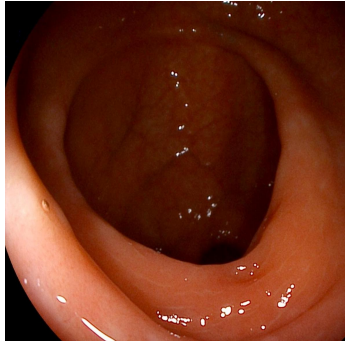

[9] Sigmoid Colon



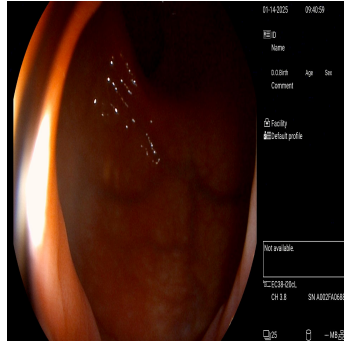

[10] Rectum

Signature \_\_\_\_\_ นพ.ทวี รัตนชอุเอ

Reported by EndoINDEX