



โรงพยาบาลสุพรรณจันทน์

168 ม.3 ต.ด่านซ้าย อ.ด่านซ้าย จ.เลย
42120

HN : 00043501

Name : นายวรุณ นรพุด
Age : 01-01-1961 (64 ปี)

AN :

Gender: Male
Location :

โครงการคัดกรองมะเร็งลำไส้
(Colonoscopy Screening)

Operation Date : 14-01-2568 08:35:23
Treatment Coverage :

Screening Report (Colonoscopy)

ENDOSCOPIST

นพ.ทวี รัตนสุขเอก

ASSISTANTS

N/A

ATTENDENT

PATIENT IN: 08:35:23

OPERATION TIME : 08:35:23 - 08:42:58 (7 Minutes)

WITHDRAWAL TIME : 08:42:35 - 08:42:58 (0 Minutes)

INSERTION TIME : 08:35:23 - 08:42:35 (7 Minutes)

PLACE : Scope 1

ENDOSCOPE USED : GIF-1100-OR01 SN 2201520
[GIF-1100]

BRIEF HISTORY : positive FIT

INDICATION : CRC screening

ANESTHESIA : IV sedation

MEDICATION : N/A

PRE-DIAGNOSTIC : Positive FIT

BOWEL PREPARATION : Excellent

TECHNIQUE : None

FINDINGS:

Anal canal:	Normal
Rectum:	Normal
Sigmoid Colon:	Normal
Descending Colon:	Normal
Splenic flexure:	Normal
Transverse Colon:	Normal
Hepatic flexure:	Normal
Ascending Colon:	Normal
Appendiceal Orifice:	Normal
Cecum:	Normal
Terminal ileum:	Normal

POST-DIAGNOSTIC

Normal Colonoscopy

PROCEDURE

4523 Colonoscopy

COMPLICATION : No Immediate Complication

ESTIMATED BLOOD LOSS : N/A

BLOOD TRANSFUSION : N/A

PLAN : N/A



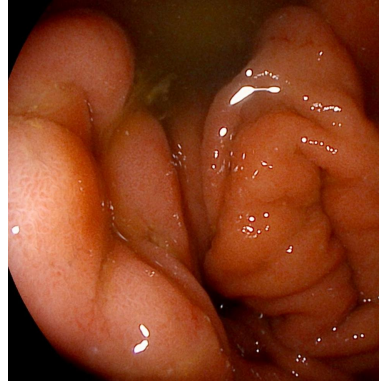

[1]Cecum



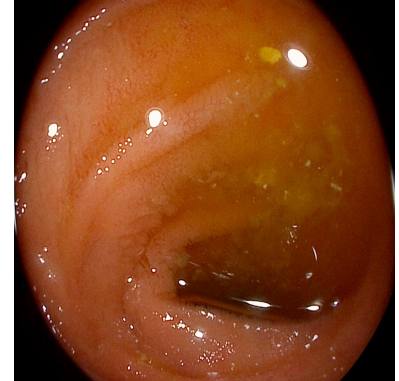

[2]Terminal ileum



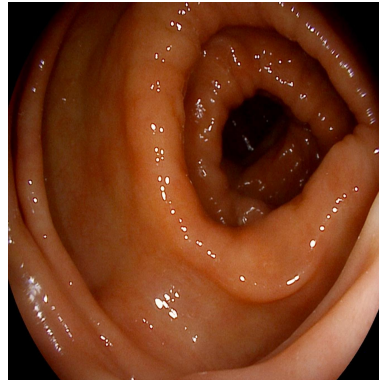

[3]Ascending Colon



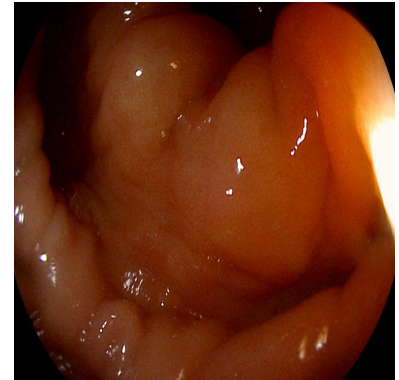

[4]Hepatic flexure



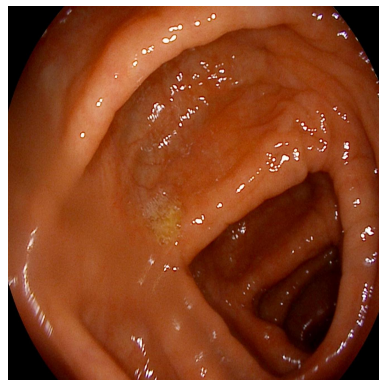

[5]Transverse Colon



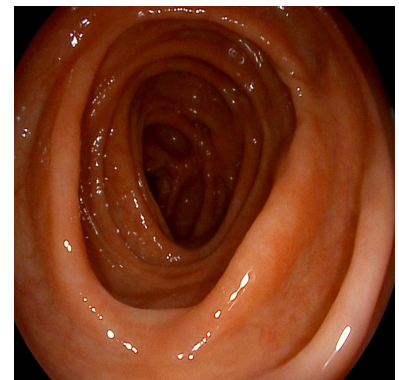

[6]Splenic flexure



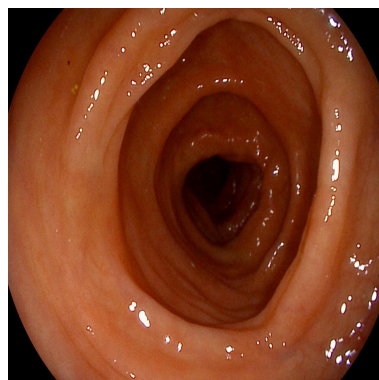

[7]



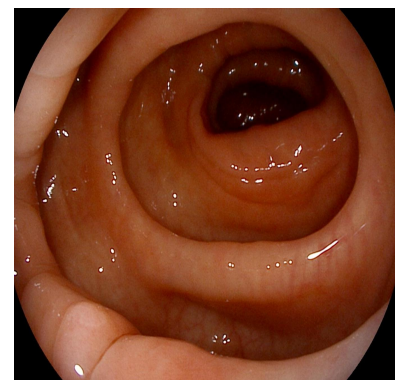

[8]Descending Colon

Signature _____ นพ.ทวี รัตนสุขเอก

Reported by EndoINDEX



โรงพยาบาลราชดำเนินชัย

168 ม.3 ต.ด่านซ้าย อ.ด่านซ้าย จ.เลย
42120

HN : 00043501

Name : นายวรุณ ทรงพูน
Age : 01-01-1961 (64 ปี)

AN :

Gender: Male
Location :

โครงการคัดกรองมะเร็งลำไส้

(Colonoscopy Screening)

Operation Date : 14-01-2568 08:35:23

Treatment Coverage :

Screening Report (Colonoscopy)



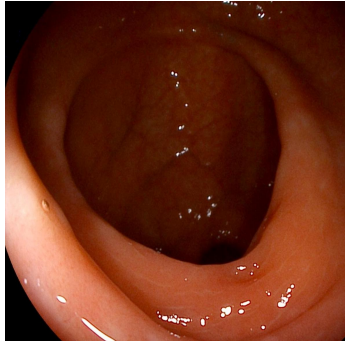

[9] Sigmoid Colon



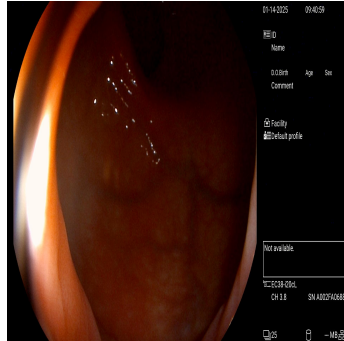

[10] Rectum

Signature _____ นพ.ทวี รัตนชอุเอ

Reported by EndoINDEX