โรงพยาบาลยุพราชด่านซ้าย
168 ม.3 ต.ด่านซ้าย อ.ด่านซ้าย จ.เลย 42120

HN : 00045544
Name : นางสัมฤทธิ์ ตันปลา
Age : 01-01-1962 (63 ปี)
Operation Date : 13-01-2568
Treatment Coverage :

AN :
Gender: Female
Location :

โครงการคัดกรองมะเร็งลำไส้
(Colonoscopy Screening)
Screening Report (Colonoscopy)

ENDOSCOPIST
นพ.อัษฎายุธ นันทา

ASSISTANTS
N/A

ATTENDENT

PATIENT IN: -
OPERATION TIME : -
WITHDRAWAL TIME : -
INSERTION TIME : -
PLACE :
ENDOSCOPE USED : GIF-1100-OR01 SN 2201520 [GIF-1100]
BRIEF HISTORY :
INDICATION : CRC screening
Fit Positive
ANESTHESIA : IV sedation
MEDICATION : N/A
BOWEL PREPARATION : None
TECHNIQUE : None
FINDINGS:

Anal canal:	Normal
Rectum:	sessile polyp 3 mm
Sigmoid Colon:	Normal
Descending Colon:	Normal
Splenic flexure:	Normal
Transverse Colon:	Normal
Hepatic flexure:	Normal
Ascending Colon:	Normal
Appendiceal Orifice:	Normal
Cecum:	Normal
Terminal ileum:	Normal

POST-DIAGNOSTIC
K621 Rectal polyp
PROCEDURE
4523 Colonoscopy
4542 Polypectomy

COMPLICATION : None Complication
ESTIMATED BLOOD LOSS : N/A
BLOOD TRANSFUSION : N/A
PLAN : N/A

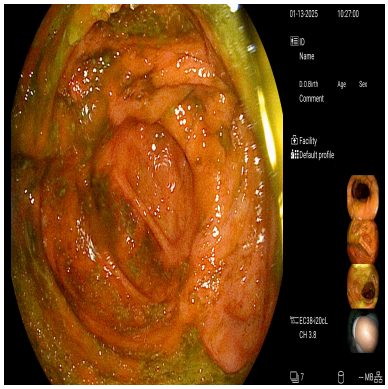
[1]

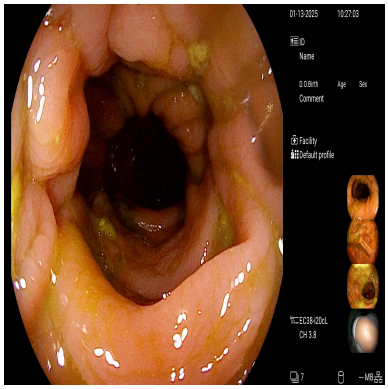
[2]

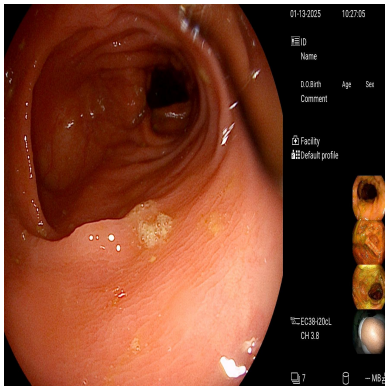
[3]

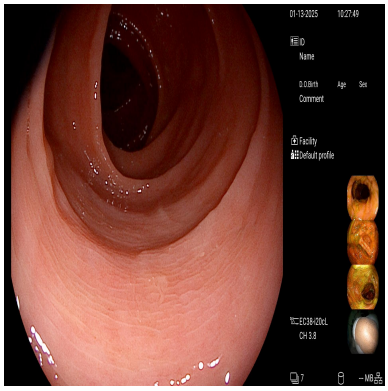
[4]

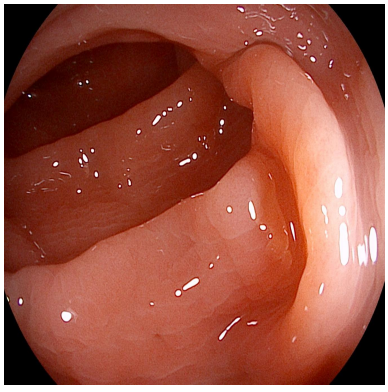
[5]

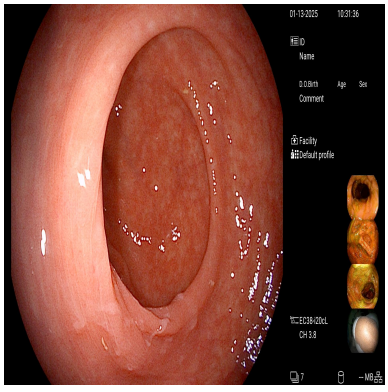
[6]

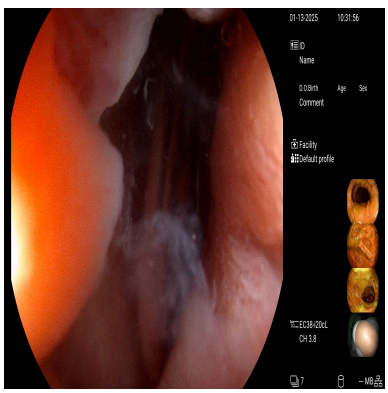
[7]

Signature_____ นพ.อัษฎายุธ นันทา

Reported by EndoINDEX