



โรงพยาบาลสุราษฎร์ธานี

168 ม.3 ต.ด่านซ้าย อ.ด่านซ้าย จ.เลย
42120

HN : 00050622

Name : นางทองหล่อ สุรงษา
Age : 01-01-1966 (59 ปี)

Operation Date : 13-01-2568 11:32:43

Treatment Coverage :

AN :

Gender: Female
Location :

โครงการคัดกรองมะเร็งลำไส้

(Colonoscopy Screening)

Screening Report (Colonoscopy)

ENDOSCOPIST

พญ.จิรวัตร เจียมเจริญ

ASSISTANTS

N/A

ATTENDENT

PATIENT IN: 11:32:43

OPERATION TIME : 11:32:43 - 11:48:45 (16
Minutes)

WITHDRAWAL TIME : - 11:48:45 (708 Minutes)

INSERTION TIME : 11:32:43 - 00000000 (692
Minutes)

PLACE : Station01

ENDOSCOPE USED : GIF-1100-OR01 SN 2201520
[GIF-1100]

BRIEF HISTORY : Screening colorectal cancer

INDICATION : CRC screening

ANESTHESIA : IV sedation

MEDICATION : N/A

PRE-DIAGNOSTIC : Screening colorectal cancer

BOWEL PREPARATION : Excellent

TECHNIQUE : None

FINDINGS:

Anal canal: Combined hemorrhoid with out
complication

Cecum: A sessile polyp NICE 1 size 2 mm >>>
bx was done

POST-DIAGNOSTIC

K635 Colonic polyp

I842 Internal hemorrhoids without
complication

I845 External hemorrhoids with complications

PROCEDURE

4523 Colonoscopy

4542 Polypectomy

COMPLICATION : No Immediate Complication

ESTIMATED BLOOD LOSS : N/A

BLOOD TRANSFUSION : N/A

PLAN : N/A



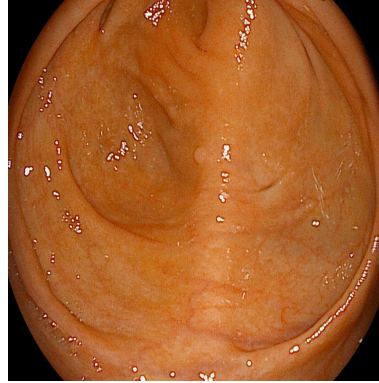

[1]Cecum



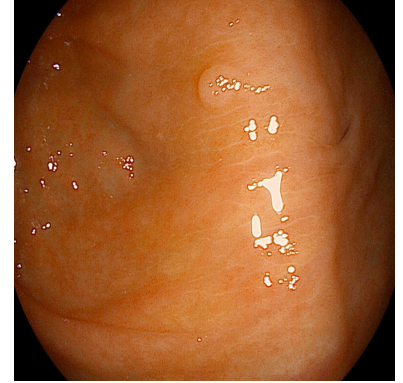

[2]Cecum



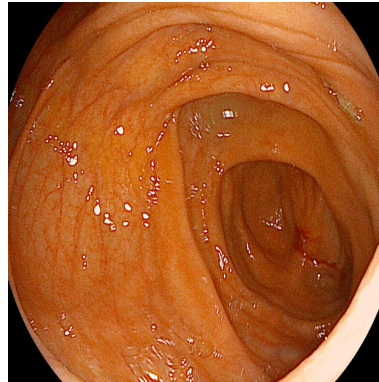

[3]Ascending Colon



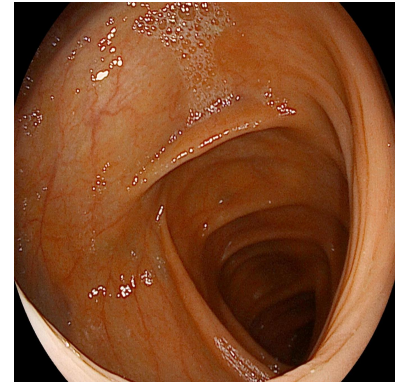

[4]Transverse Colon



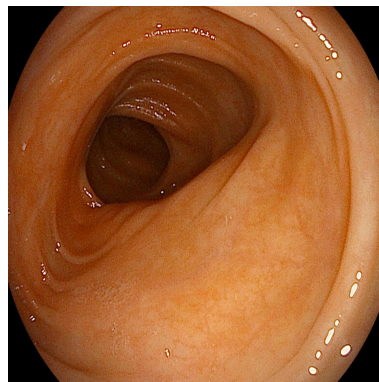

[5]Descending Colon



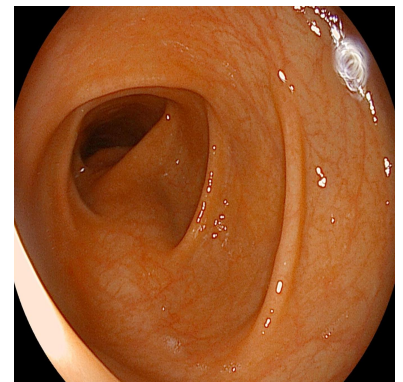

[6]Sigmoid Colon



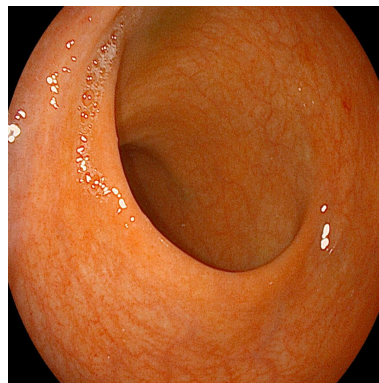

[7]Rectum



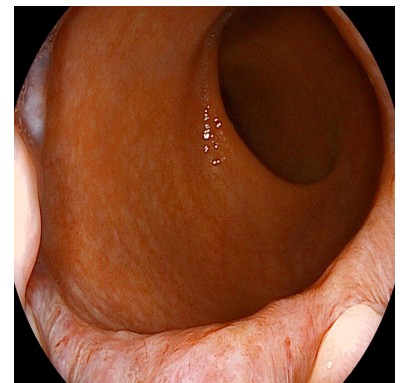

[8]Anal canal

Signature _____ พญ.จิรวัตร เจียมเจริญ

Reported by EndoINDEX