



โรงพยาบาลสุราษฎร์ธานี

168 ม.3 ต.ด่านซ้าย อ.ด่านซ้าย จ.เลย
42120

HN : 00056937

Name : นายแจ่ม มุกทา
Age : 01-01-1960 (65 ปี)

AN :

Gender: Male
Location :

โครงการคัดกรองมะเร็งลำไส้

(Colonoscopy Screening)

Screening Report (Colonoscopy)

Operation Date : 13-01-2568 09:40:15

Treatment Coverage :

ENDOSCOPIST

ASSISTANTS

ATTENDENT

พว.ประวิทย์ พัฒนสุกาญจน์กุล N/A

PATIENT IN: 09:40:15

OPERATION TIME : 09:40:15 - 09:52:05 (11
Minutes)

WITHDRAWAL TIME : - 09:52:05 (592 Minutes)

INSERTION TIME : 09:40:15 - 00000000 (580
Minutes)

PLACE :

ENDOSCOPE USED : GIF-1100-OR01 SN 2201520
[GIF-1100]

BRIEF HISTORY : Screening colonoscopy

INDICATION : Fit Positive

ANESTHESIA : IV sedation

MEDICATION : N/A

PRE-DIAGNOSTIC : GI hemorrhage

BOWEL PREPARATION : None

TECHNIQUE : None

FINDINGS:

Anal canal:

Normal

Rectum:

40% Circumferential
ulceroproliferative tumor
at 2 cm. from AV

Sigmoid Colon:

Normal

Descending Colon:

Normal

Splenic flexure:

Normal

Transverse Colon:

Normal

Hepatic flexure:

Normal

Ascending Colon:

Normal

Appendiceal Orifice:

Normal

Cecum:

Normal

Terminal ileum:

N/A

POST-DIAGNOSTIC

CA lower rectum

PROCEDURE

4525 Biopsy

COMPLICATION : No Immediate Complication

ESTIMATED BLOOD LOSS : N/A

BLOOD TRANSFUSION : N/A

PLAN : N/A



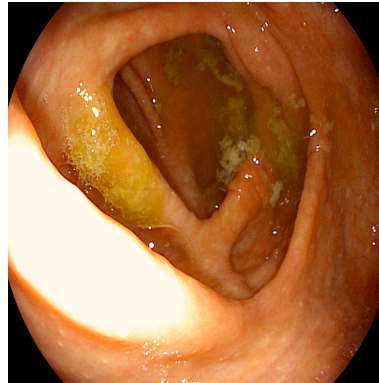

[1]Cecum



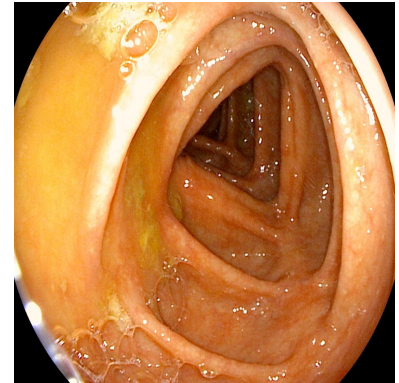

[2]Ascending Colon



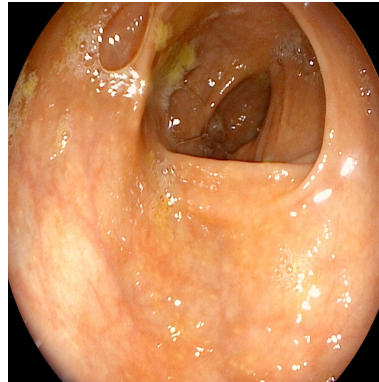

[3]Transverse Colon



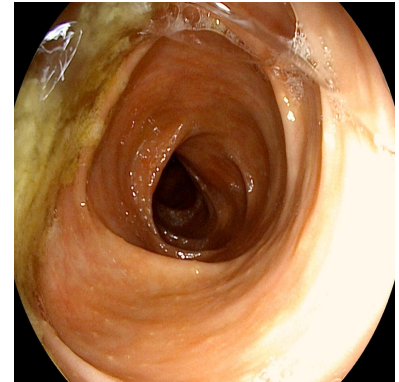

[4]Transverse Colon



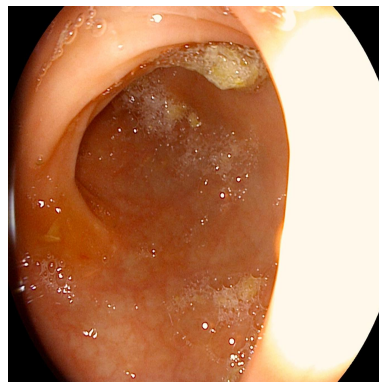

[5]Descending Colon



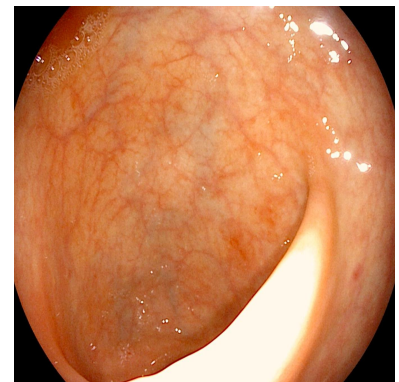

[6]Sigmoid Colon



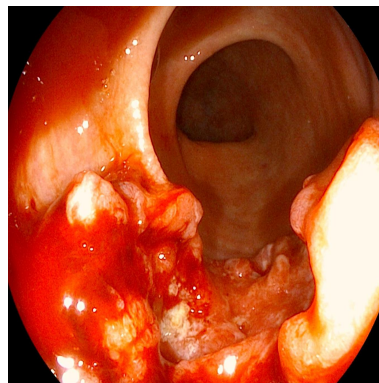

[7]Rectum



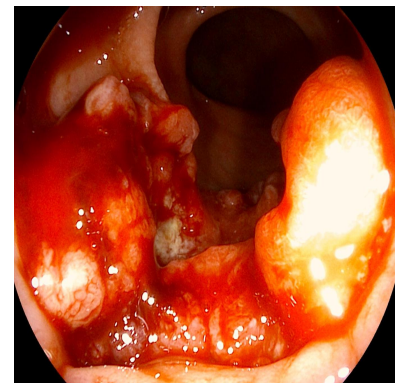

[8]Rectum

Signature _____ พว.ประวิทย์ พัฒนสุกาญจน์กุล

Reported by EndoINDEX