



โรงพยาบาลพรานด่านซ้าย

168 ม.3 ต.ด่านซ้าย อ.ด่านซ้าย จ.เลย
42120

HN : 00064508

Name : นางวิไลย ไสประดิษฐ์
Age : 01-01-2025 (0 ปี)

AN :

Gender: Female
Location :

โครงการคัดกรองมะเร็งลำไส้
(Colonoscopy Screening)

Operation Date : 13-01-2568 08:07:20
Treatment Coverage :

ENDOSCOPIST

ASSISTANTS

ATTENDENT

แพทย์นัดหมาย -

N/A

PATIENT IN: 08:07:20

OPERATION TIME : 08:07:20 - 08:12:32 (5 Minutes)

WITHDRAWAL TIME : - 08:12:32 (492 Minutes)

INSERTION TIME : 08:07:20 - 00000000 (487 Minutes)

PLACE : Station02

ENDOSCOPE USED : GIF-1100-OR01 SN 2201520
[GIF-1100]

BRIEF HISTORY : CRC screening FOBT +

INDICATION : Fit Positive

ANESTHESIA : IV sedation

MEDICATION : Propofol

Pethidine

PRE-DIAGNOSTIC : CRC screening FOBT +

BOWEL PREPARATION : Excellent

TECHNIQUE : None

FINDINGS:

Anal canal:	Hemorrhoid
Rectum:	Normal
Sigmoid Colon:	Normal
Descending Colon:	Normal
Splenic flexure:	Normal
Transverse Colon:	Normal
Hepatic flexure:	Normal
Ascending Colon:	Normal
Appendiceal Orifice:	Normal
Cecum:	Normal
Terminal ileum:	Normal

POST-DIAGNOSTIC

I842 Internal hemorrhoids without
complication

PROCEDURE

4523 Colonoscopy

COMPLICATION : No Immediate Complication

ESTIMATED BLOOD LOSS : N/A

BLOOD TRANSFUSION : N/A

PLAN : N/A



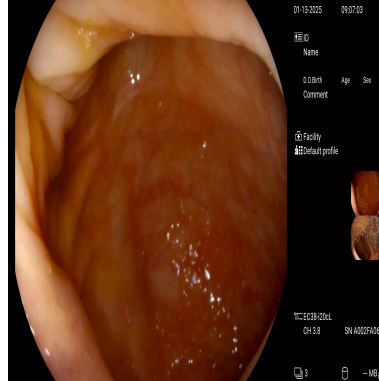

[1]



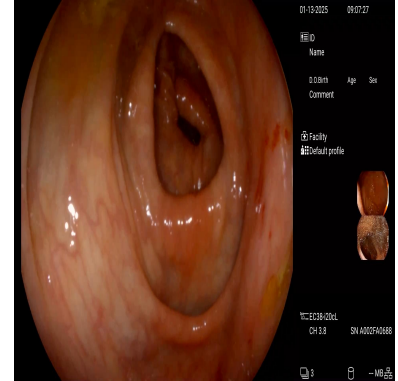

[2]



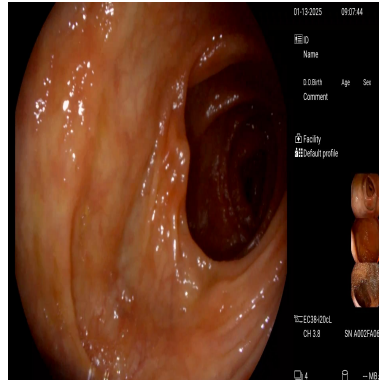

[3]



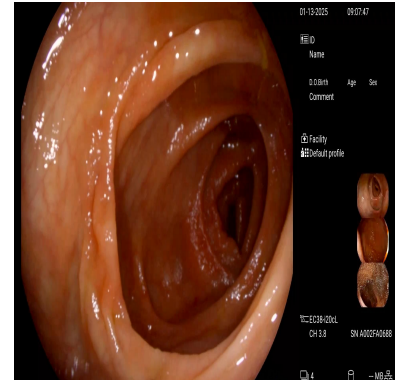

[4]



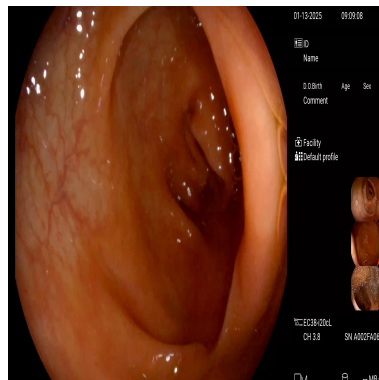

[5]



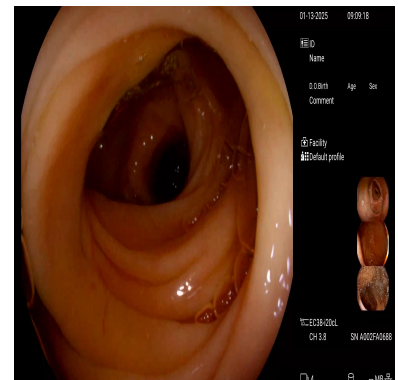

[6]



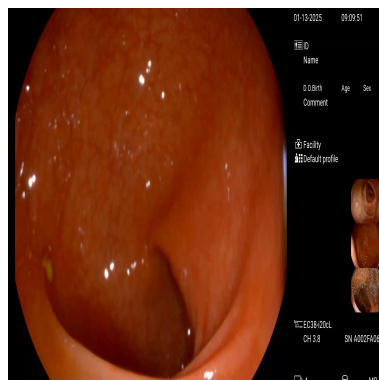

[7]



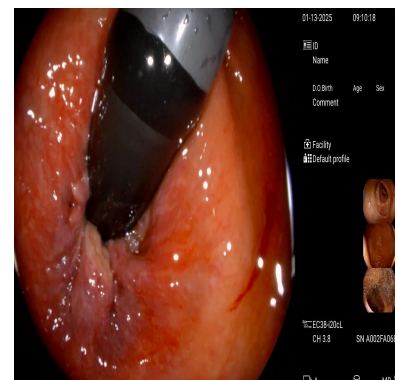

[8]

Signature _____ แพทย์นัดหมาย -

Reported by EndoINDEX