



โรงพยาบาลสุราษฎร์ธานี

168 ม.3 ต.ด่านซ้าย อ.ด่านซ้าย จ.เลย
42120

HN : 00064623

Name : ด.ต.กิตติพิพัชญ์ วิจิตรปัญญา
Age : 01-01-1974 (51 ปี)

AN :

Gender: Male
Location :

โครงการคัดกรองมะเร็งลำไส้

(Colonoscopy Screening)

Operation Date : 13-01-2568

Treatment Coverage :

Screening Report (Colonoscopy)

ENDOSCOPIST

พญ.ภาณิญา เพิ่มพิพัฒน์

ASSISTANTS

N/A

ATTENDENT

PATIENT IN: -

OPERATION TIME : -

WITHDRAWAL TIME : -

INSERTION TIME : -

PLACE :

ENDOSCOPE USED : GIF-1100-OR01 SN 2201520
[GIF-1100]

BRIEF HISTORY : FIT +ve 2568

INDICATION : Fit Positive

ANESTHESIA : IV sedation

MEDICATION : Fentanyl 50 mcg.

PRE-DIAGNOSTIC : FIT +ve 2568

BOWEL PREPARATION : Good

TECHNIQUE : Water Infusion

FINDINGS:

Anal canal:

Normal

Rectum:

Normal

Sigmoid Colon:

one sessile polyp size 6 mm ,NICE 2 S/P HSP

Descending Colon:

Normal

Splenic flexure:

Normal

Transverse Colon:

Normal

Hepatic flexure:

Normal

Ascending Colon:

one diverticular without complication

Appendiceal Orifice:

Normal

Cecum:

Normal

Terminal ileum:

N/A

POST-DIAGNOSTIC

K635 Colonic polyp

PROCEDURE

4542 Polypectomy

SPECIMEN : sigmoid colon 1 Bottle

COMPLICATION : No Immediate Complication

ESTIMATED BLOOD LOSS : 0.1 ml.

BLOOD TRANSFUSION : 0 ml.

PLAN : N/A



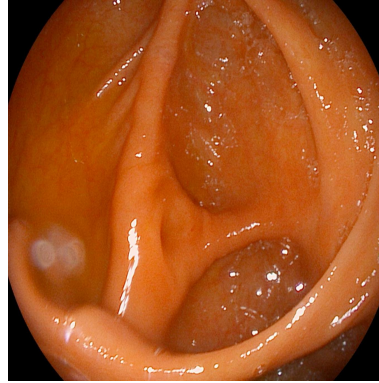

[1]



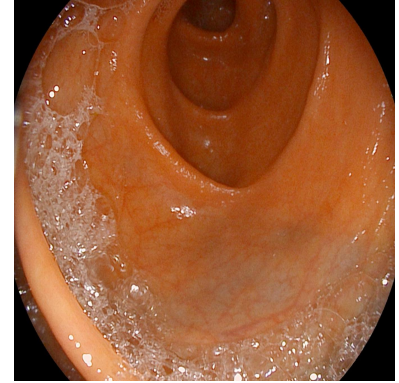

[2]



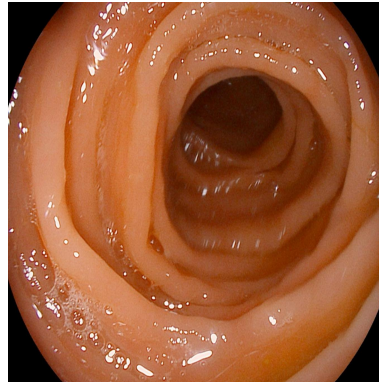

[3]



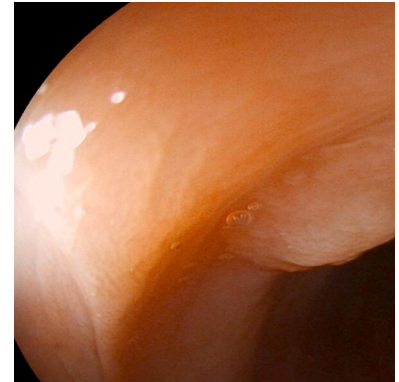

[4]



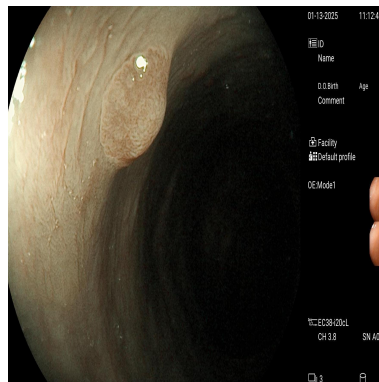

[5]



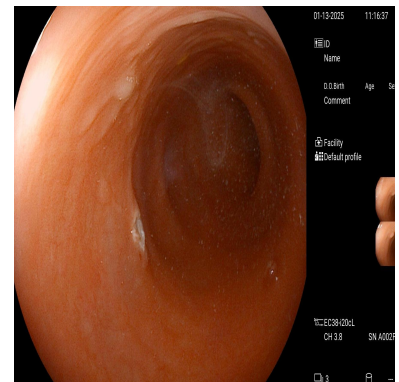

[6]



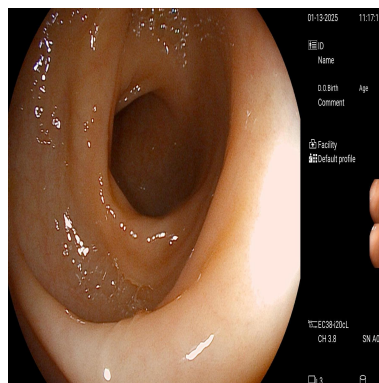

[7]



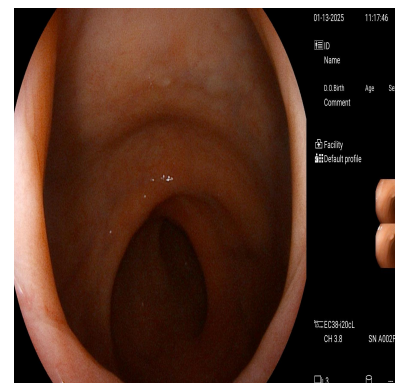

[8]

Signature _____ พญ.ภาณิญา เพิ่มพิพัฒน์

Reported by EndoINDEX