



โรงพยาบาลสุราษฎร์ธานี

168 ม.3 ต.ด่านซ้าย อ.ด่านซ้าย จ.เลย
42120

HN : 00064837

Name : นางสมหมาย เจริญต
Age : 01-01-1965 (60 ปี)

AN :

Gender: Female
Location :

โครงการคัดกรองมะเร็งลำไส้

(Colonoscopy Screening)

Screening Report (Colonoscopy)

Operation Date : 14-01-2568 08:50:19

Treatment Coverage :

ENDOSCOPIST

พว.กนกพจน์ จันทรภักดิ์

ASSISTANTS

N/A

ATTENDENT

PATIENT IN: 08:50:19

OPERATION TIME : 08:50:19 - 09:03:23 (13 Minutes)

WITHDRAWAL TIME : 08:52:44 - 09:03:23 (10 Minutes)

INSERTION TIME : 08:50:19 - 08:52:44 (2 Minutes)

PLACE : Scope 1

ENDOSCOPE USED : GIF-1100-OR01 SN 2201520 [GIF-1100]

BRIEF HISTORY :

INDICATION : CRC screening
Fit Positive

ANESTHESIA : IV sedation

MEDICATION : N/A

BOWEL PREPARATION : Excellent

TECHNIQUE : None

FINDINGS:

Anal canal:	Internal hemorrhoids
Rectum:	Normal
Sigmoid Colon:	A small sessile polyp 3 mm S/P CSP
Descending Colon:	Normal
Splenic flexure:	Normal
Transverse Colon:	A small sessile polyp 3 mm and 2 mm S/P CSP
Hepatic flexure:	Normal
Ascending Colon:	Normal
Appendiceal Orifice:	Normal
Cecum:	Normal
Terminal ileum:	Normal

POST-DIAGNOSTIC

Colonic polyps

Internal hemorrhoids

PROCEDURE

4542 Polypectomy

SPECIMEN : Polyp at transverse 1 Bottle

COMPLICATION : No Immediate Complication

ESTIMATED BLOOD LOSS : 2 ml.

BLOOD TRANSFUSION : N/A

PLAN : N/A



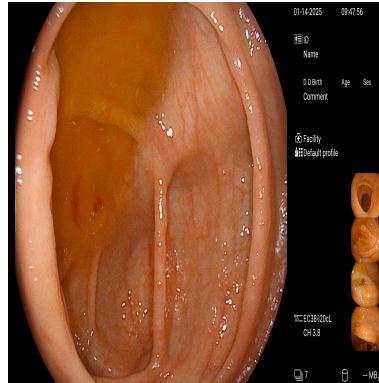

[1]



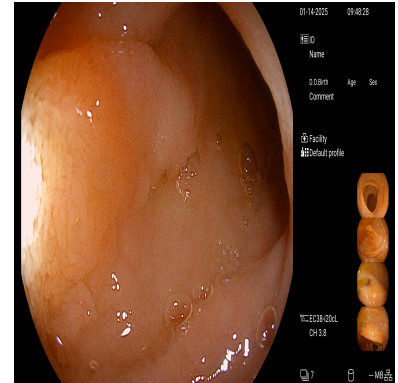

[2]



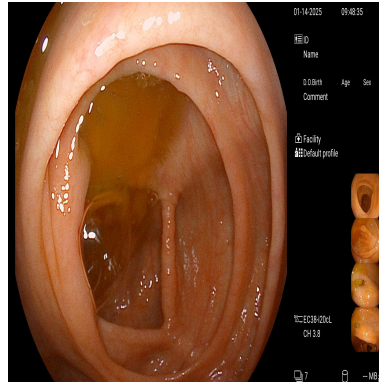

[3]



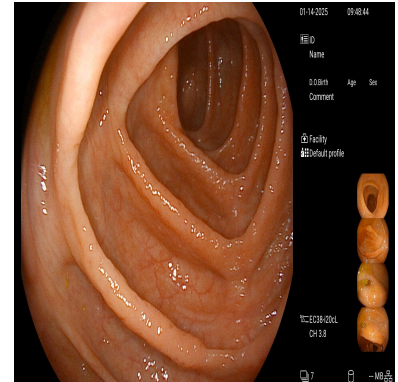

[4]



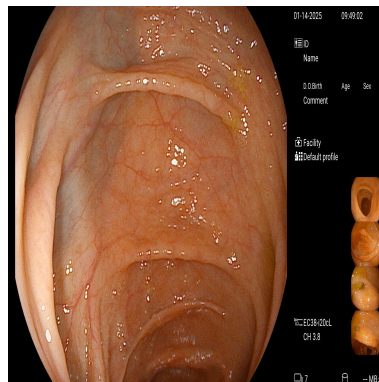

[5]



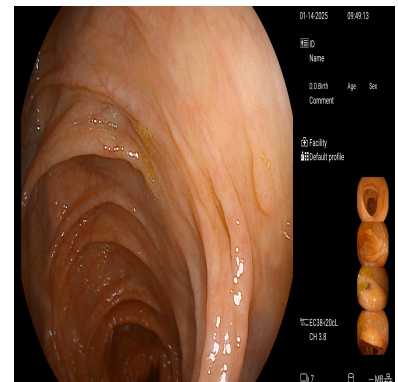

[6]



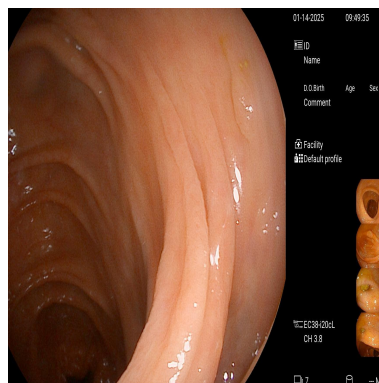

[7]



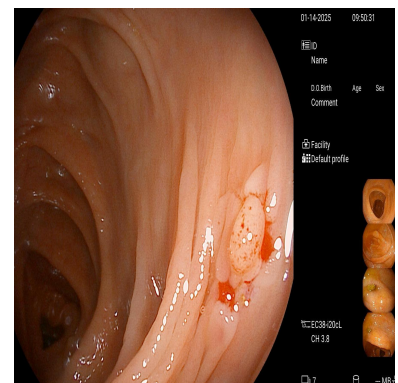

[8]

Signature _____ พว.กนกพจน์ จันทรภักดิ์

Reported by EndoINDEX



โรงพยาบาลสุราษฎร์ธานี

168 ม.3 ต.ด่านซ้าย อ.ด่านซ้าย จ.เลย
42120

HN : 00064837

Name : นางสมหมาย เนธิบุตร
Age : 01-01-1965 (60 ปี)

Operation Date : 14-01-2568 08:50:19

Treatment Coverage :

AN :

Gender: Female
Location :

โครงการคัดกรองมะเร็งลำไส้

(Colonoscopy Screening)

Screening Report (Colonoscopy)



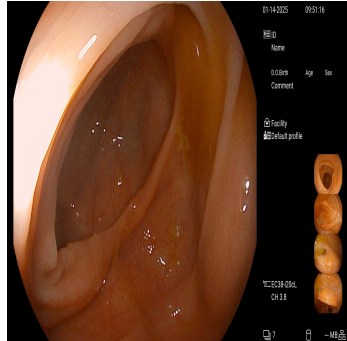

[9]



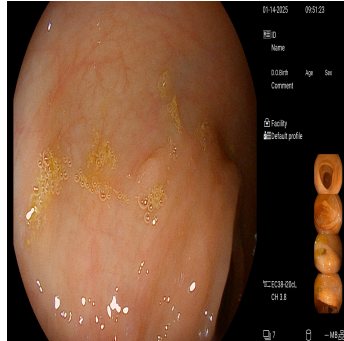

[10]



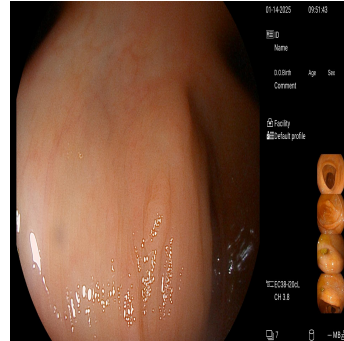

[11]



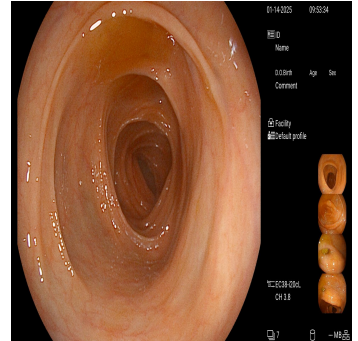

[12]



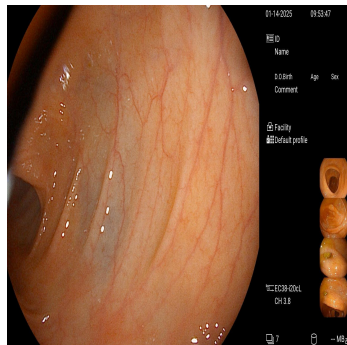

[13]



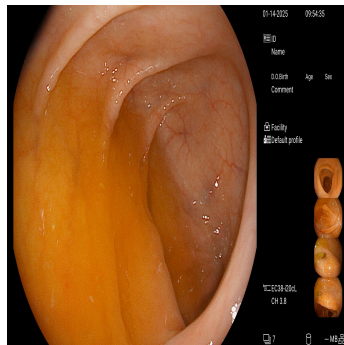

[14]



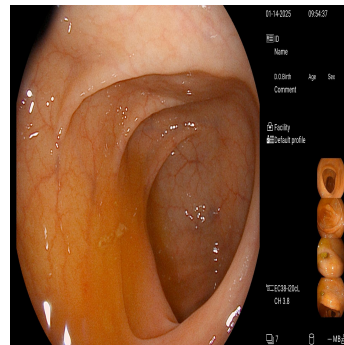

[15]



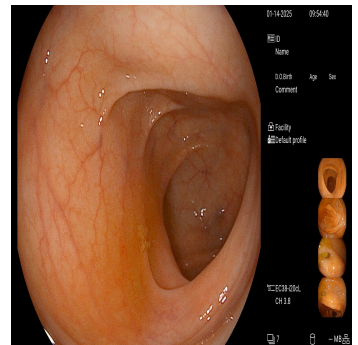

[16]



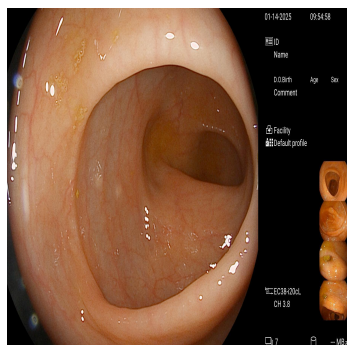

[17]



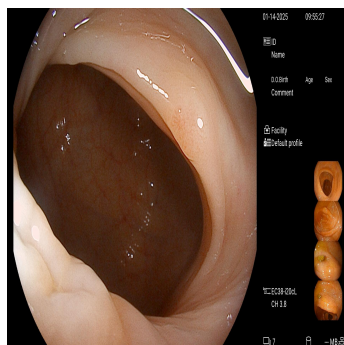

[18]



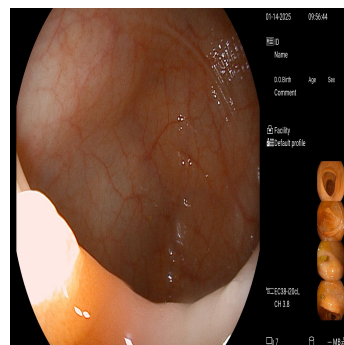

[19]



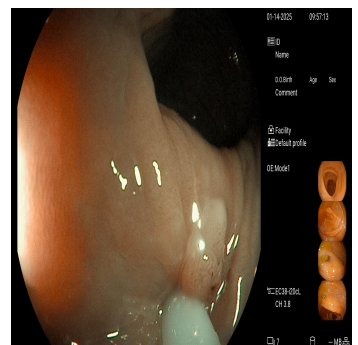

[20]



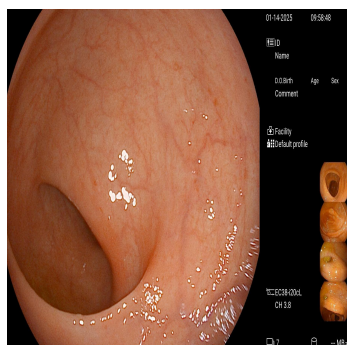

[21]



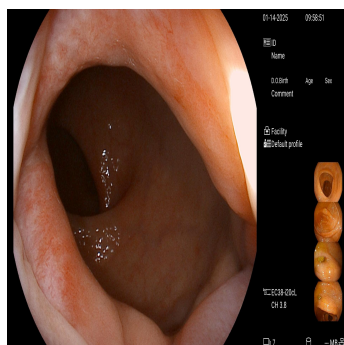

[22]

Signature _____ นพ.นุกพจน์ จันทรภักดิ์

Reported by EndoINDEX