



โรงพยาบาลพราชมานชัย

168 ม.3 ต.ด่านซ้าย อ.ด่านซ้าย จ.เลย
42120

HN : 00066597

Name : นางบุญเชียร นนทะการ
Age : 01-01-1963 (62 ปี)

AN :

Gender: Female
Location :

โครงการคัดกรองมะเร็งลำไส้
(Colonoscopy Screening)

Operation Date : 14-01-2568 10:18:11
Treatment Coverage :

Screening Report (Colonoscopy)

ENDOSCOPIST

พญ.ดรณทิพย์ อยู่จำ

ASSISTANTS

N/A

ATTENDENT

PATIENT IN: 10:18:11

OPERATION TIME : 10:18:11 - 10:34:43 (16 Minutes)

WITHDRAWAL TIME : - 10:34:43 (634 Minutes)

INSERTION TIME : 10:18:11 - 00000000 (618 Minutes)

PLACE :

ENDOSCOPE USED : GIF-1100-OR01 SN 2201520
[GIF-1100]

BRIEF HISTORY : CRC screening FOBT+

INDICATION : CRC screening

ANESTHESIA : IV sedation

MEDICATION : N/A

PRE-DIAGNOSTIC : CRC screening FOBT+

BOWEL PREPARATION : Good

TECHNIQUE : None

FINDINGS:

Anal canal:	Normal
Rectum:	Normal
Sigmoid Colon:	Normal
Descending Colon:	Normal
Splenic flexure:	Normal
Transverse Colon:	Normal
Hepatic flexure:	Normal
Ascending Colon:	Normal
Appendiceal Orifice:	Normal
Cecum:	Normal
Terminal ileum:	N/A

POST-DIAGNOSTIC PROCEDURE

4523 Colonoscopy

COMPLICATION : No Immediate Complication

ESTIMATED BLOOD LOSS : 0 ml.

BLOOD TRANSFUSION : N/A

PLAN : N/A



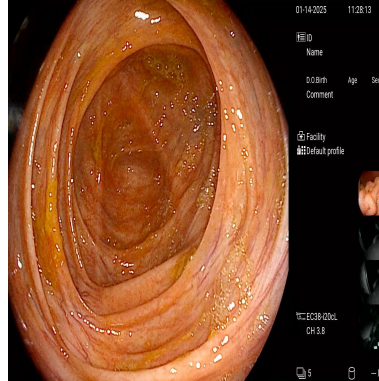

[1]Cecum



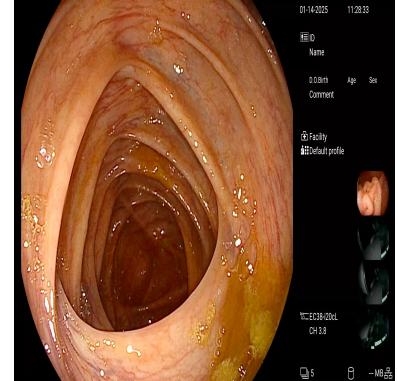

[2]Ascending Colon



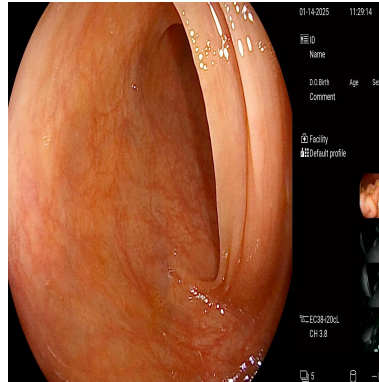

[3]Hepatic flexure



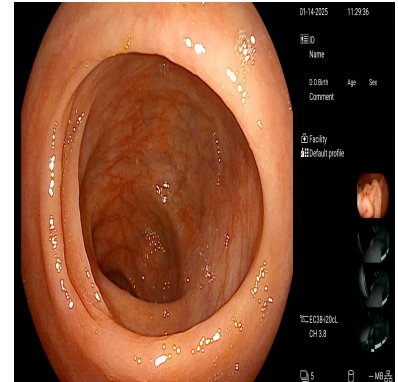

[4]Transverse Colon



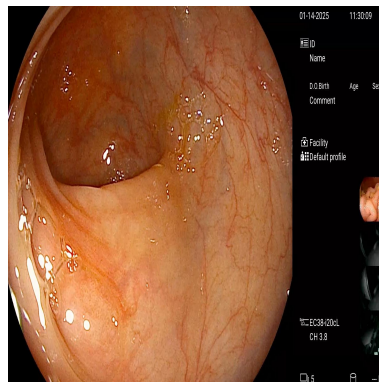

[5]Descending Colon



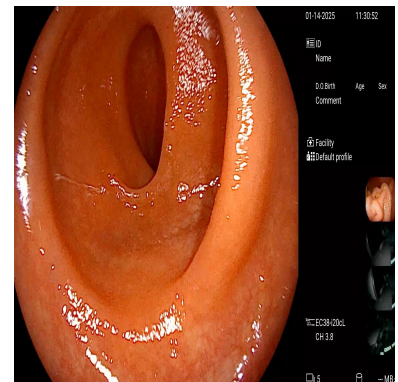

[6]Sigmoid Colon



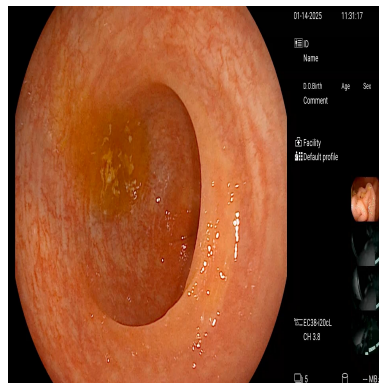

[7]Rectum



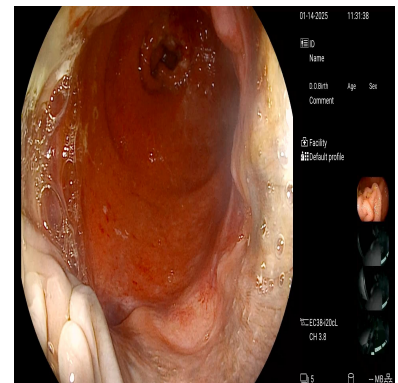

[8]Anal canal

Signature _____ พญ.ดรณทิพย์ อยู่จำ

Reported by EndoINDEX