



โรงพยาบาลสุราษฎร์ธานี

168 ม.3 ต.ด่านซ้าย อ.ด่านซ้าย จ.เลย
42120

โครงการคัดกรองมะเร็งลำไส้

(Colonoscopy Screening)

Screening Report (Colonoscopy)

HN : 00077064

Name : นายวันชัย วงศ์คำ
Age : 01-01-1966 (59 ปี)

Operation Date : 13-01-2568

Treatment Coverage :

AN :

Gender: Male

Location :

ENDOSCOPIST

department gi

ASSISTANTS

N/A

ATTENDENT

PATIENT IN: -

OPERATION TIME : -

WITHDRAWAL TIME : -

INSERTION TIME : -

PLACE :

ENDOSCOPE USED : GIF-1100-OR01 SN 2201520
[GIF-1100]

BRIEF HISTORY :

INDICATION : CRC screening

ANESTHESIA : IV sedation

MEDICATION : N/A

PRE-DIAGNOSTIC : Positive stool FIT

BOWEL PREPARATION : Excellent

TECHNIQUE : None

FINDINGS:

Anal canal:

Normal

Rectum:

Normal

Sigmoid Colon:

Normal

Descending Colon:

Normal

Splenic flexure:

Normal

Transverse Colon:

A 5-mm sessile polyp

Hepatic flexure:

Normal

Ascending Colon:

Normal

Appendiceal Orifice:

Normal

Cecum:

Normal

Terminal ileum:

Normal

POST-DIAGNOSTIC

K635 Colonic polyp

PROCEDURE

4523 Colonoscopy

4542 Polypectomy

COMPLICATION : No Immediate Complication

ESTIMATED BLOOD LOSS : N/A

BLOOD TRANSFUSION : N/A

PLAN : N/A



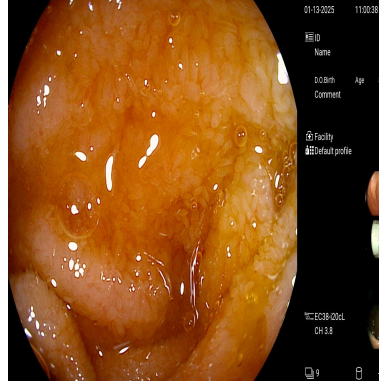

[1]Cecum



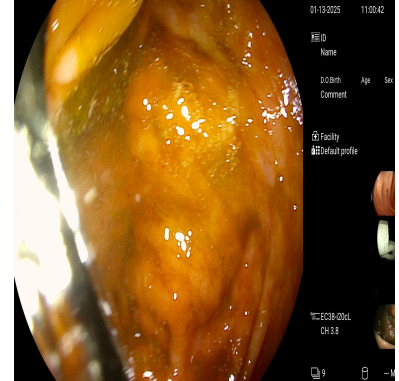

[2]Terminal ileum



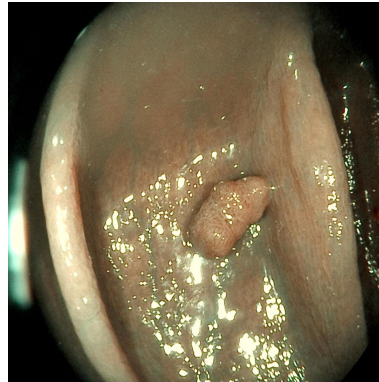

[3]Transverse Colon polyp



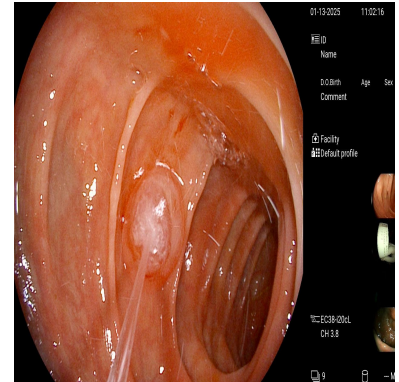

[4]Transverse Colon post cold snare



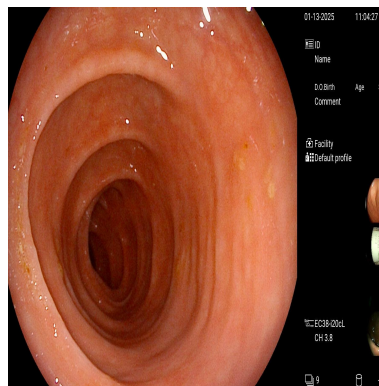

[5]Transverse Colon



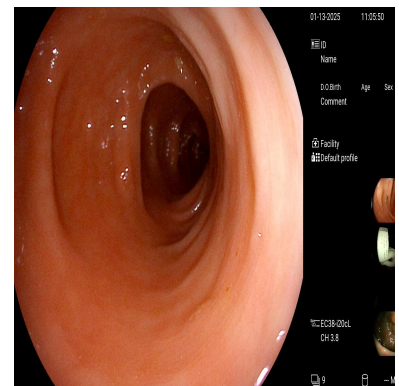

[6]Descending Colon



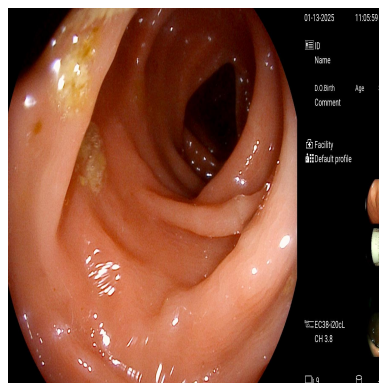

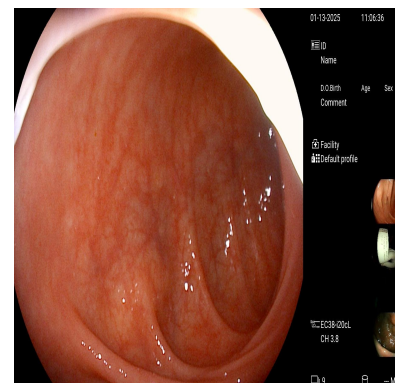

Signature _____ department gi

um Reported by EndoINDEX



โรงพยาบาลสุราษฎร์ธานี

168 ม.3 ต.ด่านซ้าย อ.ด่านซ้าย จ.เลย
42120

โครงการคัดกรองมะเร็งลำไส้
(Colonoscopy Screening)

Screening Report (Colonoscopy)

HN : 00077064

Name : นายวันชัย วงศ์คำ
Age : 01-01-1966 (59 ปี)

Operation Date : 13-01-2568

Treatment Coverage :

AN :

Gender: Male

Location :



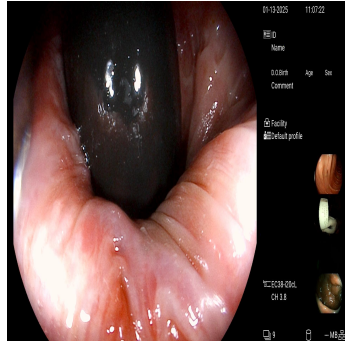

[9] Rectum

Signature_____ department gi

Reported by EndoINDEX