



โรงพยาบาลสุราษฎร์ธานี

168 ม.3 ต.ด่านซ้าย อ.ด่านซ้าย จ.เลย
42120

HN : 00084421

Name : นายอุทัย คำบุยา
Age : 01-01-1971 (54 ปี)

Operation Date : 14-01-2568 09:08:26

Treatment Coverage :

AN :

Gender: Male
Location :

โครงการคัดกรองมะเร็งลำไส้

(Colonoscopy Screening)

Screening Report (Colonoscopy)

ENDOSCOPIST

พว.กนกพจน์ จันทรภักดิ์

ASSISTANTS

N/A

ATTENDENT

PATIENT IN: 09:08:26

OPERATION TIME : 09:08:26 - 09:17:36 (9 Minutes)

WITHDRAWAL TIME : 09:12:33 - 09:17:36 (5 Minutes)

INSERTION TIME : 09:08:26 - 09:12:33 (4 Minutes)

PLACE :

ENDOSCOPE USED : GIF-1100-OR01 SN 2201520
[GIF-1100]

BRIEF HISTORY :

INDICATION : CRC screening
Fit Positive

ANESTHESIA : IV sedation

MEDICATION : N/A

BOWEL PREPARATION : Excellent

TECHNIQUE : None

FINDINGS:

Anal canal:	Internal hemorrhoids
Rectum:	Normal
Sigmoid Colon:	Normal
Descending Colon:	Normal
Splenic flexure:	Normal
Transverse Colon:	Few small outpouching lesion without abnormal vessels.
Hepatic flexure:	Normal
Ascending Colon:	Few small outpouching lesion without abnormal vessels.
Appendiceal Orifice:	Normal
Cecum:	Normal
Terminal ileum:	Normal

POST-DIAGNOSTIC

Internal hemorrhoids

Colonic diverticulosis

PROCEDURE

4523 Colonoscopy

COMPLICATION : No Immediate Complication

ESTIMATED BLOOD LOSS : N/A

BLOOD TRANSFUSION : N/A

PLAN : N/A



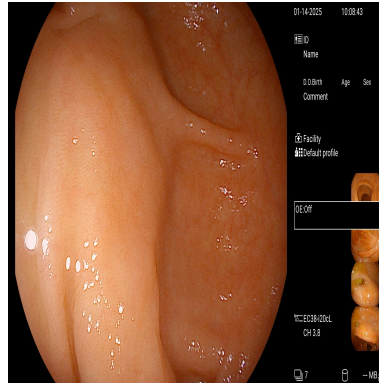

[1]



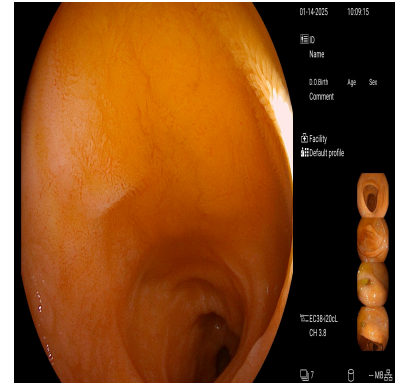

[2]



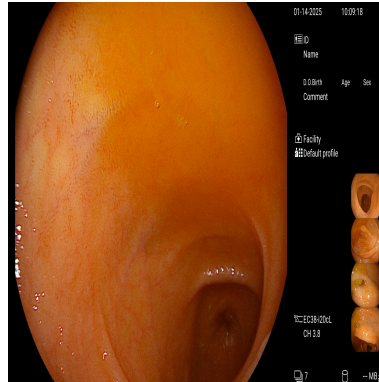

[3]



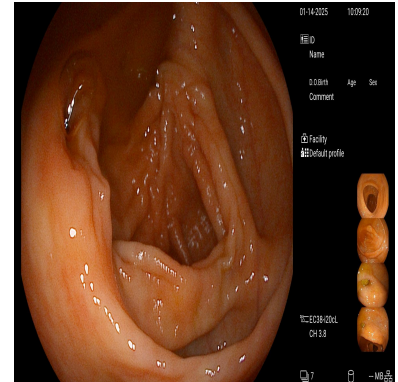

[4]



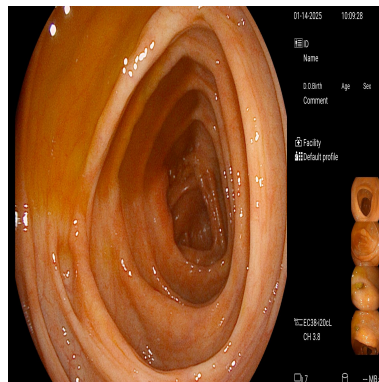

[5]



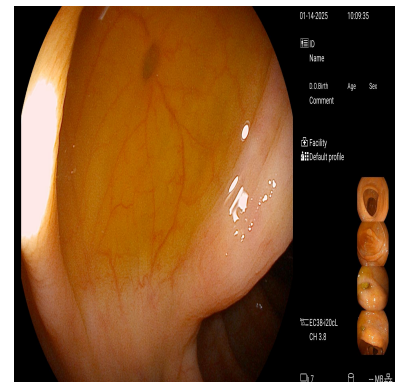

[6]



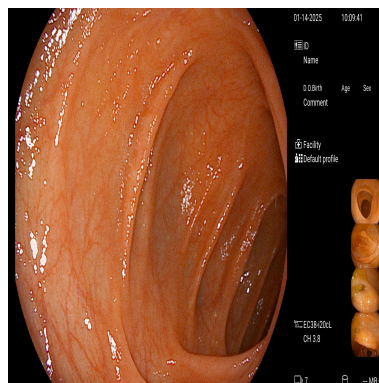

[7]



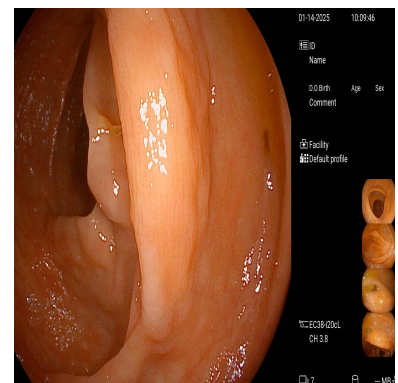

[8]

Signature _____ พว.กนกพจน์ จันทรภักดิ์

Reported by EndoINDEX



โรงพยาบาลสุราษฎร์ธานี

168 ม.3 ต.ด่านซ้าย อ.ด่านซ้าย จ.เลย
42120

HN : 00084421

Name : นายอุทัย คำบุยา
Age : 01-01-1971 (54 ปี)

Operation Date : 14-01-2568 09:08:26

Treatment Coverage :

AN :

Gender: Male
Location :

โครงการคัดกรองมะเร็งลำไส้

(Colonoscopy Screening)

Screening Report (Colonoscopy)



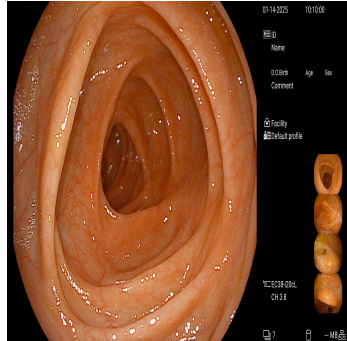

[9]



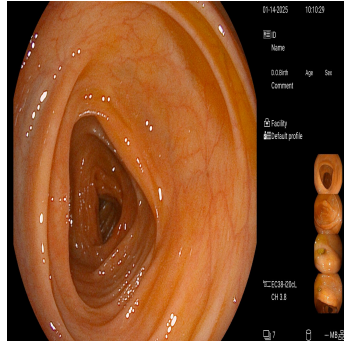

[10]



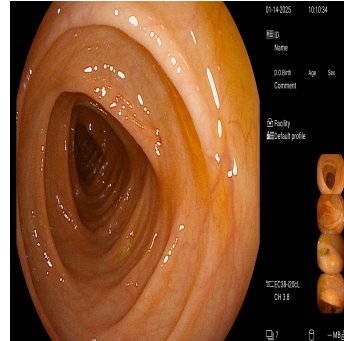

[11]



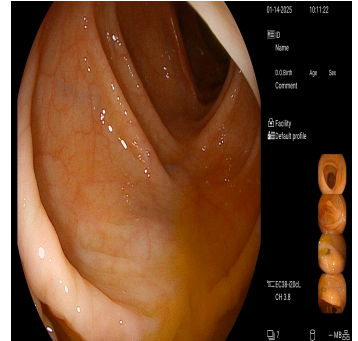

[12]



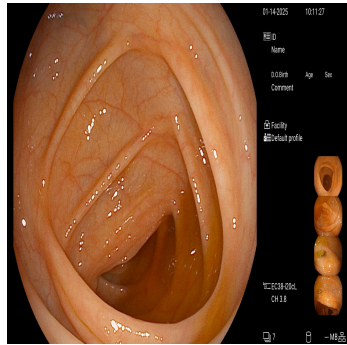

[13]



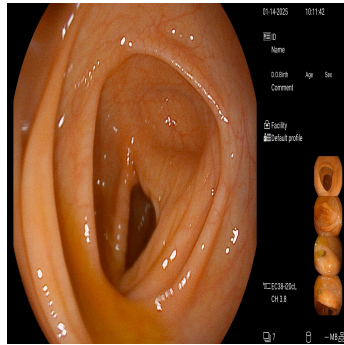

[14]



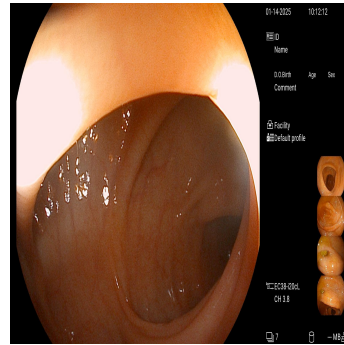

[15]



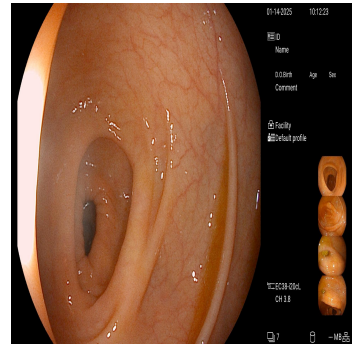

[16]



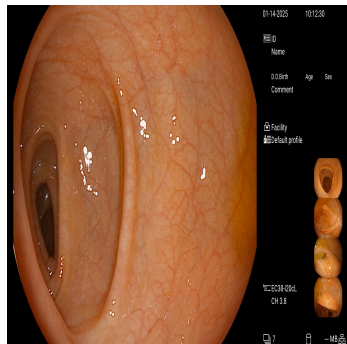

[17]



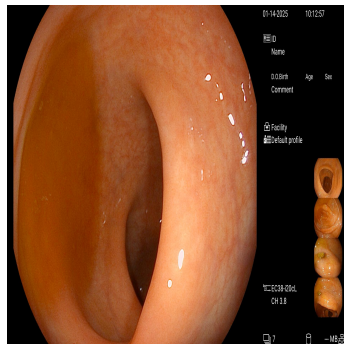

[18]



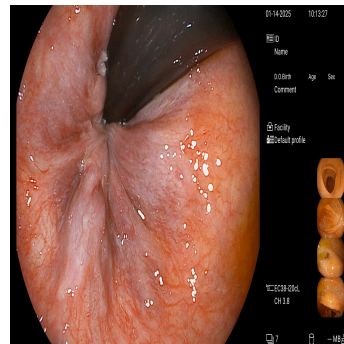

[19]

Signature _____ นพ.กนกพจน์ จันทรภักดิ์

Reported by EndoINDEX