



โรงพยาบาลสุราษฎร์ธานี

168 ม.3 ต.ด่านซ้าย อ.ด่านซ้าย จ.เลย
42120

HN : 00085095

Name : นางดอกไม้ บุตรพรหม
Age : 01-01-1975 (50 ปี)

AN :

Gender: Female
Location :

โครงการคัดกรองมะเร็งลำไส้
(Colonoscopy Screening)

Operation Date : 13-01-2568 12:33:37
Treatment Coverage :

Screening Report (Colonoscopy)

ENDOSCOPIST

แพทย์นัดหมาย -

ASSISTANTS

N/A

ATTENDENT

PATIENT IN: 12:33:37

OPERATION TIME : 12:33:37 - 12:33:42 (0 Minutes)

WITHDRAWAL TIME : - 12:33:42 (753 Minutes)

INSERTION TIME : 12:33:37 - 00000000 (753 Minutes)

PLACE : Station02

ENDOSCOPE USED : GIF-1100-OR01 SN 2201520
[GIF-1100]

BRIEF HISTORY : CRC screening FOBT +

INDICATION : CRC screening
Fit Positive

ANESTHESIA : IV sedation

MEDICATION : Propofol
Fentanyl

PRE-DIAGNOSTIC : CRC screening FOBT +

BOWEL PREPARATION : Excellent

TECHNIQUE : None

FINDINGS:

Anal canal:	Normal
Rectum:	Normal
Sigmoid Colon:	Normal
Descending Colon:	Normal
Splenic flexure:	Normal
Transverse Colon:	Normal
Hepatic flexure:	Normal
Ascending Colon:	Normal
Appendiceal Orifice:	Normal
Cecum:	Normal
Terminal ileum:	Normal

POST-DIAGNOSTIC

Normal Colonoscopy

PROCEDURE

4523 Colonoscopy

COMPLICATION : None Complication

ESTIMATED BLOOD LOSS : N/A

BLOOD TRANSFUSION : N/A

PLAN : N/A



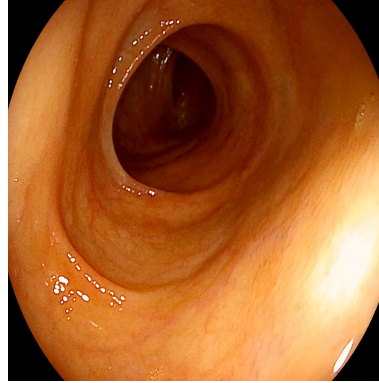

[1]



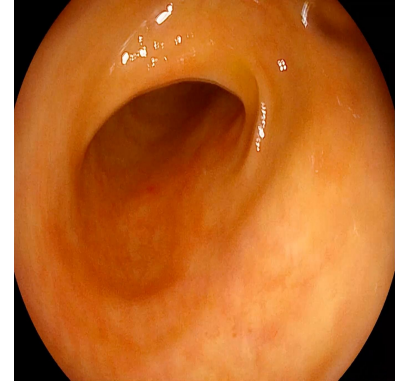

[2]



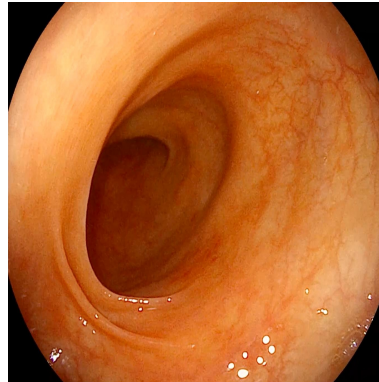

[3]



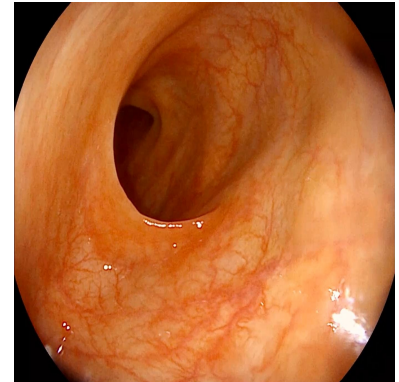

[4]



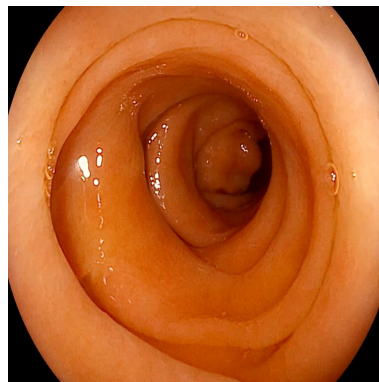

[5]



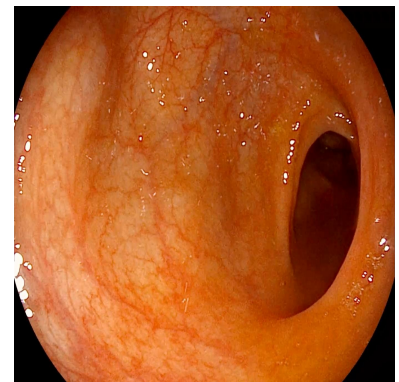

[6]



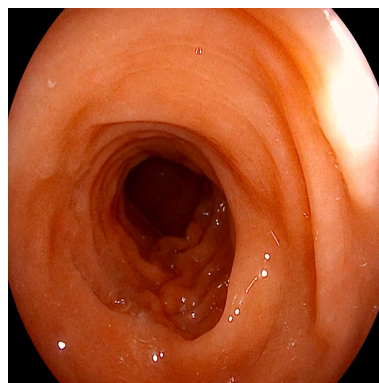

[7]



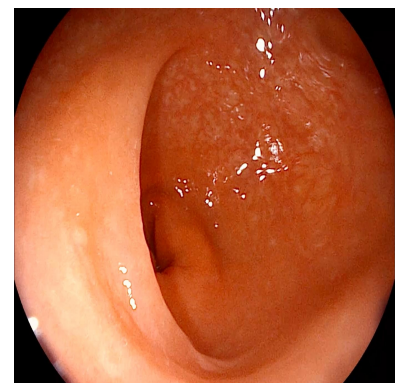

[8]

Signature _____ แพทย์นัดหมาย -

Reported by EndoINDEX



โรงพยาบาลพราหมณ์ดำนชัย

168 ม.3 ต.ด่านชัย อ.ด่านชัย จ.เลย
42120

HN : 00085095

Name : นางดอกไม้ บุตรพรหม

Age : 01-01-1975 (50 ปี)

Operation Date : 13-01-2568 12:33:37

Treatment Coverage :

AN :

Gender: Female

Location :

โครงการคัดกรองมะเร็งลำไส้

(Colonoscopy Screening)

Screening Report (Colonoscopy)



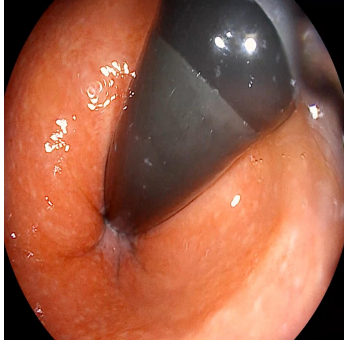

[9]



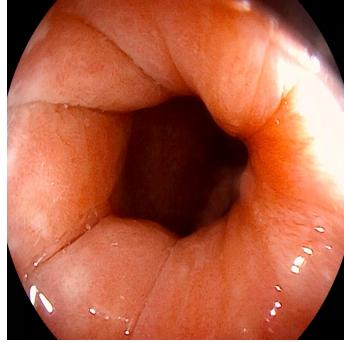

[10]

Signature _____ แพทย์นัดหมาย -

Reported by EndoINDEX