



โรงพยาบาลสุราษฎร์ธานี

168 ม.3 ต.ด่านซ้าย อ.ด่านซ้าย จ.เลย
42120

HN : 00088053

Name : นายนิตพงษ์ บุตรพรหม
Age : 01-01-1969 (56 ปี)

AN :

Gender: Male
Location :

โครงการคัดกรองมะเร็งลำไส้

(Colonoscopy Screening)

Screening Report (Colonoscopy)

Operation Date : 14-01-2568 08:52:08

Treatment Coverage :

ENDOSCOPIST

นพ.วรรณชัย รอดชมพู

ASSISTANTS

N/A

ATTENDENT

PATIENT IN: 08:52:08

OPERATION TIME : 08:52:08 - 08:58:57 (6 Minutes)

WITHDRAWAL TIME : - 08:58:57 (538 Minutes)

INSERTION TIME : 08:52:08 - 00000000 (532 Minutes)

PLACE : Scope 1

ENDOSCOPE USED : GIF-1100-OR01 SN 2201520 [GIF-1100]

BRIEF HISTORY : Fit test positive

INDICATION : CRC screening
Fit Positive

ANESTHESIA : IV sedation

MEDICATION : N/A

PRE-DIAGNOSTIC : LGIH

BOWEL PREPARATION : Good

TECHNIQUE : None

FINDINGS:

Anal canal:	Internal hemorrhoid gr1
Rectum:	Normal
Sigmoid Colon:	Normal
Descending Colon:	Normal
Splenic flexure:	Normal
Transverse Colon:	Normal
Hepatic flexure:	Normal
Ascending Colon:	Normal
Appendiceal Orifice:	Normal
Cecum:	Normal
Terminal ileum:	Normal

POST-DIAGNOSTIC

I842 Internal hemorrhoids without complication

PROCEDURE

4523 Colonoscopy

COMPLICATION : No Immediate Complication

ESTIMATED BLOOD LOSS : N/A

BLOOD TRANSFUSION : N/A

PLAN : N/A



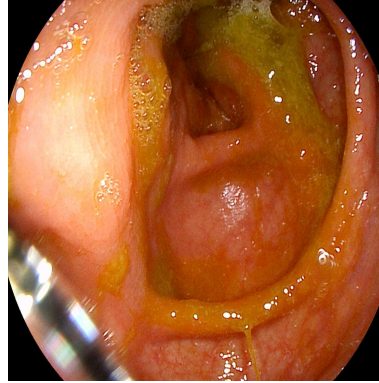

[1]



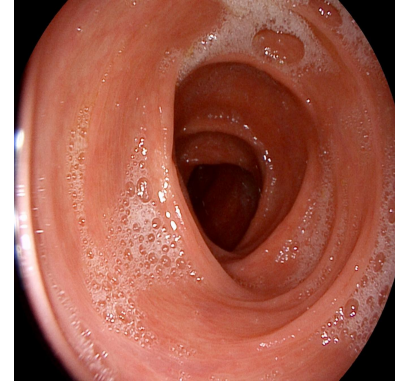

[2]



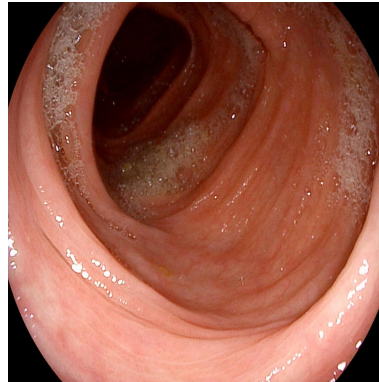

[3]



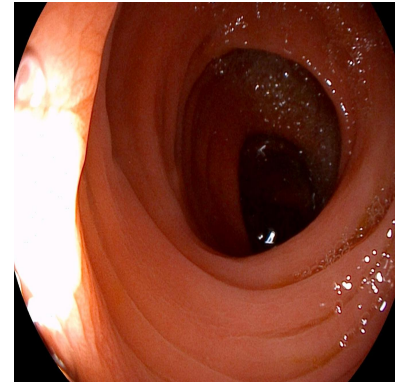

[4]



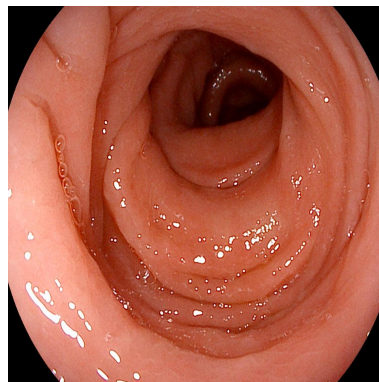

[5]



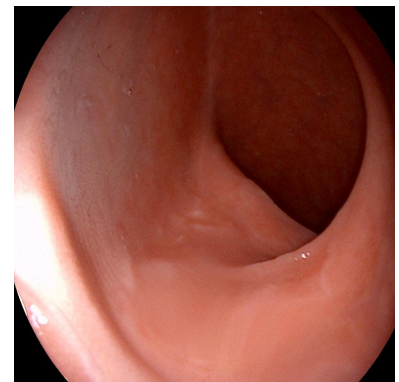

[6]



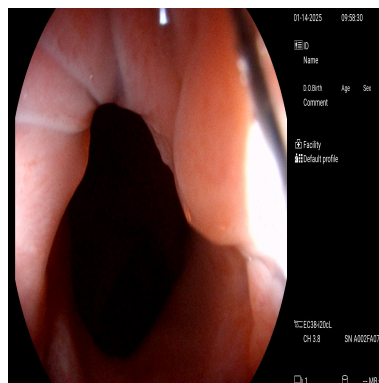

[7]

Signature _____ นพ.วรรณชัย รอดชมพู

Reported by EndoINDEX