



โรงพยาบาลสุราษฎร์ธานี

168 ม.3 ต.ด่านซ้าย อ.ด่านซ้าย จ.เลย
42120

HN : 00091481

Name : นายชุม ไสประดิษฐ์
Age : 01-01-1965 (60 ปี)

AN :

Gender: Male
Location :

โครงการคัดกรองมะเร็งลำไส้
(Colonoscopy Screening)

Operation Date : 13-01-2568 10:21:12
Treatment Coverage :

Screening Report (Colonoscopy)

ENDOSCOPIST

นพ.พร สอหรินทร์

ASSISTANTS

N/A

ATTENDENT

PATIENT IN: 10:21:12

OPERATION TIME : 10:21:12 - 10:32:51 (11
Minutes)

WITHDRAWAL TIME : - 10:32:51 (632 Minutes)

INSERTION TIME : 10:21:12 - 00000000 (621
Minutes)

PLACE : Station02

ENDOSCOPE USED : GIF-1100-OR01 SN 2201520
[GIF-1100]

BRIEF HISTORY :

INDICATION :

ANESTHESIA : N/A

MEDICATION : N/A

BOWEL PREPARATION : None

TECHNIQUE : None

FINDINGS:

Anal canal:

Normal

Rectum:

Normal

Sigmoid Colon:

Normal

Descending Colon:

Normal

Splenic flexure:

Normal

Transverse Colon:

Normal

Hepatic flexure:

Normal

Ascending Colon:

Normal

Appendiceal Orifice:

Normal

Cecum:

Normal

Terminal ileum:

N/A

POST-DIAGNOSTIC

K635 Colonic polyp

PROCEDURE

4542 Polypectomy

Hemoclip 2 pcs.

COMPLICATION : None Complication

ESTIMATED BLOOD LOSS : N/A

BLOOD TRANSFUSION : N/A

PLAN : N/A



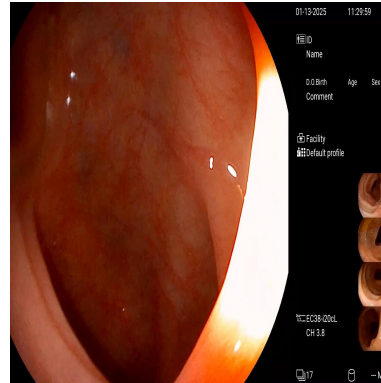

[1]



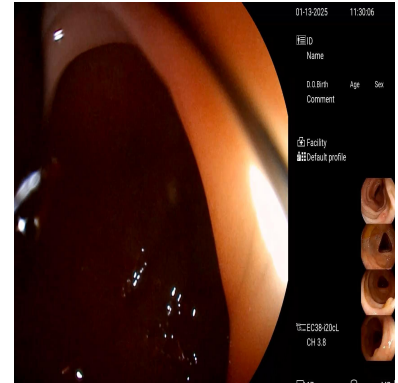

[2]



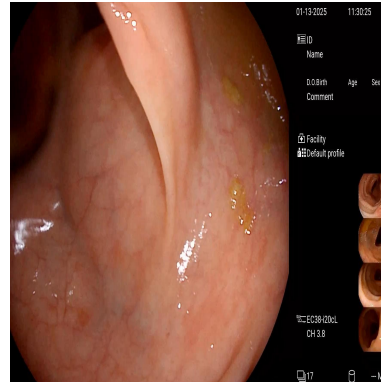

[3]



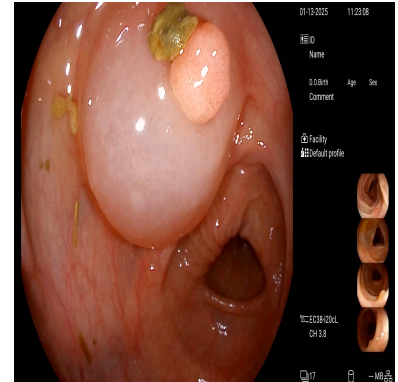

[4]



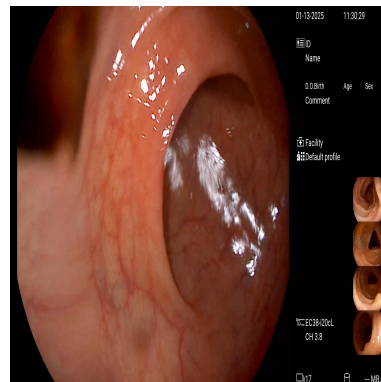

[5]



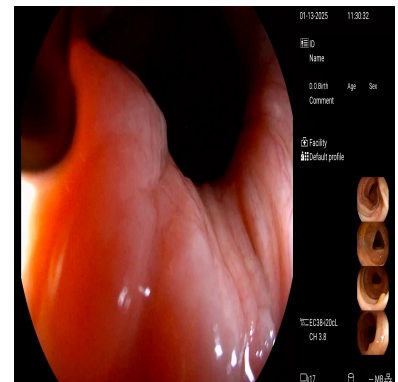

[6]

Signature _____ นพ.พร สอหรินทร์

Reported by EndoINDEX