



โรงพยาบาลสุราษฎร์ธานี

168 ม.3 ต.ด่านซ้าย อ.ด่านซ้าย จ.เลย
42120

HN : 00093977

Name : นายณรงค์ ขุนคำ
Age : 01-01-1961 (64 ปี)

Operation Date : 13-01-2568 09:10:54

Treatment Coverage :

AN :

Gender: Male
Location :

โครงการคัดกรองมะเร็งลำไส้

(Colonoscopy Screening)

Screening Report (Colonoscopy)

ENDOSCOPIST

นพ.สามารถ ภูพรศิริศา

ASSISTANTS

N/A

ATTENDENT

PATIENT IN: 09:10:54

OPERATION TIME : 09:10:54 - 09:29:21 (18 Minutes)

WITHDRAWAL TIME : - 09:29:21 (569 Minutes)

INSERTION TIME : 09:10:54 - 00000000 (550 Minutes)

PLACE : Station02

ENDOSCOPE USED : GIF-1100-OR01 SN 2201520 [GIF-1100]

BRIEF HISTORY : CRC screening

INDICATION : CRC screening
Fit Positive

ANESTHESIA : N/A

MEDICATION : Propofol
Fentanyl

PRE-DIAGNOSTIC : CRC screening

BOWEL PREPARATION : Good

TECHNIQUE : None

FINDINGS:

Anal canal:	Normal
Rectum:	Normal
Sigmoid Colon:	Normal
Descending Colon:	Normal
Splenic flexure:	Normal
Transverse Colon:	Few diverticula
Hepatic flexure:	Normal
Ascending Colon:	Normal
Appendiceal Orifice:	Normal
Cecum:	Normal
Terminal ileum:	Normal

POST-DIAGNOSTIC

K573 Diverticulitis/Diverticulosis/Diverticulum

PROCEDURE

4523 Colonoscopy

COMPLICATION : No Immediate Complication

ESTIMATED BLOOD LOSS : N/A

BLOOD TRANSFUSION : N/A

PLAN : N/A



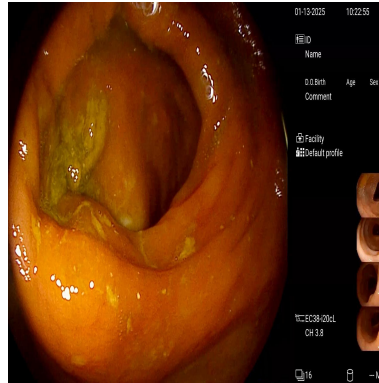

[1]Cecum



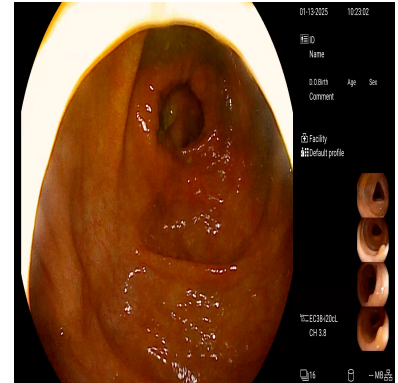

[2]Ascending Colon



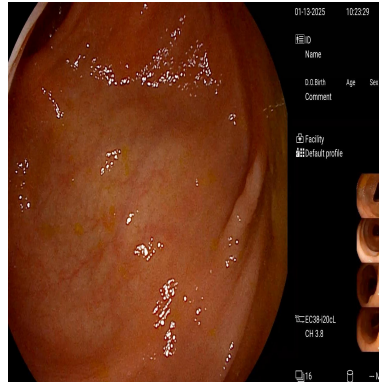

[3]Hepatic flexure



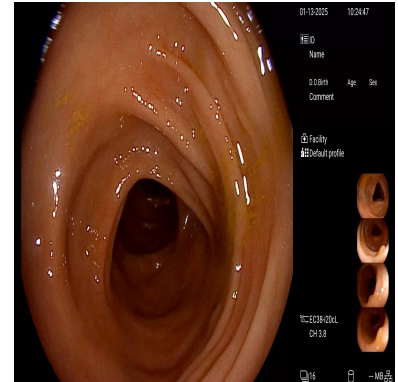

[4]Transverse Colon



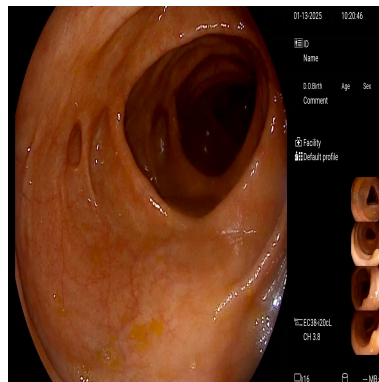

[5]Transverse Colon



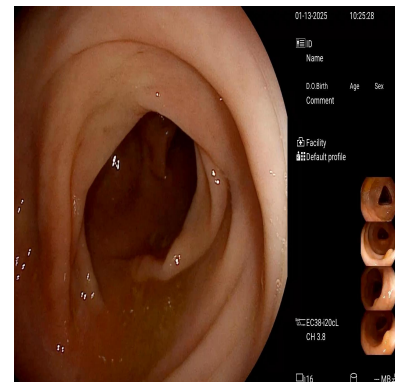

[6]Descending Colon



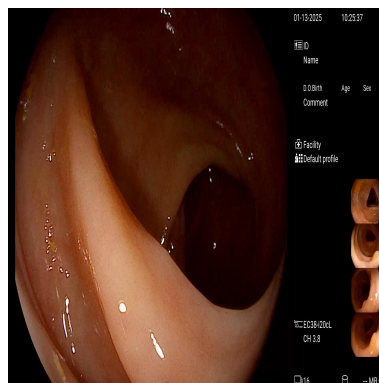

[7]Sigmoid Colon



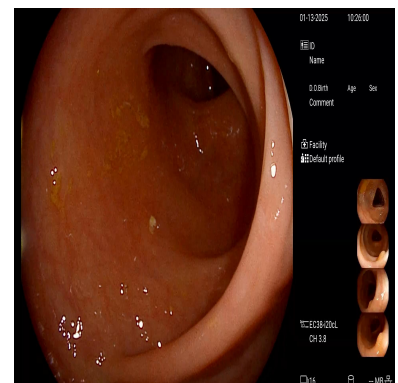

[8]Sigmoid Colon

Signature _____ นพ.สามารถ ภูพรศิริศา

Reported by EndoINDEX



โรงพยาบาลสุพรรณจักษ์

168 ม.3 ต.ด่านซ้าย อ.ด่านซ้าย จ.เลย
42120

HN : 00093977

Name : นายณรงค์ ขุนคำ
Age : 01-01-1961 (64 ปี)

Operation Date : 13-01-2568 09:10:54

Treatment Coverage :

AN :

Gender: Male
Location :

โครงการคัดกรองมะเร็งลำไส้

(Colonoscopy Screening)

Screening Report (Colonoscopy)



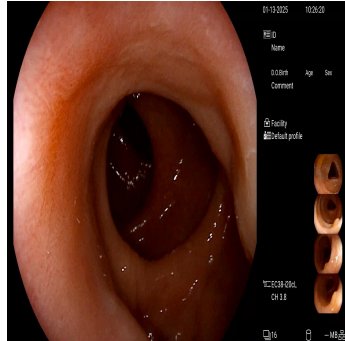

[9] Rectum



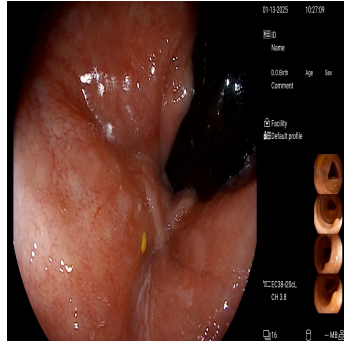

[10] Anal canal



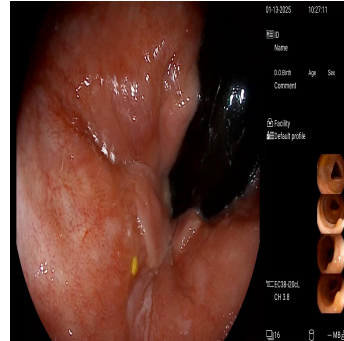

[11]



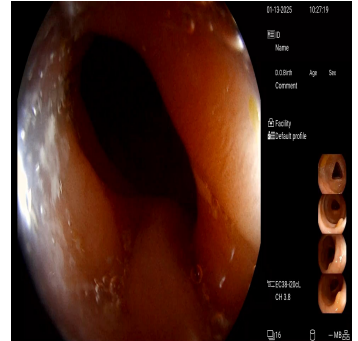

[12] Anal canal

Signature _____ นว.สามารถ ภูวไพริศรา

Reported by EndoINDEX