



โรงพยาบาลด่านซ้าย

989/17 ถนนพลจันทร์ แขวงพลจันทร์
เขตเมืองชุม ทท. 10230

HN : 00096555

Name : พ.ต.ท.จำเนียร จันทร์คำ
Age : 01-01-1959 (66 ปี)

AN :

Gender: Male

Location :

โครงการคัดกรองมะเร็งลำไส้
(Colonoscopy Screening)

Operation Date : 13-01-2568
Treatment Coverage :

Equipment : GIF-1100 GIF-XP180

Screening Report (Colonoscopy)

ENDOSCOPIST

นพ.กัญจน์ พลายชุม

ASSISTANTS

N/A

ATTENDENT

PATIENT IN: -

OPERATION TIME : -

WITHDRAWAL TIME : -

INSERTION TIME : -

Boston Bowel Prep Score : -

PLACE :

ENDOSCOPE USED : GIF-1100-OR01 SN 2201520
[GIF-1100]

BRIEF HISTORY :

INDICATION : CRC screening

ANESTHESIA : Topical

MEDICATION : N/A

BOWEL PREPARATION : Good

TECHNIQUE : None

FINDINGS:

Anal canal:

Normal

Rectum:

Normal

Sigmoid Colon:

Normal

Descending Colon:

Normal

Splenic flexure:

Normal

Transverse Colon:

Normal

Hepatic flexure:

Normal

Ascending Colon:

Normal

Appendiceal Orifice:

Normal

Cecum:

Normal

Terminal ileum:

Normal

POST-DIAGNOSTIC

Normal Colonoscopy

PROCEDURE

4523 Colonoscopy

COMPLICATION : None Complication

ESTIMATED BLOOD LOSS : N/A

BLOOD TRANSFUSION : N/A

PLAN : N/A



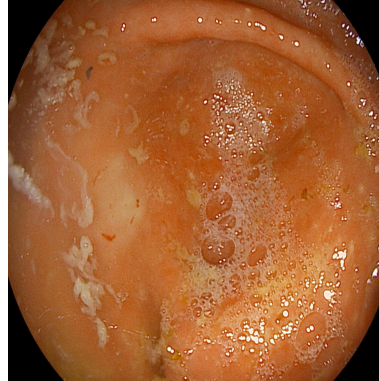

[1]Cecum



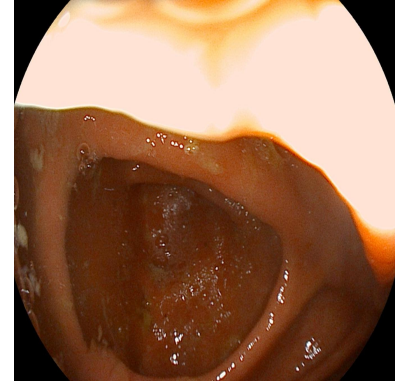

[2]Ascending Colon



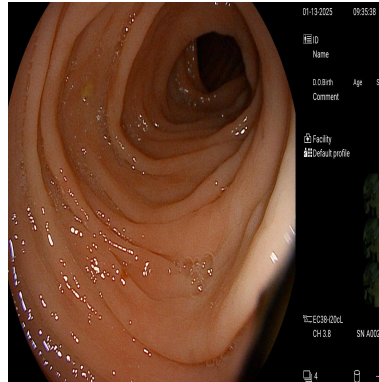

[3]Transverse Colon



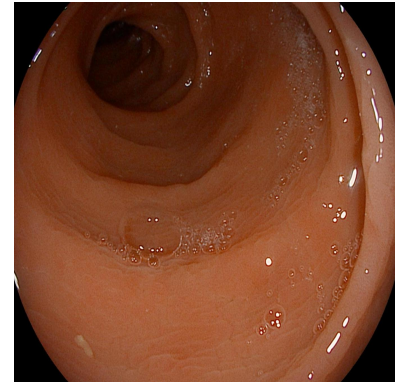

[4]Descending Colon



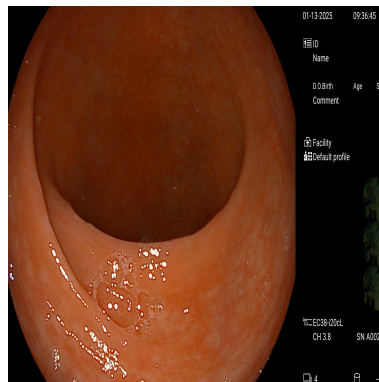

[5]Rectum



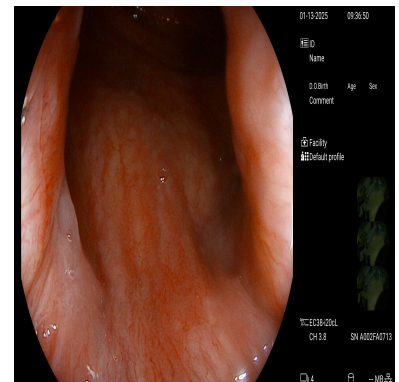

[6]Anal canal

Signature _____ นพ.กัญจน์ พลายชุม

Reported by EndoINDEX