



Image not found or type unknown

HN : 00096555

Name : พ.ต.ท.จำเนียร จันทร์คำ

Gender : ชาย

Age : 66 ปี

Operation Date : 13-01-2568 (08:17:30)

โครงการคัดกรองมะเร็งลำไส้ (Colonoscopy Screening)  
Screening Report (Colonoscopy)

ENDOSCOPIST

อ.สามารถ ภูวไพริศิตา

ASSISTANTS

N/A

ATTENDENT

PATIENT IN: 08:17:30

OPERATION TIME : 08:17:30 - 08:18:58 ( 1 Minutes )

WITHDRAWAL TIME :

INSERTION TIME :

PLACE : Station01

ENDOSCOPE USED : medica SN 00000 [medica]

BRIEF HISTORY :

INDICATION : CRC screening

Fit Positive

ANESTHESIA : IV sedation

MEDICATION : N/A

BOWEL PREPARATION : None

TECHNIQUE : None

FINDINGS:

|                      |        |
|----------------------|--------|
| Anal canal:          | Normal |
| Rectum:              | Normal |
| Sigmoid Colon:       | Normal |
| Descending Colon:    | Normal |
| Splenic flexure:     | Normal |
| Transverse Colon:    | Normal |
| Hepatic flexure:     | Normal |
| Ascending Colon:     | Normal |
| Appendiceal Orifice: | Normal |
| Cecum:               | Normal |
| Terminal ileum:      | N/A    |

POST-DIAGNOSTIC

Normal Colonoscopy

PROCEDURE

4523 Colonoscopy

COMPLICATION : None Complication

ESTIMATED BLOOD LOSS : N/A

BLOOD TRANSFUSION : N/A

PLAN : N/A



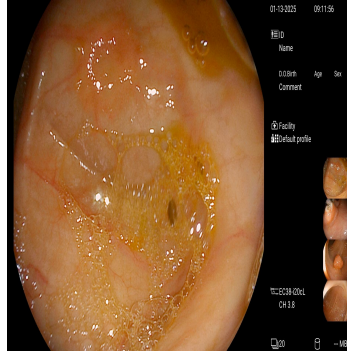

[1]



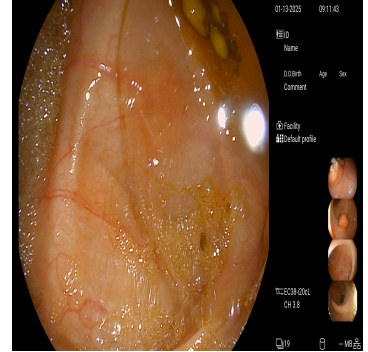

[2]

Signature \_\_\_\_\_ อ.สามารถ ภูวไพริศิตา

Reported by EndoCAPTURE